

11.3 Structures of the Skin

Hair follicle

Dermis

Sweat gland

Sebaceous gland

Subcutaneous tissue

Epidermis

1.
2.
3.
4.
5.
6.



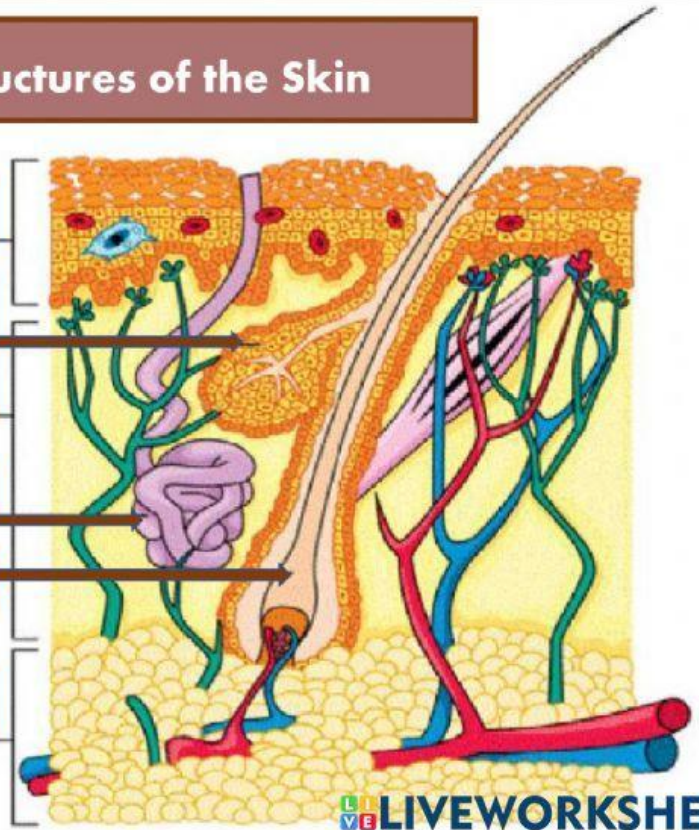

LIVEWORKSHEETS