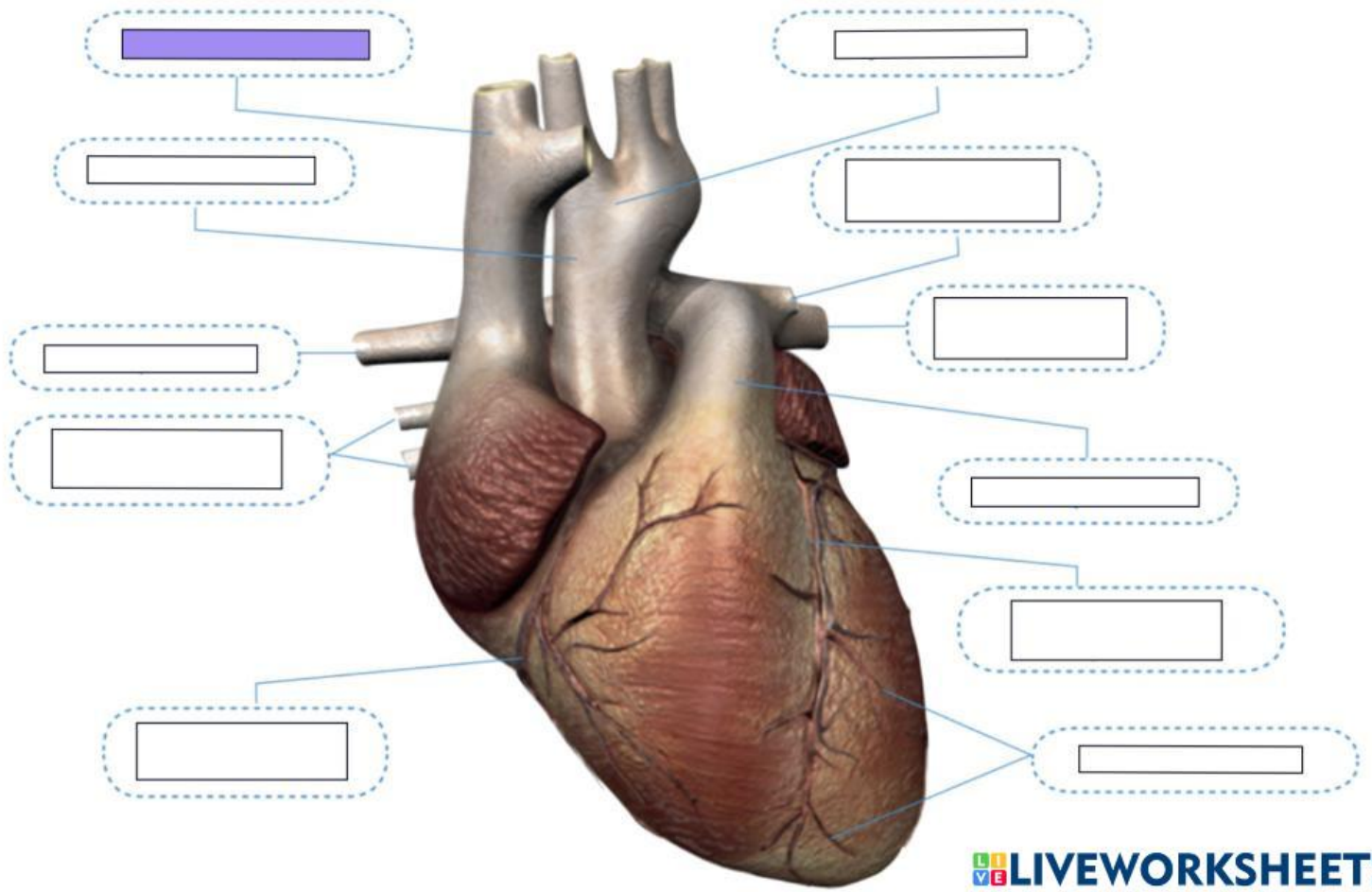
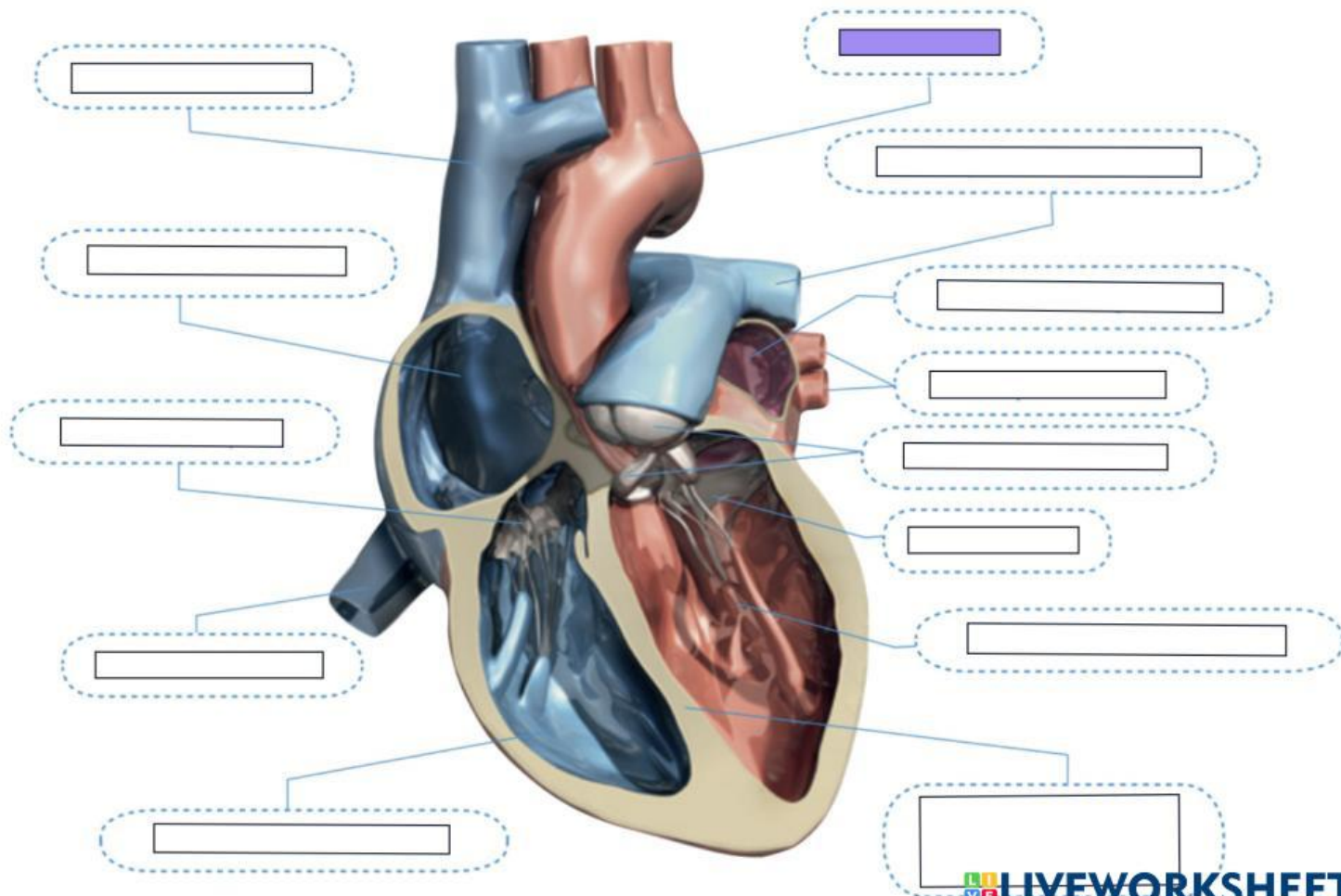
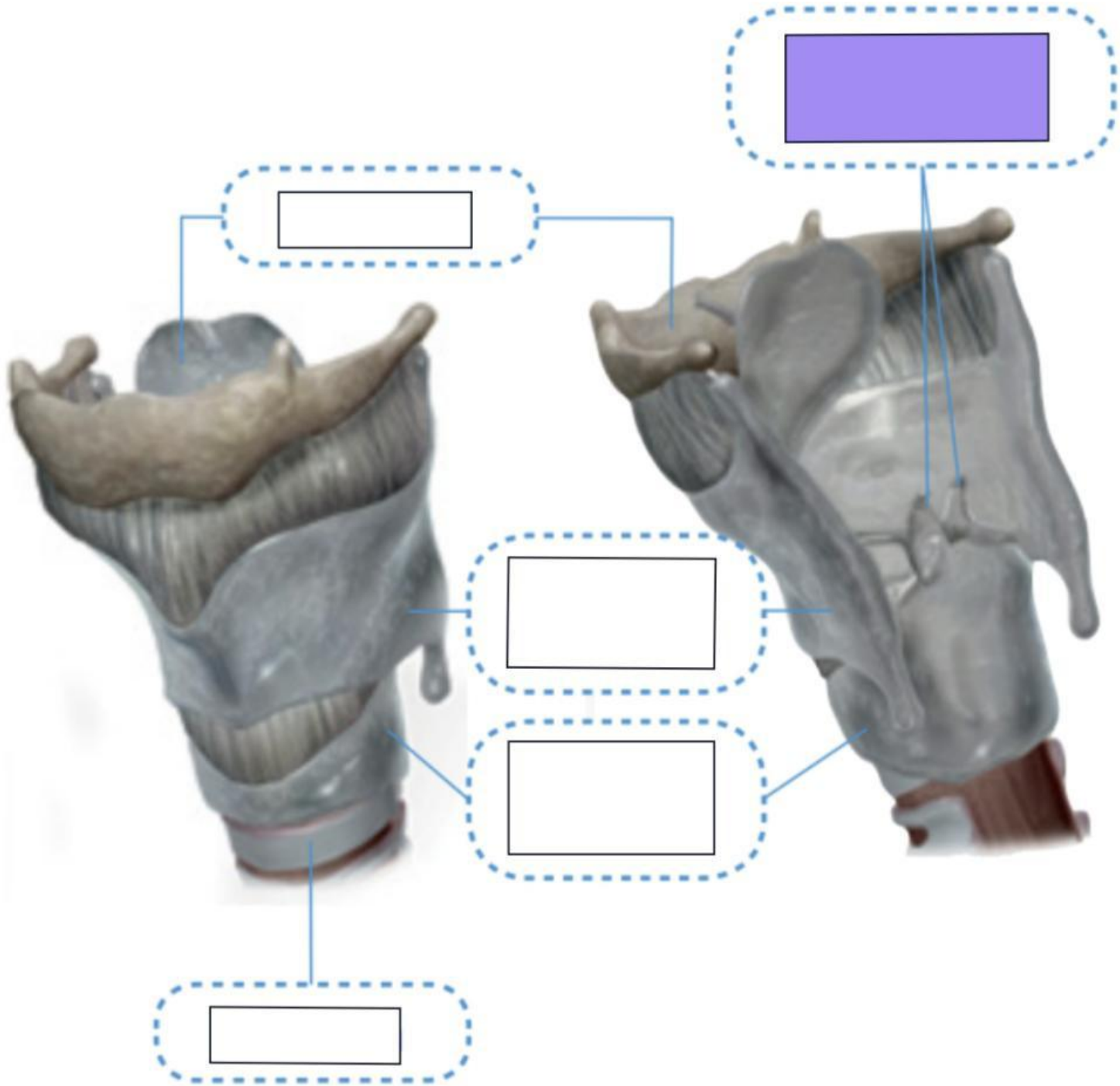
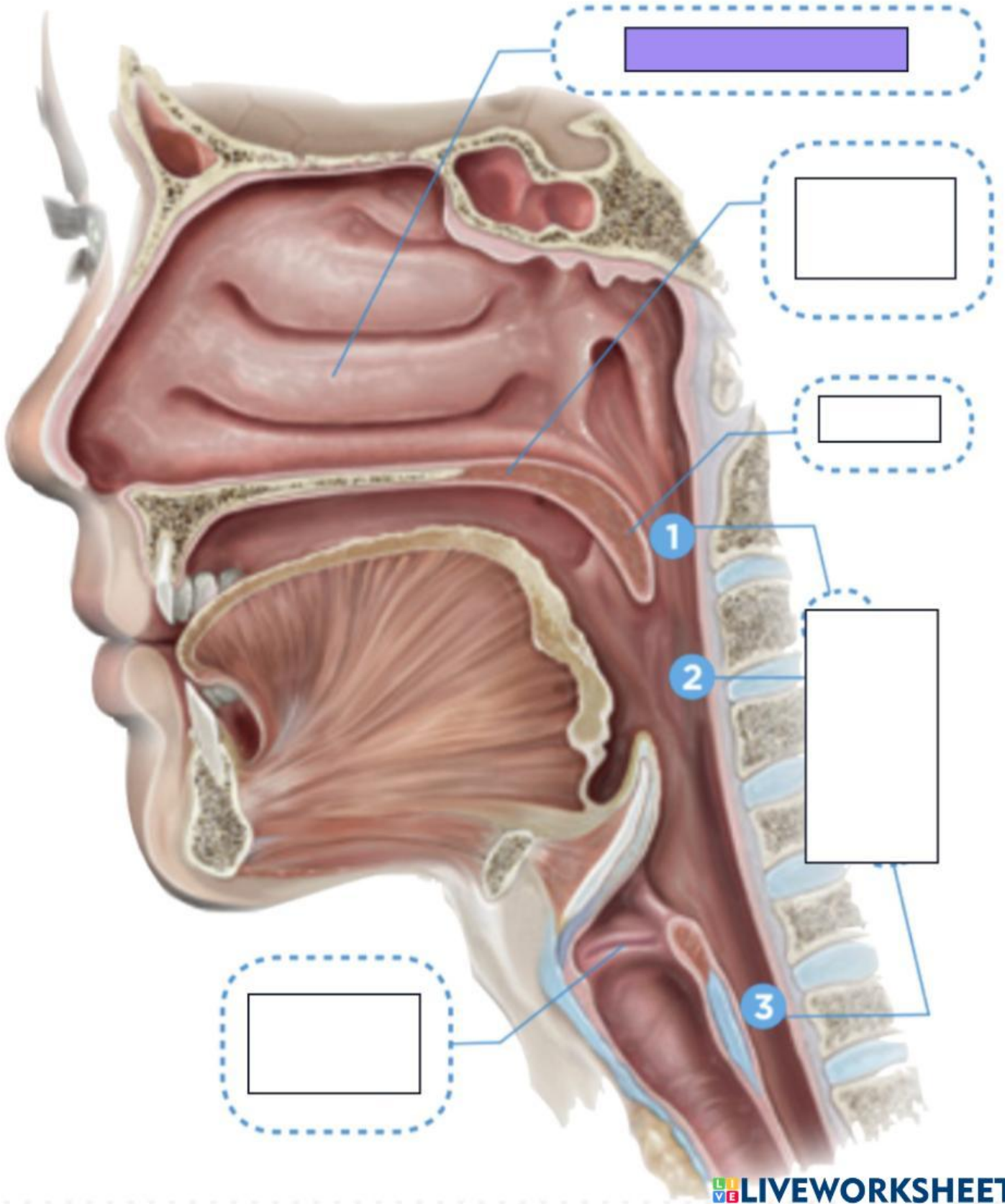
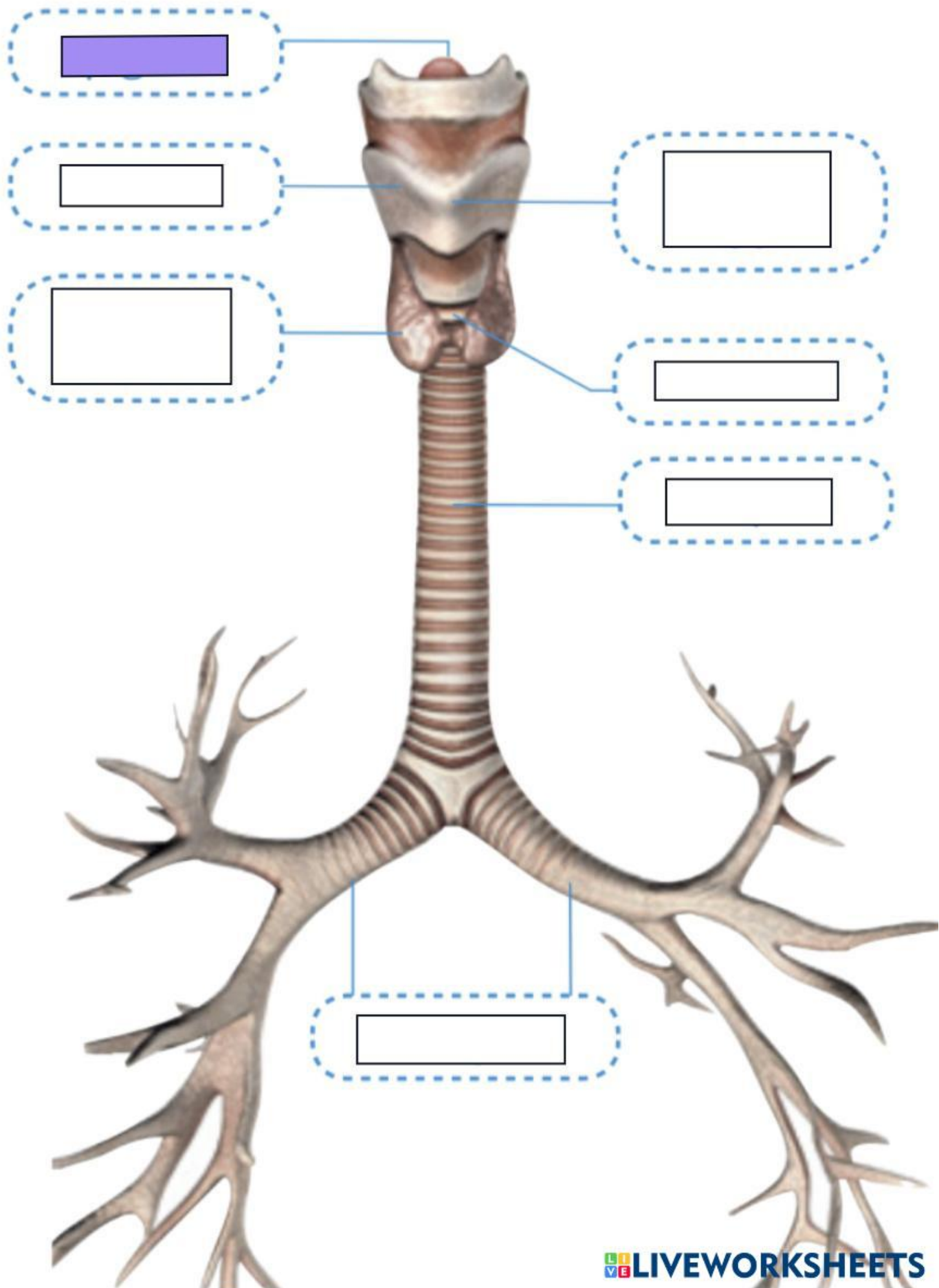












¡IMPORTANTE!

Nudo
↳ rudo

venas
cava
superior

entre
aurícula
y ventrículo.

AD

AI

VD

VI

Inervación:

Los pulmones
no músculo

