DETALLS ANATÒMICS DEL CRANI · PRÀCTICA

Vista lateral



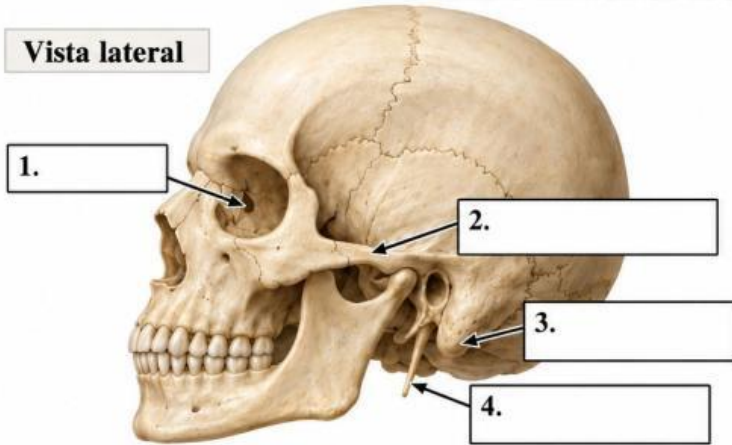

Vista posterior



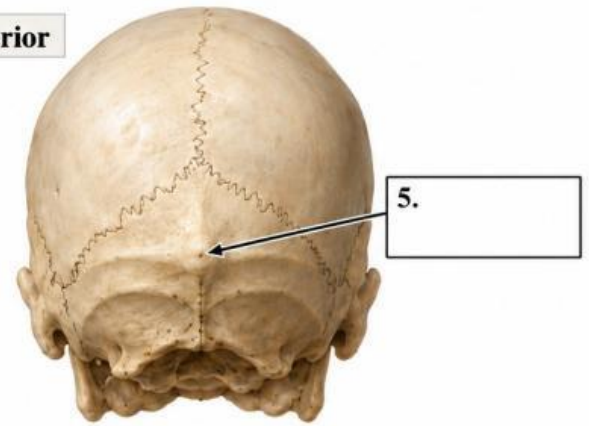

Base externa



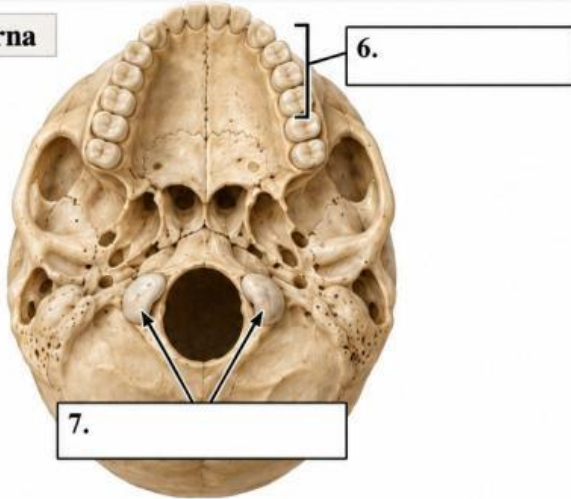

Base interna i tall sagital

