Bones of the Pelvis



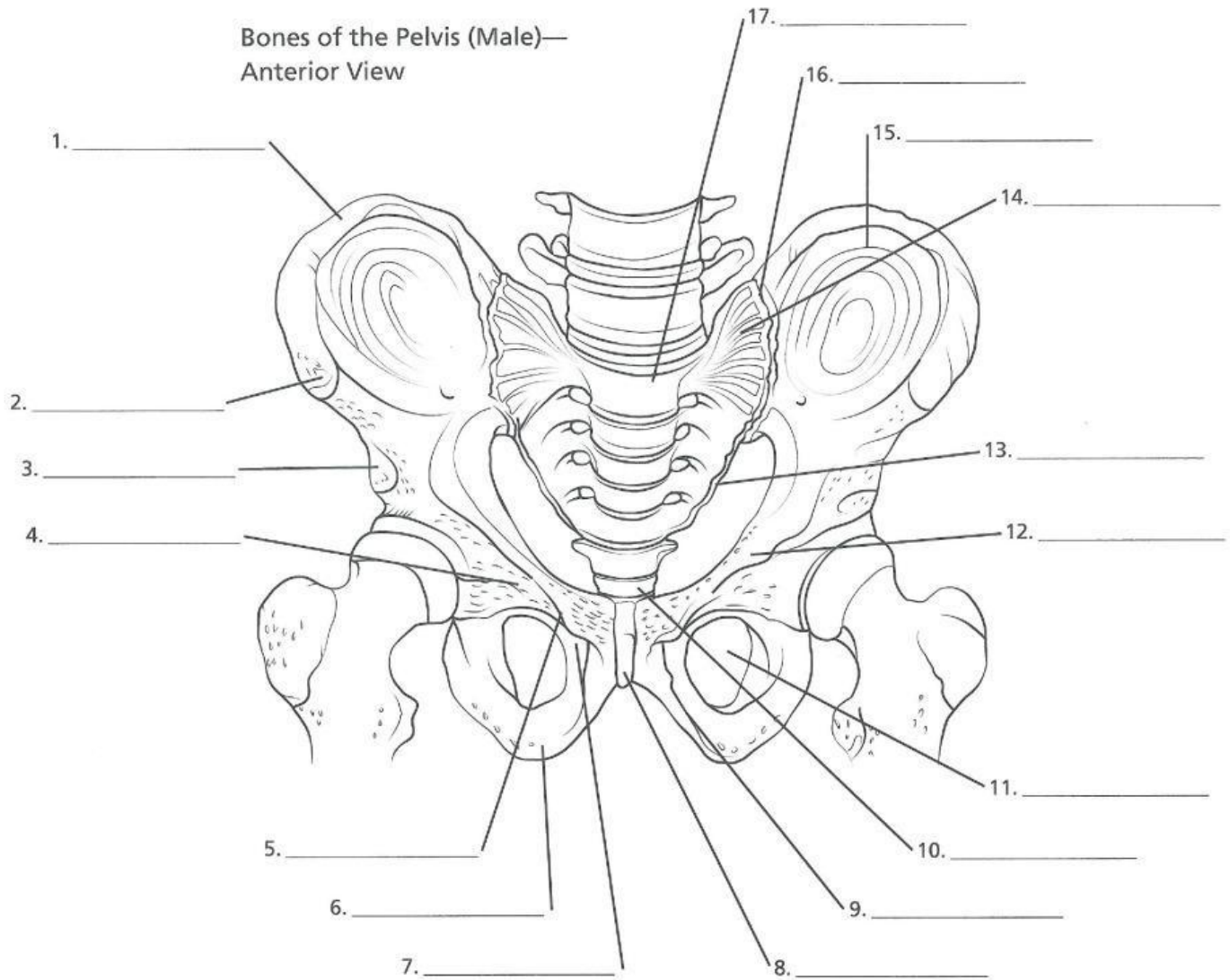

Answers

1. Iliac crest, 2. Anterior superior iliac spine, 3. Anterior inferior iliac spine, 4. Superior pubic ramus, 5. Pectineal line, 6. Pubic tubercle, 7. Pubic symphysis, 8. Inferior pubic ramus, 9. Obturator foramen, 10. Coccyx, 11. Sacral promontory, 12. Iliopectineal eminence, 13. Sacrum, 14. Alar part of sacrum, 15. Ilium, 16. Sacroiliac joint, 17. Sacral promontory