Radius and Ulna—
Posterior View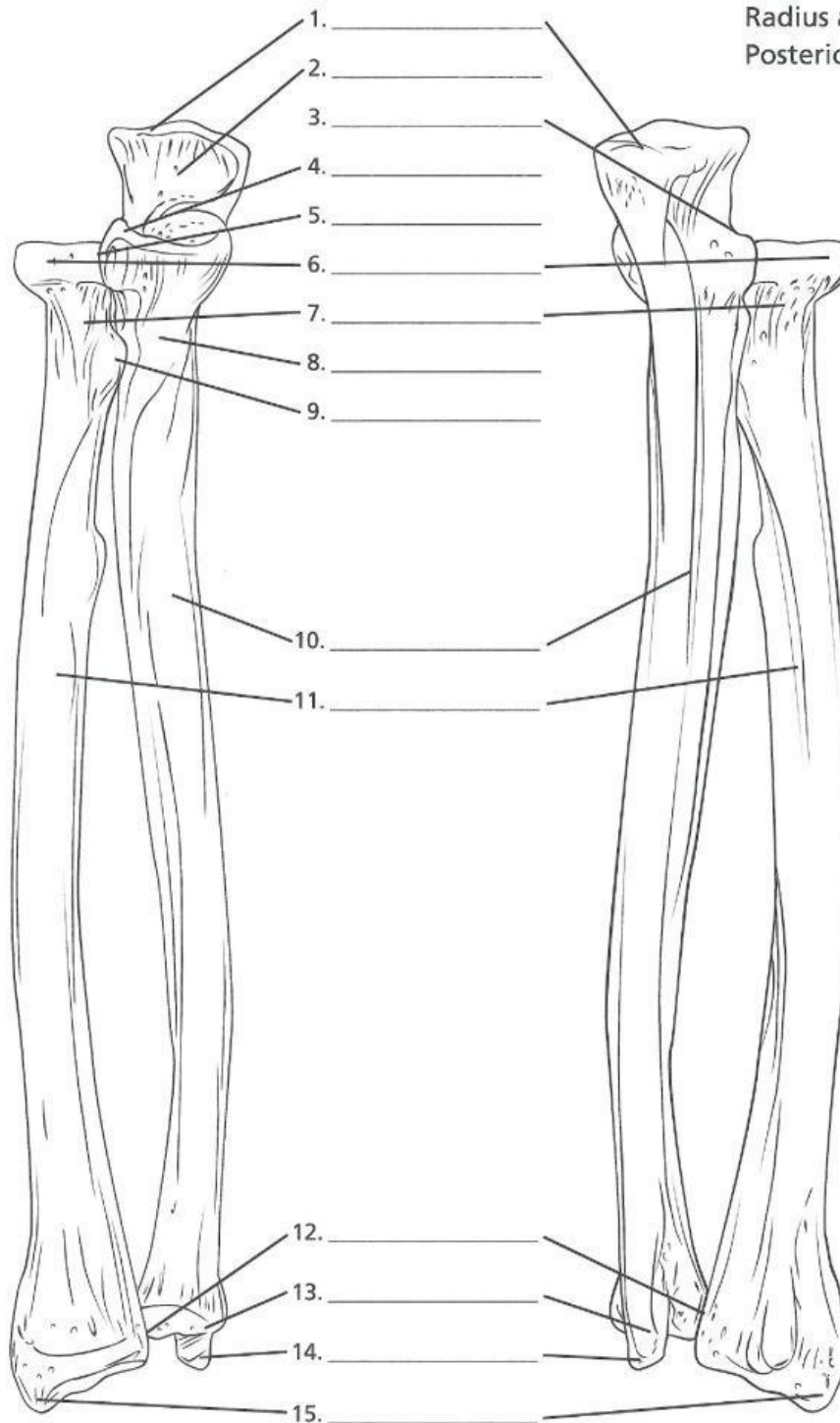 Radius and Ulna—
Anterior View

Answers

1. Olecranon, 2. Trochlear notch, 3. Proximal radioulnar joint, 4. Coronoid process, 5. Radial notch of ulna, 6. Head of radius, 7. Neck of radius, 8. Styloid process of radius, 9. Radial tuberosity, 10. Shaft of radius, 11. Distal radioulnar joint, 12. Head of ulna, 13. Styloid process of ulna, 14. Shaft of ulna, 15. Olecranon.