Bones of the Upper Limb

Shoulder Joint—Superior View



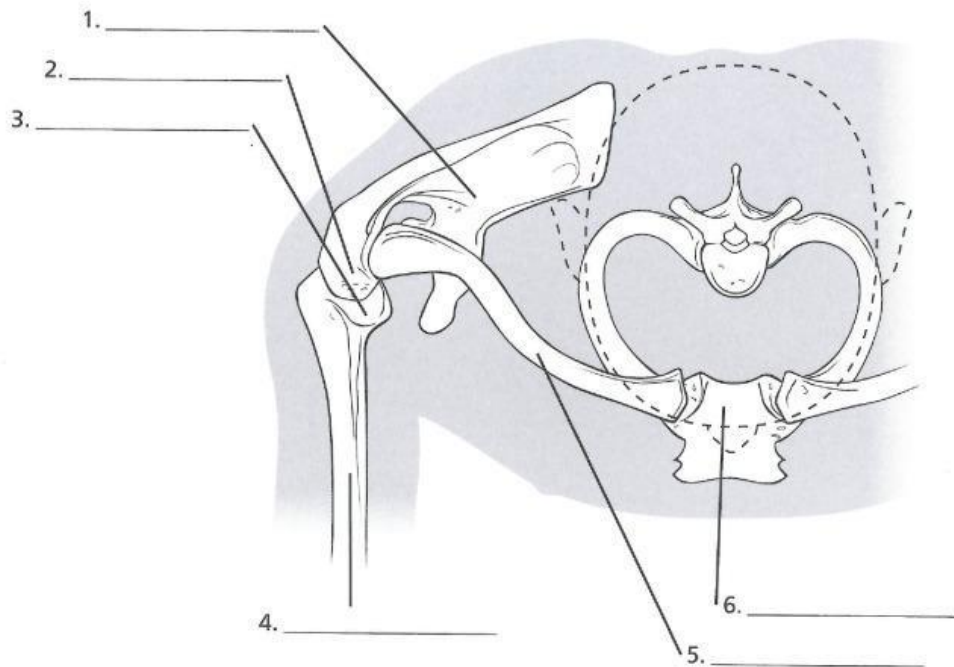

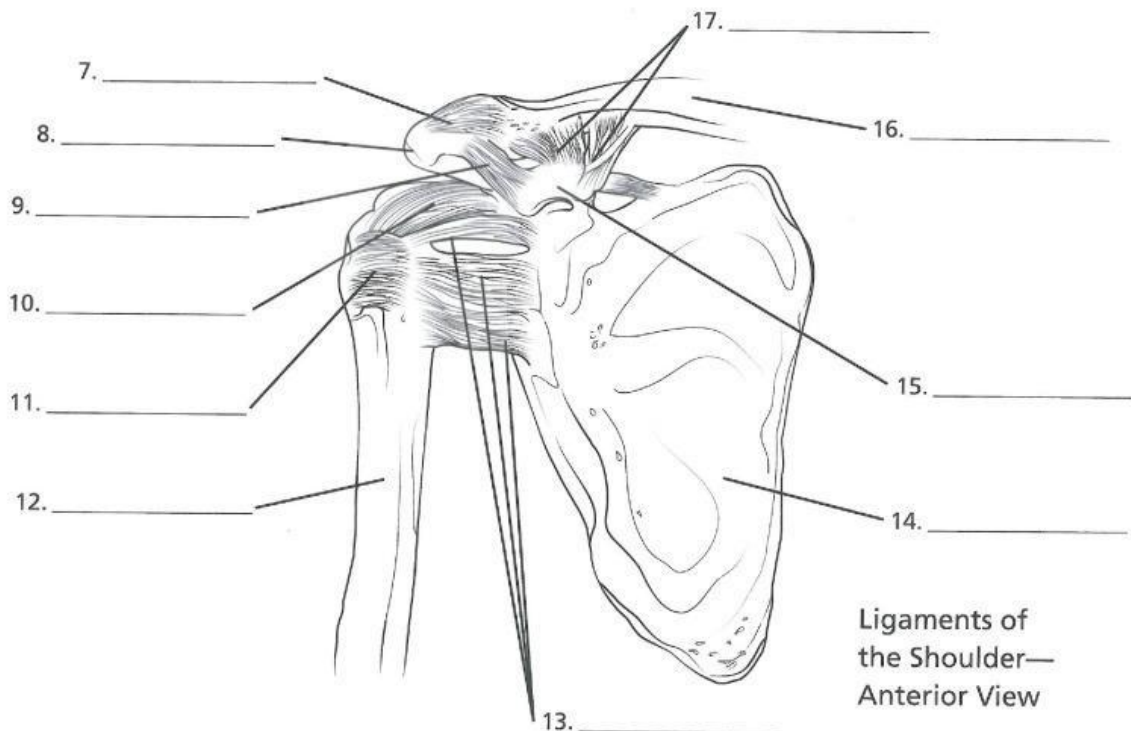

Ligaments of
the Shoulder—
Anterior View

Answers

1. Scapula, 2. Acromion, 3. Coracoclavicular ligament, 4. Head of humerus, 5. Shaft of humerus, 6. Coracoid process, 7. Acromioclavicular ligament, 8. Coracoclavicular ligament, 9. Coracohumeral ligament, 10. Transverse humeral ligament, 11. Coracohumeral ligament, 12. Shaft of humerus, 13. Glenohumeral ligaments, 14. Scapula, 15. Coracoid process, 16. Clavicle, 17. Acromion.