Clavicles—Anterior View



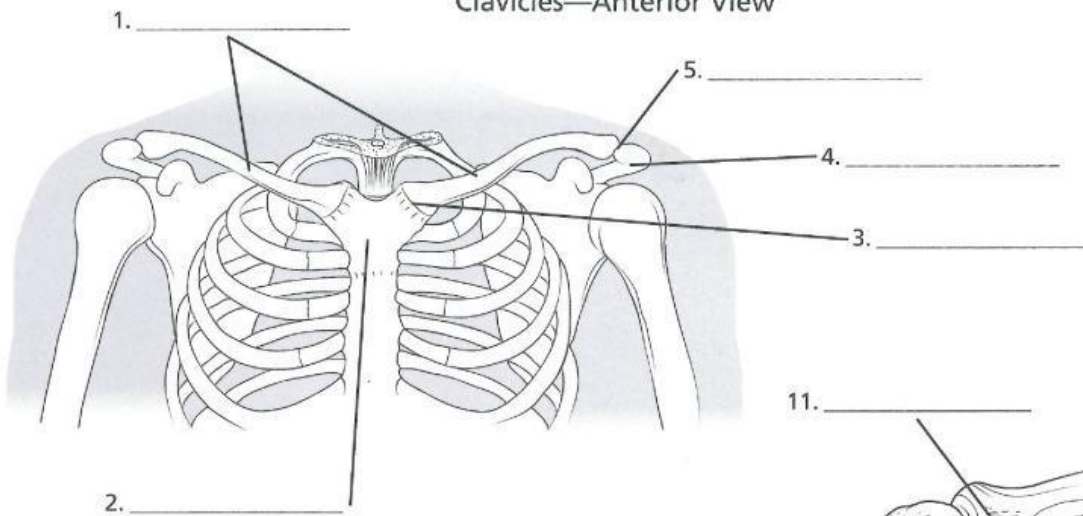

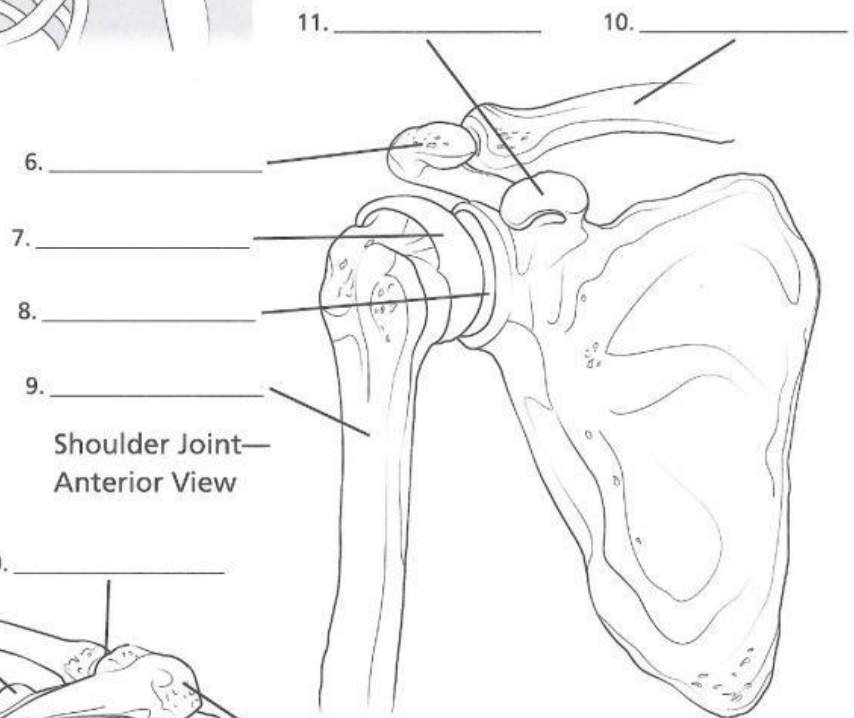

Shoulder Joint—Anterior View



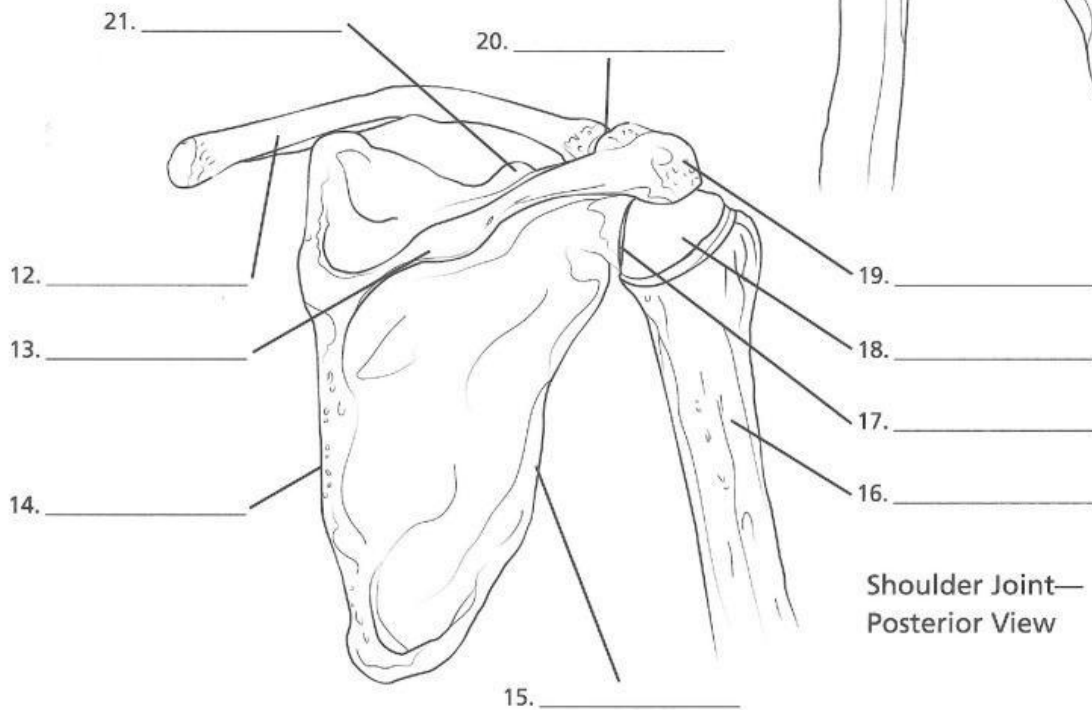

Shoulder Joint—Posterior View

Answers

1. Clavicles, 2. Manubrium of sternum, 3. Sternum, 4. Sternoclavicular joint, 5. Acromion of scapula, 6. Humerus, 7. Head of humerus, 8. Glenoid cavity, 9. Humerus, 10. Clavicle, 11. Coracoid process, 12. Clavicle, 13. Spine of scapula, 14. Medial border of scapula, 15. Lateral border of scapula, 16. Humerus, 17. Glenoid fossa, 18. Head of humerus, 19. Acromion, 20. Acromioclavicular joint, 21. Coracoid process