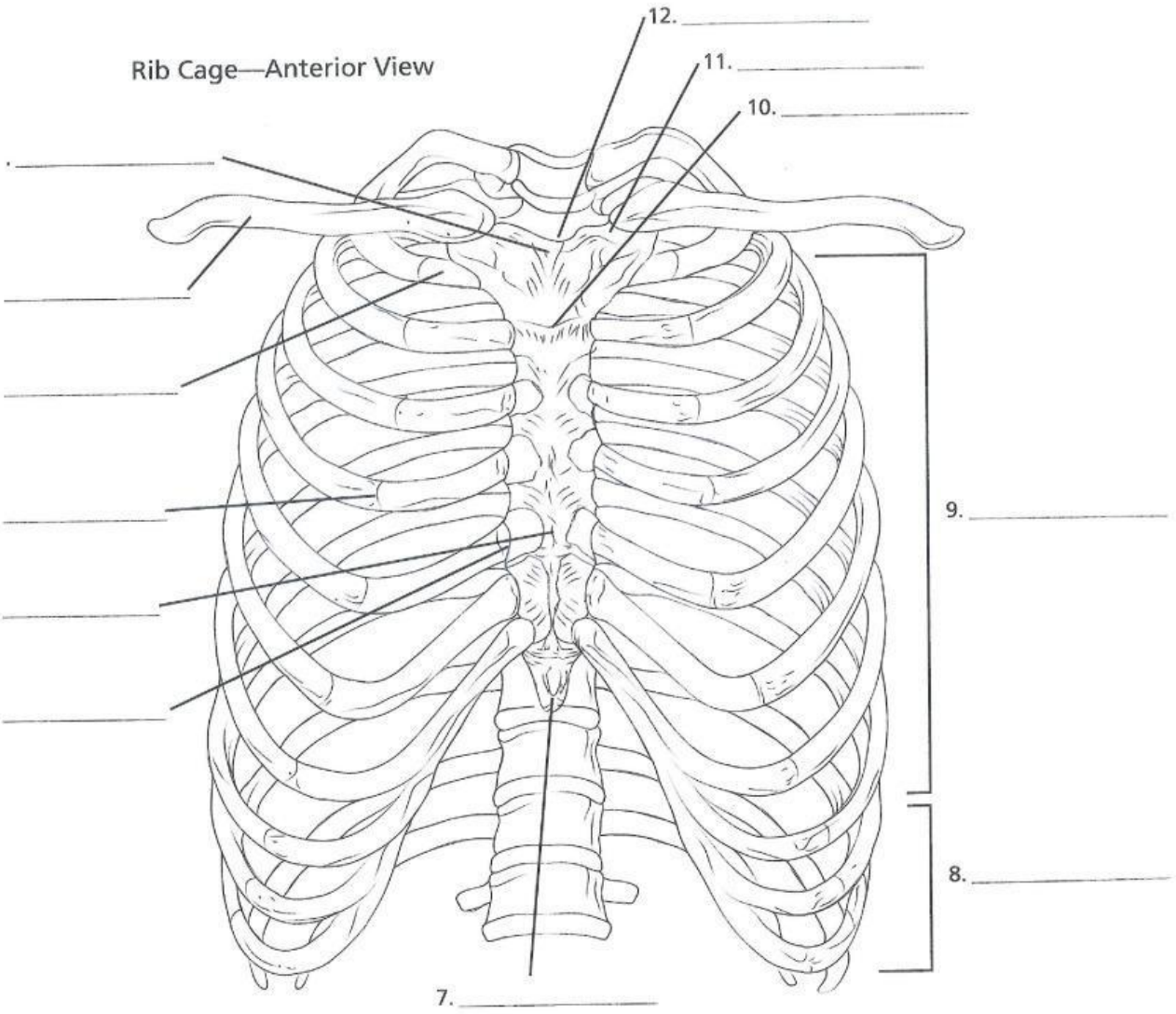
Cage

Rib Cage—Anterior View



ers

1. Manubrium of sternum, 2. Clavicle, 3. Costal cartilage, 4. Costochondral joint, 5. Body of sternum, 6. Sternocost
7. Xiphoid process of sternum, 8. False ribs (pairs 8–10), 9. True ribs (pairs 1–7), 10. Sternal angle, 11. Sternoclavicul
12. Suprasternal (jugula

LIVEWORKSHEETS