Drag and Drop Identifikasi struktur Nefron Ginjal



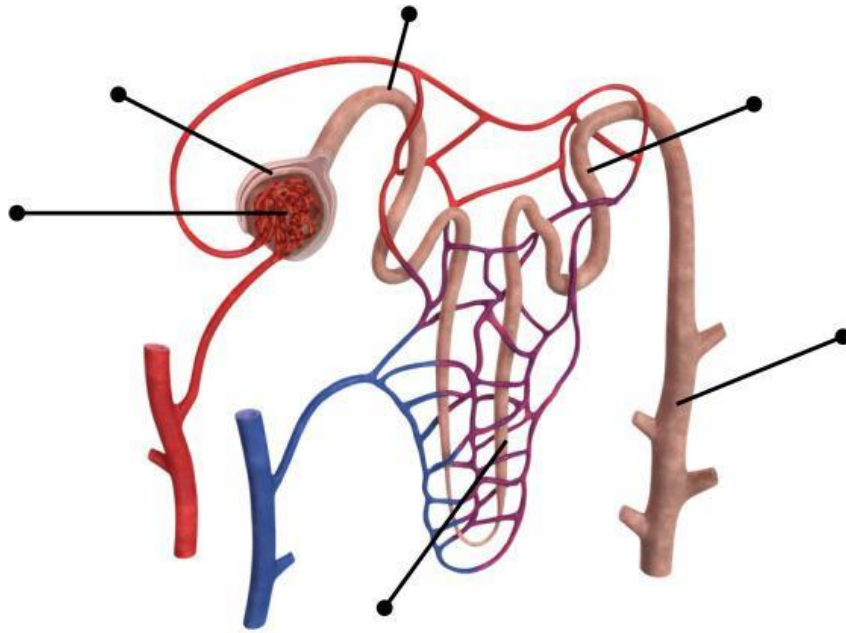

Kapsul Bowman

Tubulus Proksimal

Glomerulus

Tubulus Kolektifus

Lengkung Henle

Tubulus Distal