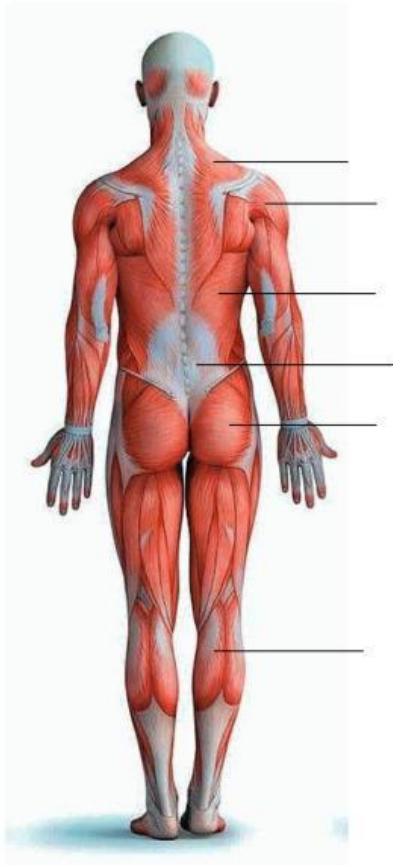
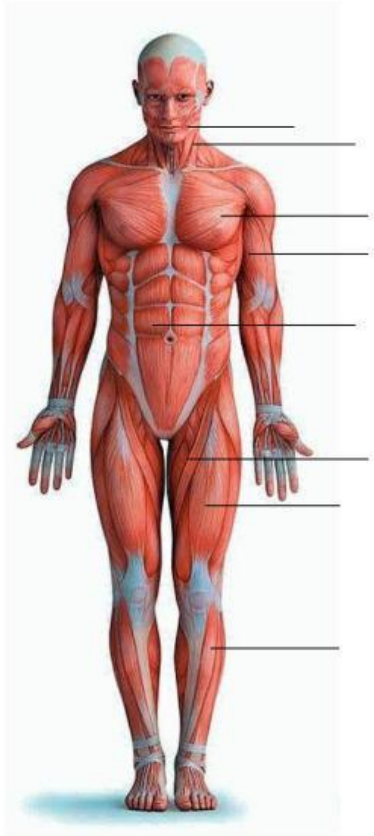




TRAPECIO

TIBIAL ANTERIOR

DELTOIDE

CUÁDRICEPS

MASETERO

ABDOMINALES

BICEPS

GEMELO

DORSALES

ADUCTORES

PECTORAL

ESTERNOCLEIDOMASTOIDEO

GLÚTEOS

LUMBAR