FEMALE REPRODUCTIVE SYSTEM



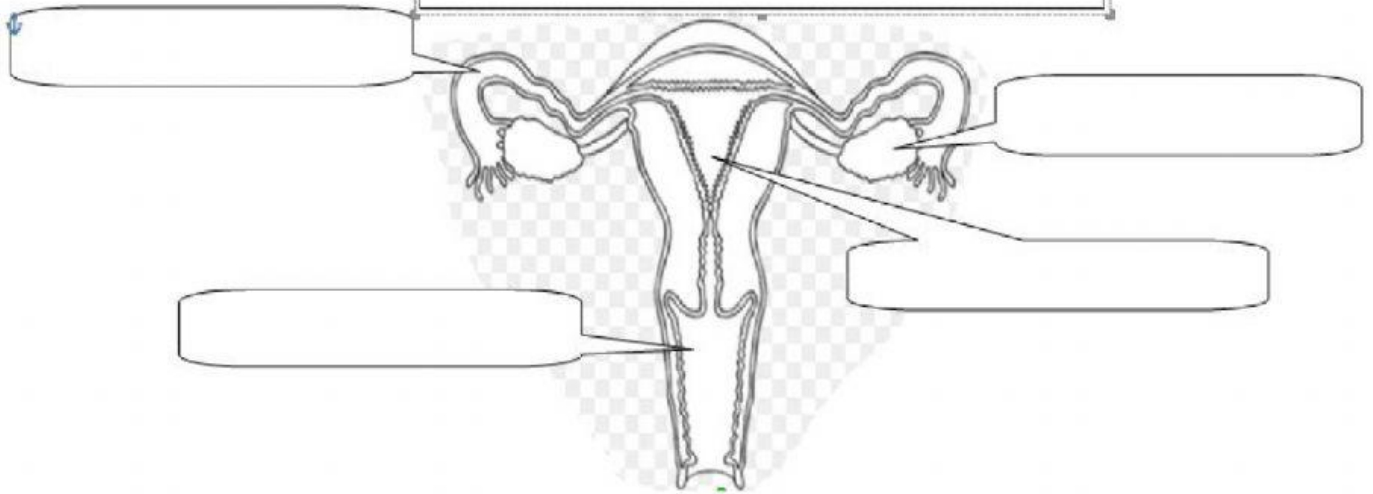

VAGINA	UTERUS
FALLOPIAN TUBES	OVARIES

MALE REPRODUCTIVE SYSTEM



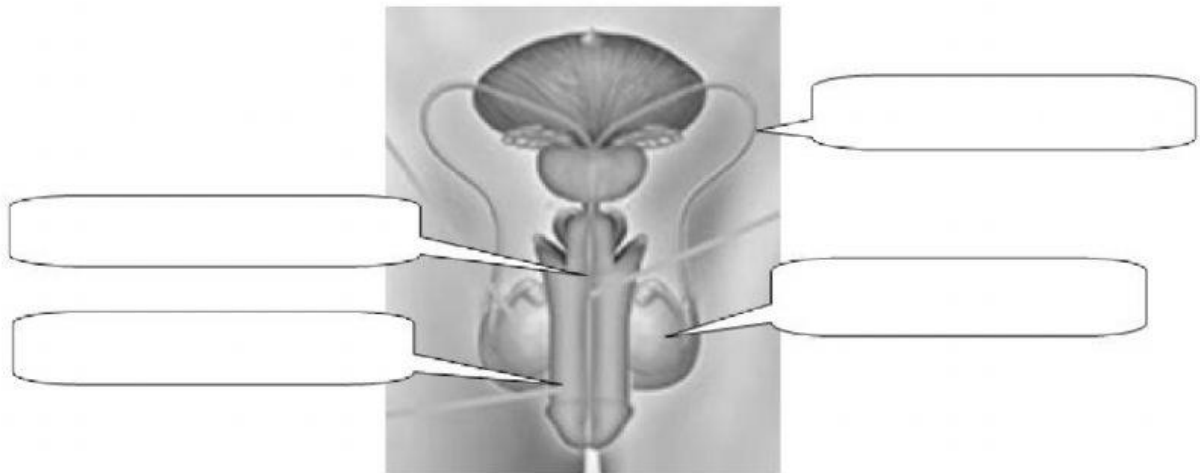

TESTICLES

VAS DEFERENS

URETHRA

PENIS

NERVOUS SYSTEM



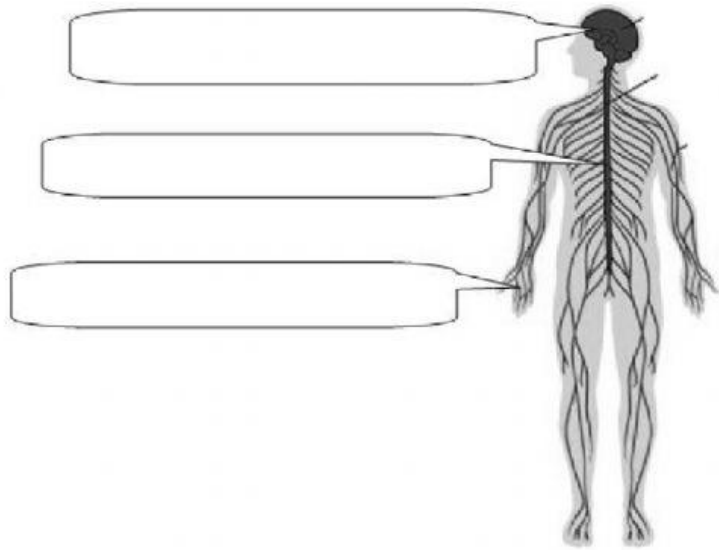

BRAIN

NERVES

SPINAL CORD