Schichten der Epidermis



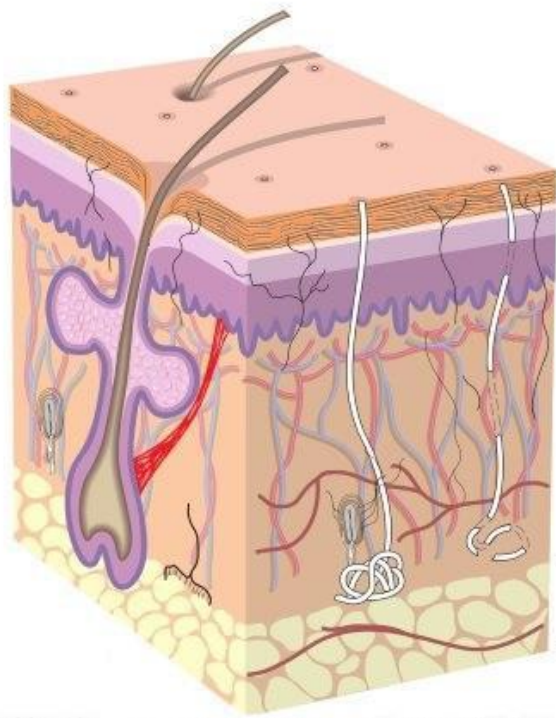

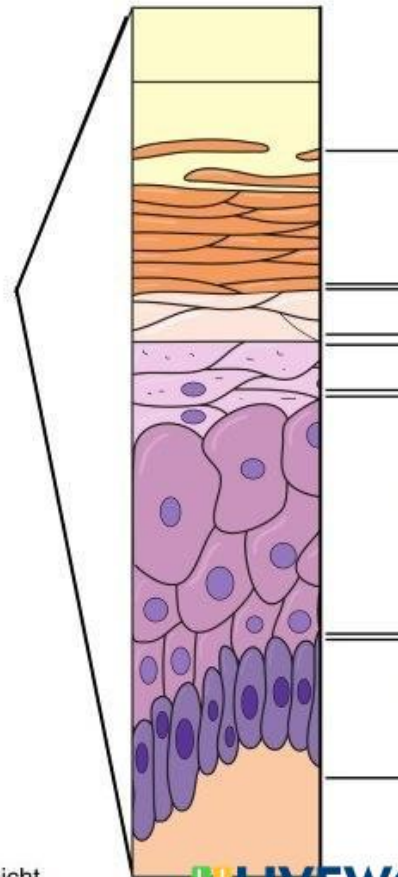

Epidermis (Oberhaut)	Basalzellschicht (Stratum basale)	Hornzellschicht (Stratum corneum)	Dermis (Lederhaut)
Subcutis (Unterhaut)	Stachelzellschicht (Stratum spinosum)	Körnerschicht (Stratum granulosum)	Glanzschicht (Stratum lucidum)