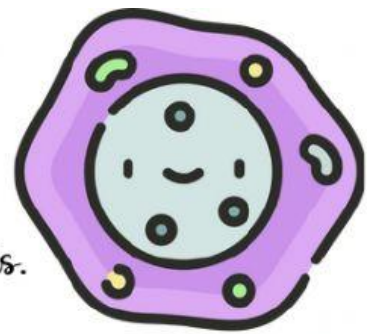
Reconoce los orgánulos celulares y coloca correctamente las etiquetas.



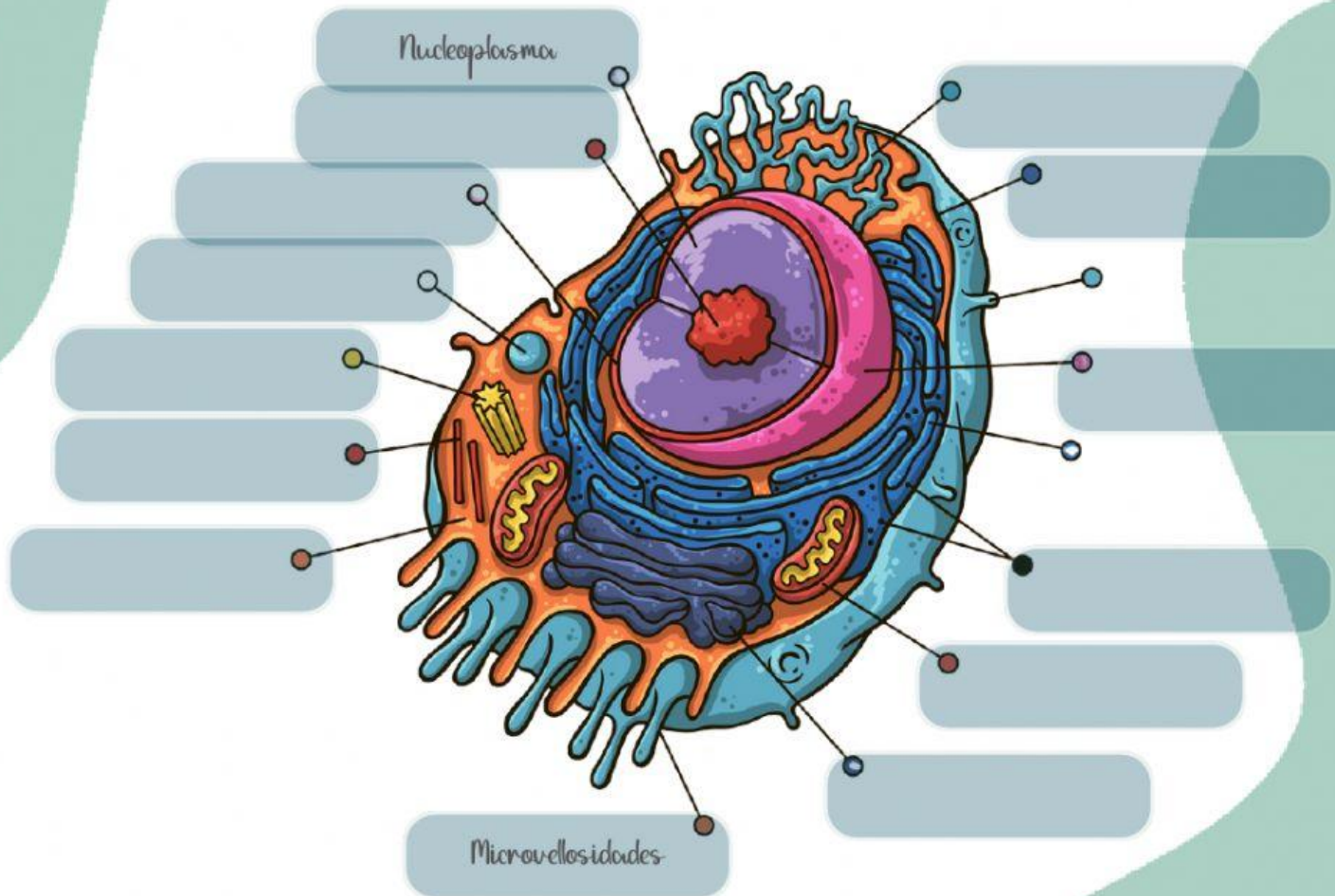

Núcleo	Aparato de Golgi	Citoplasma	Citosqueleto
Membrana nuclear	Retículo endoplasmático	Lisosoma	Mitocondria
Nucleolo	Centríolo	Nucleoplasma	Microvellosidades
Membrana celular	Ribosoma		



Reconoce los tejidos y coloca correctamente las etiquetas.



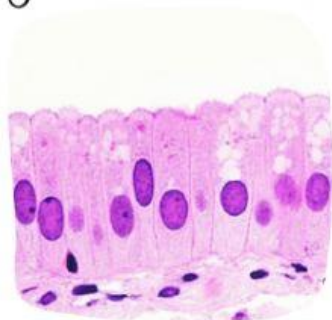

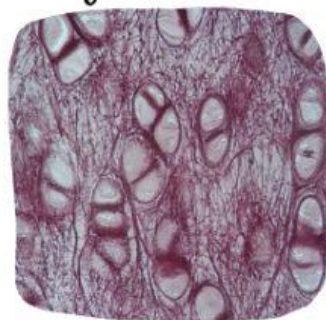

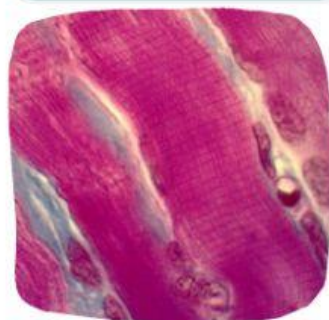

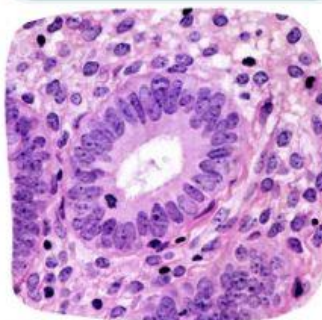

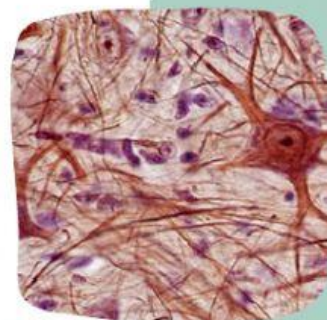

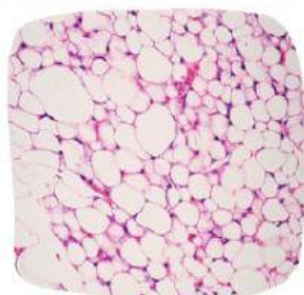

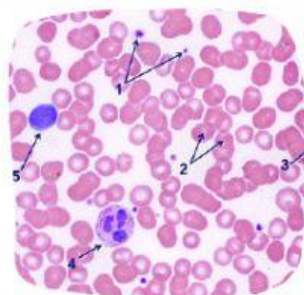

Tejido epitelial	Tejido conectivo	Tejido muscular	Tejido nervioso
De revestimiento	Conjuntivo	Liso	Nervioso
Glandular	Adiposo	Estriado	
	Cartilaginoso		
	Oseo		
	Sanguíneo		

