O APARATO LOCOMOTOR



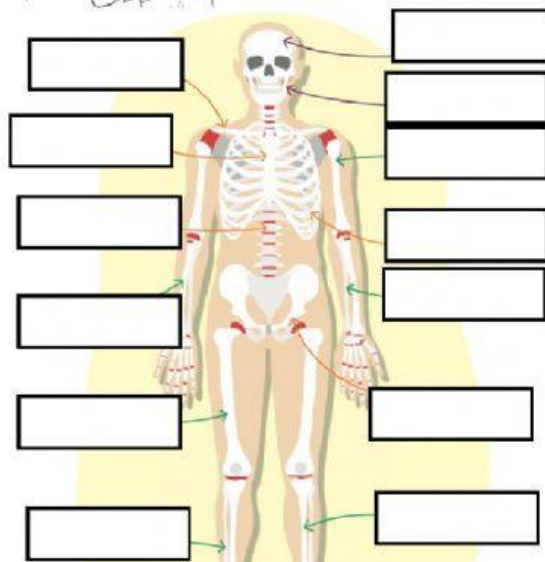

O ESQUELETO

pelve	crânio	coluna vertebral	
costelas	peroné	esterno	
úmero	fêmur	clavícula	tíbia
mandíbula	radio	cúbito	



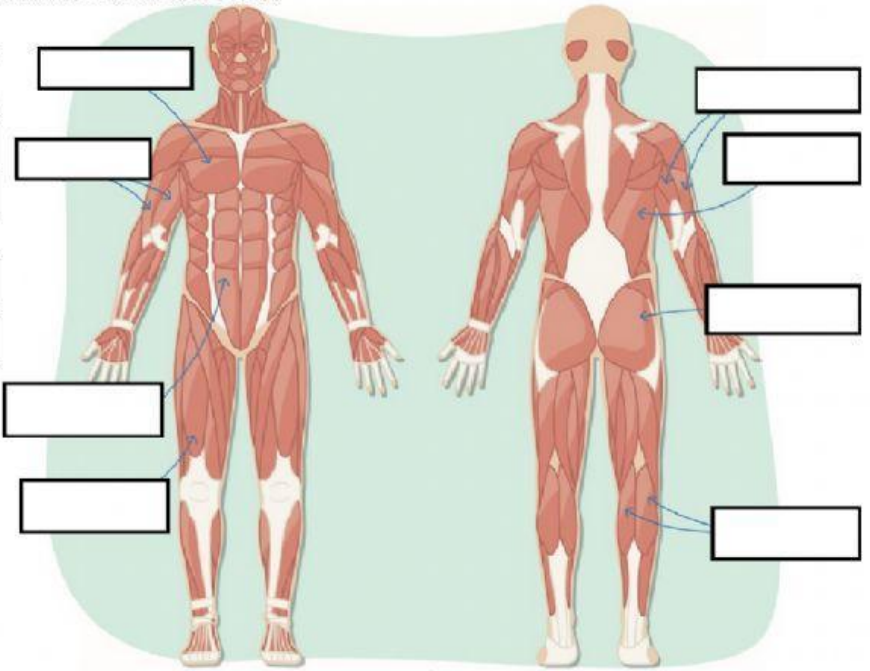

OS MÚSCULOS

pectoral	tríceps	glúteo
bíceps	dorsal	abdominais
cuadriceps	xemelgos	

