## Vista Superior



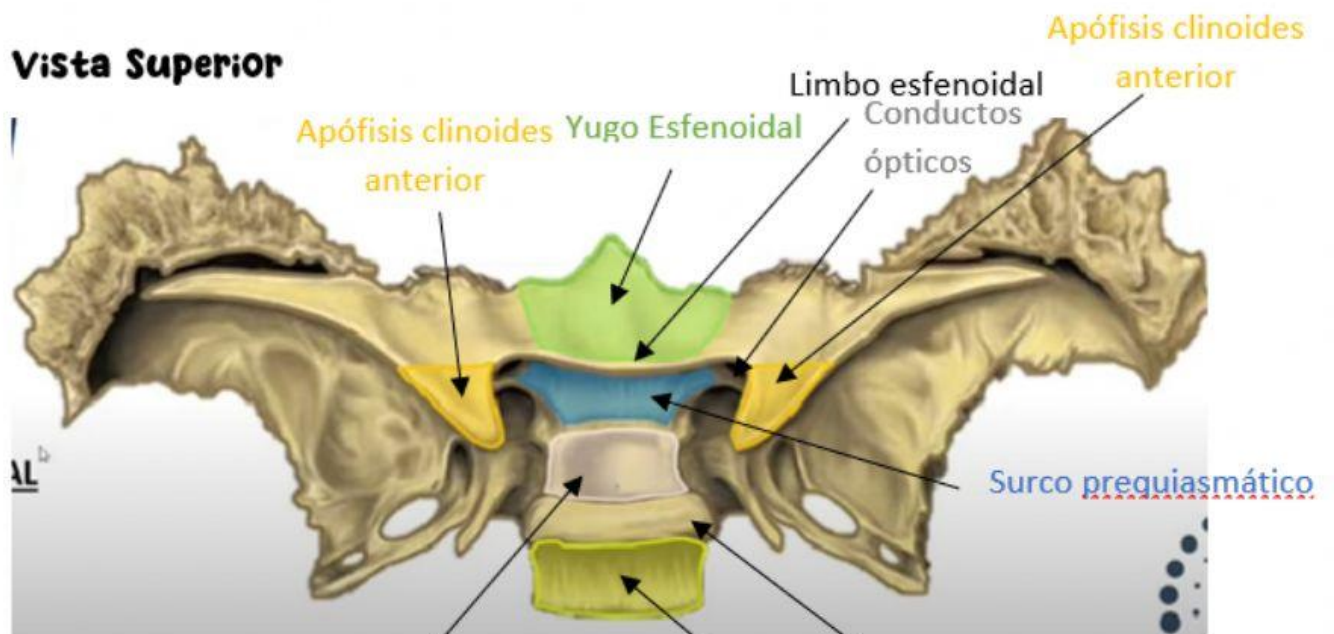

Tubérculo de la silla  
Fosa hipofisaria

Silla Turca

Dorso

Apófisis clinoides posteriores

**LIVEWORKSHEETS**