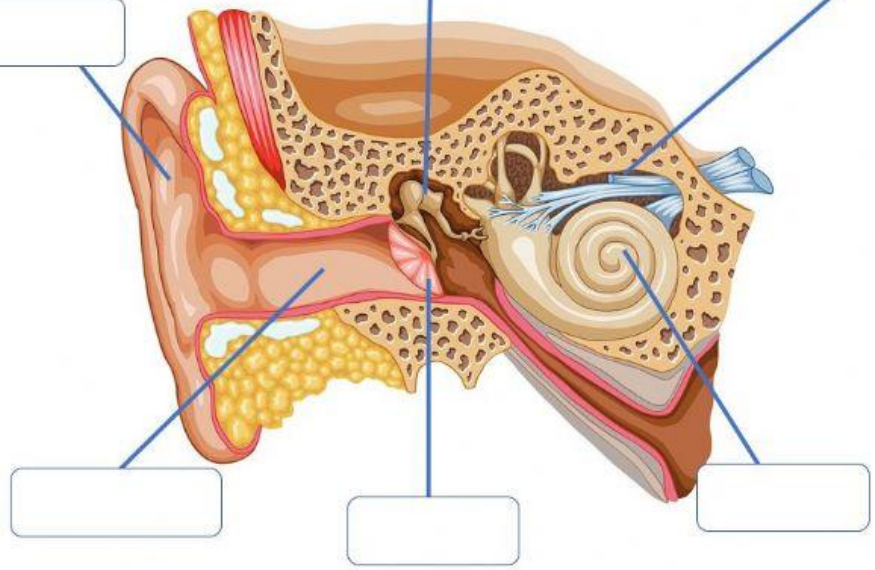
Parts of the Ear



pinna(outer ear)

ear canal

eardrum

auditory nerve

cochlea

ossicles

LIVEWORKSHEETS