THE MUSCULAR SYSTEM





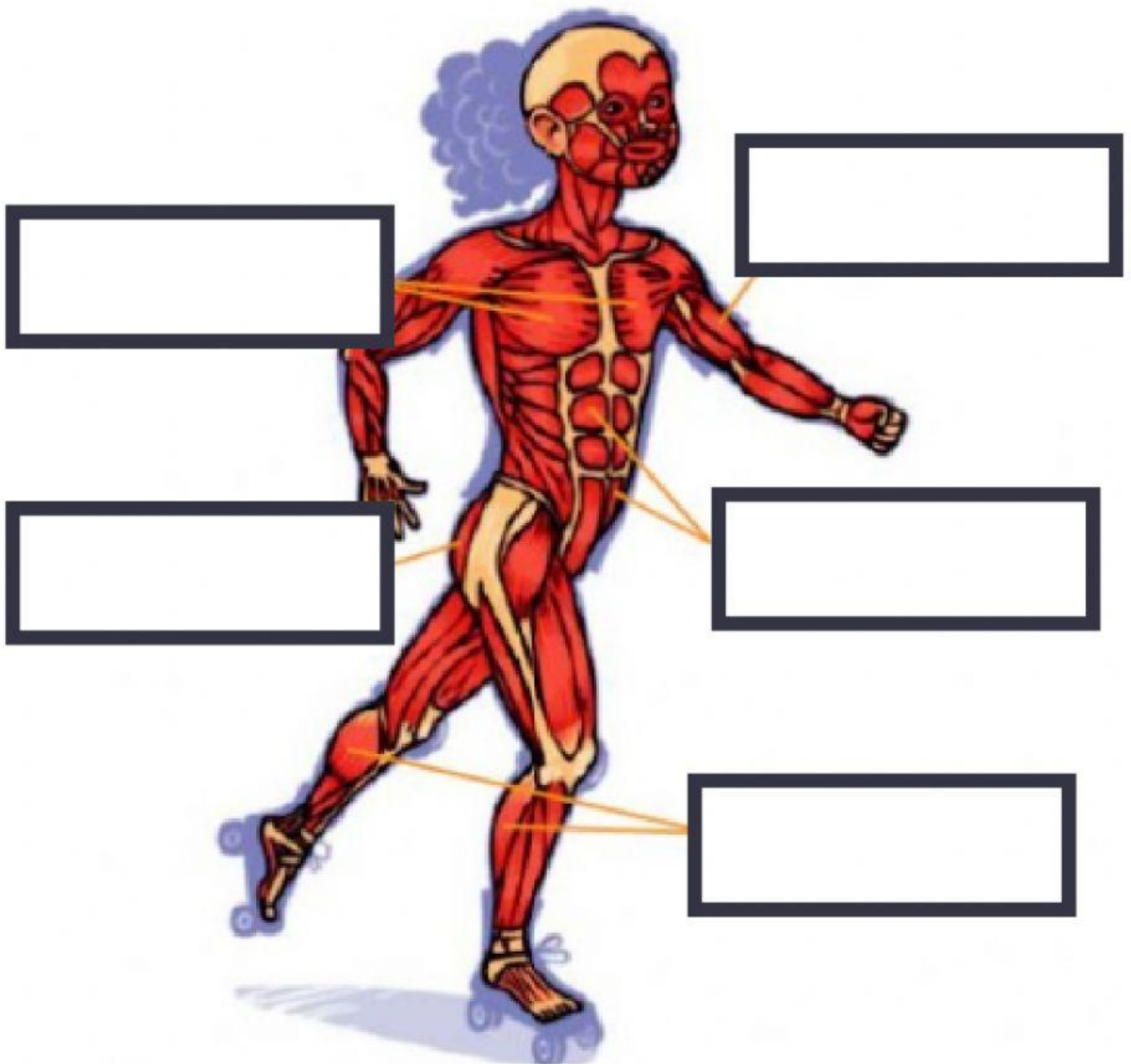

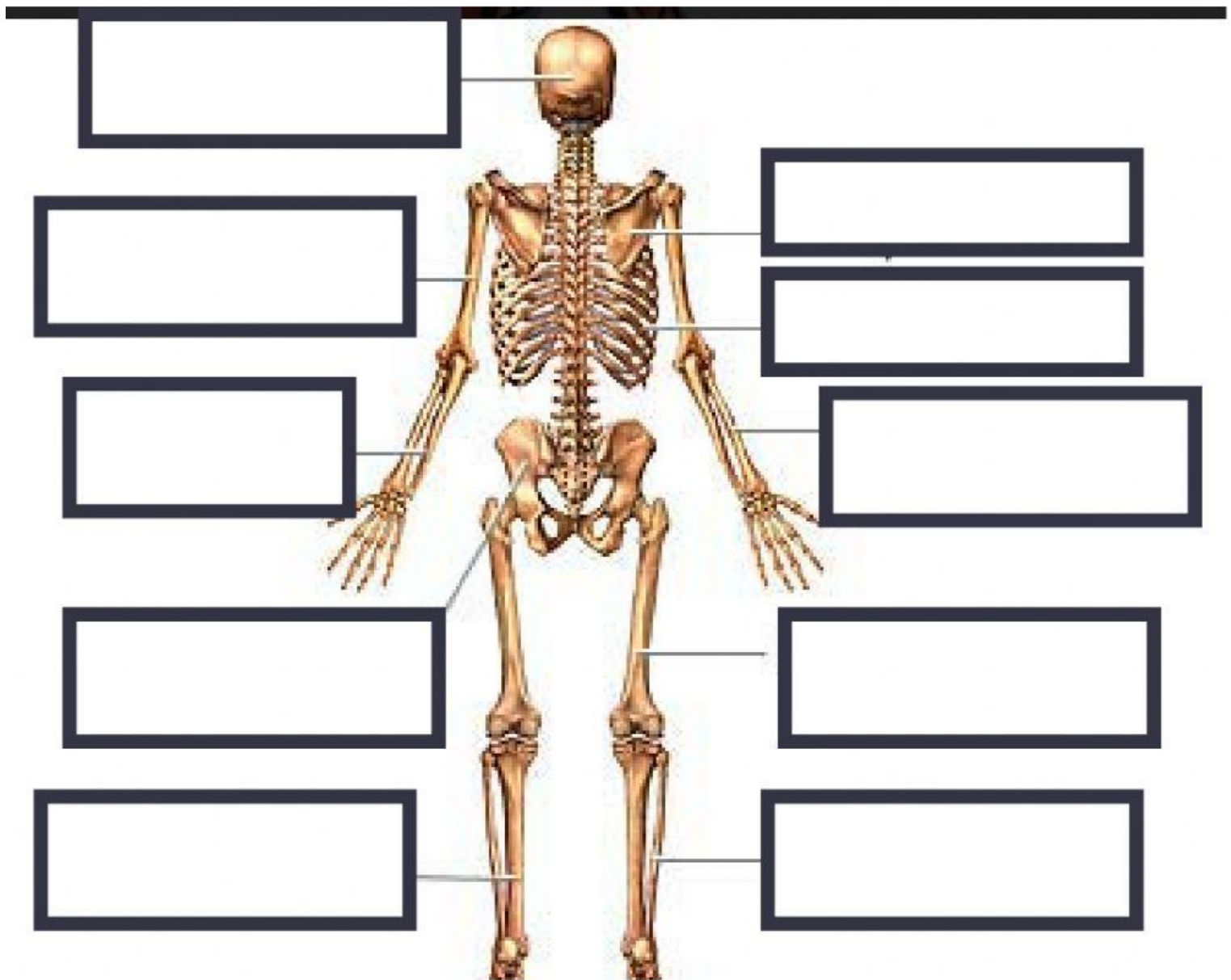

FIBULA

SKULL

SCAPULA

PELVIS

FEMUR

RIB

FIBULA

TIBIA

RADIUS

HUMERUS