DRAG THE CORRECT BONE



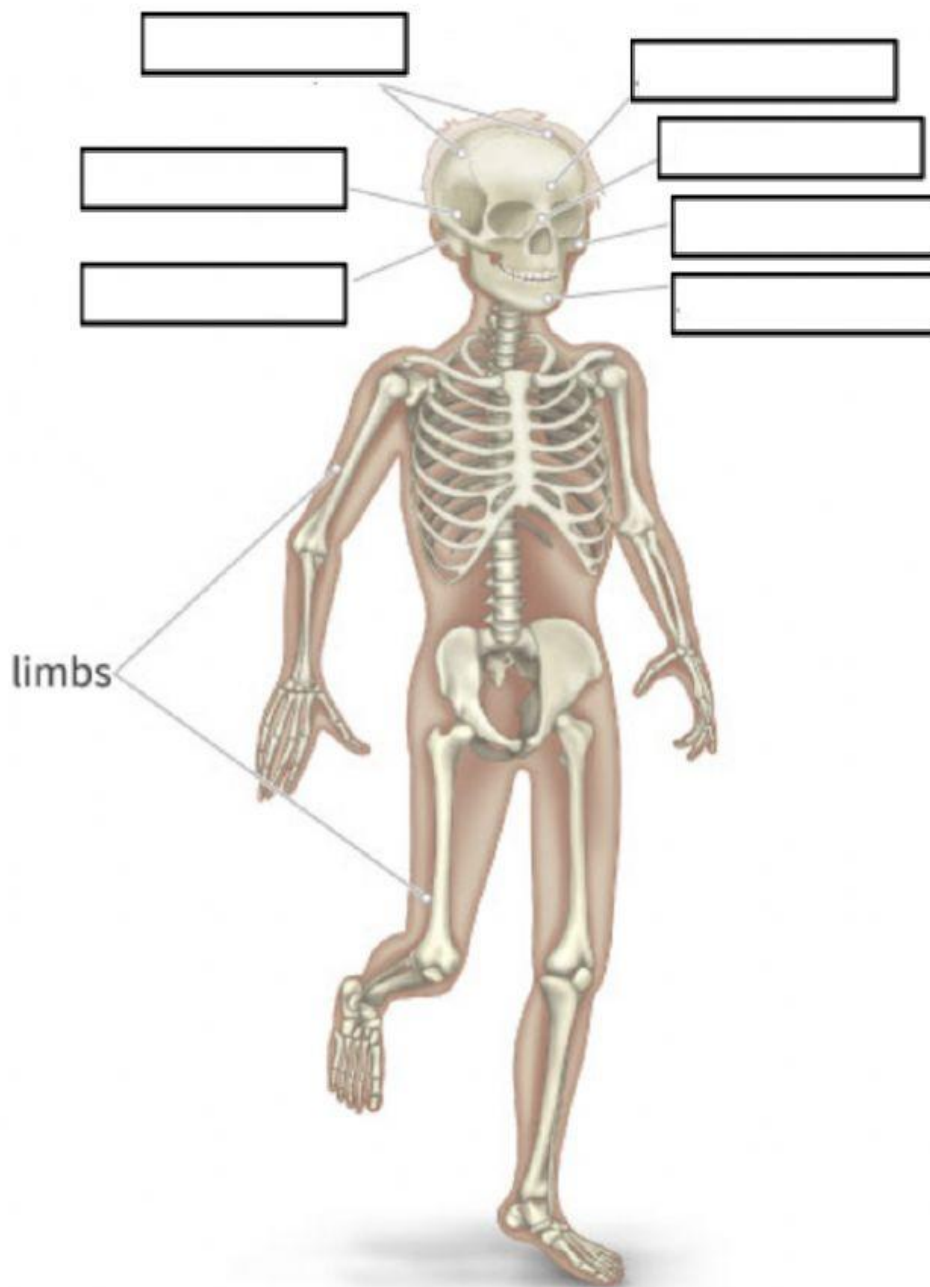

frontal

parietal

temporal

occipital

nasal

jawbone

cheekbones



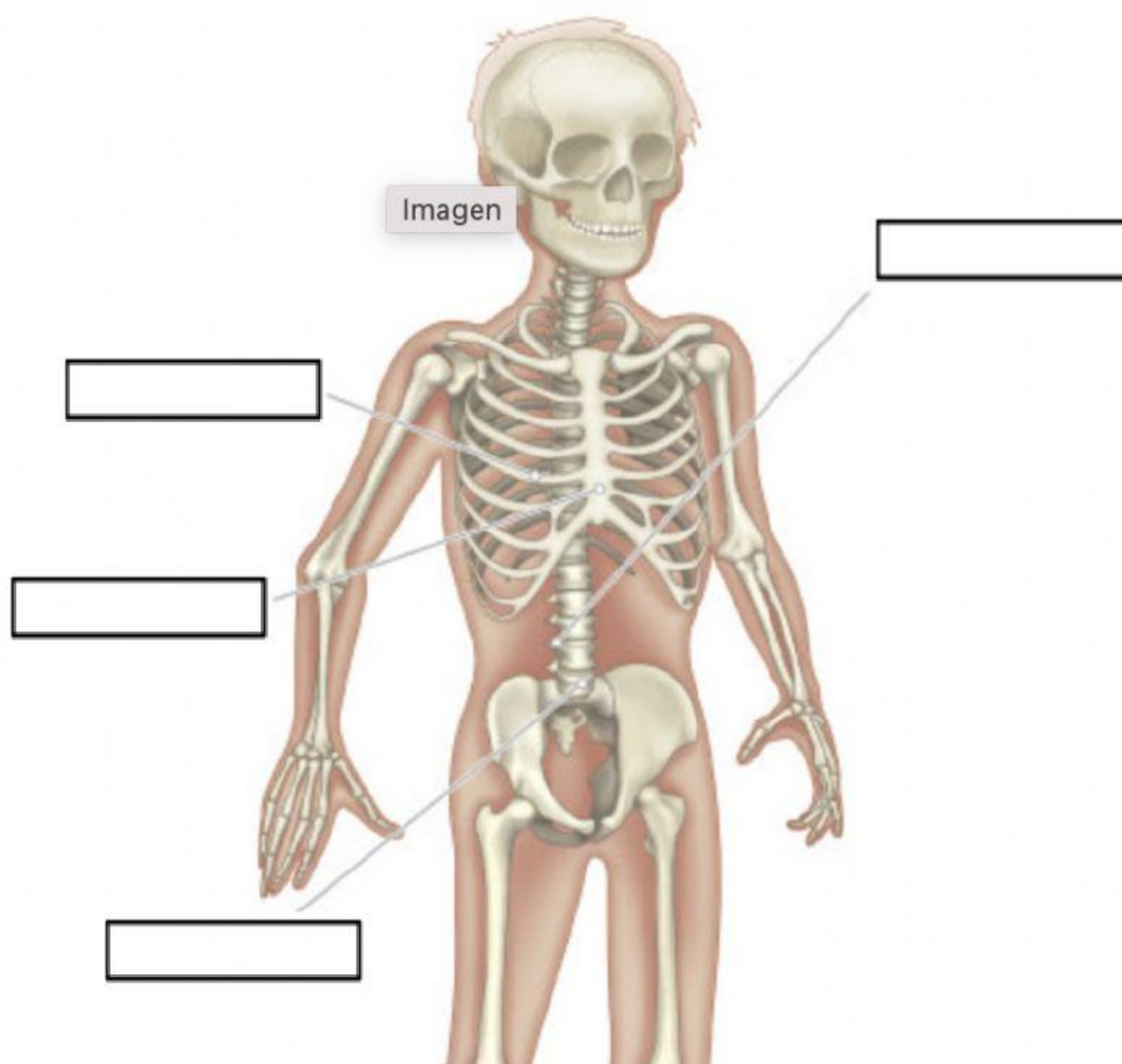

spine sternum ribs vertebrae



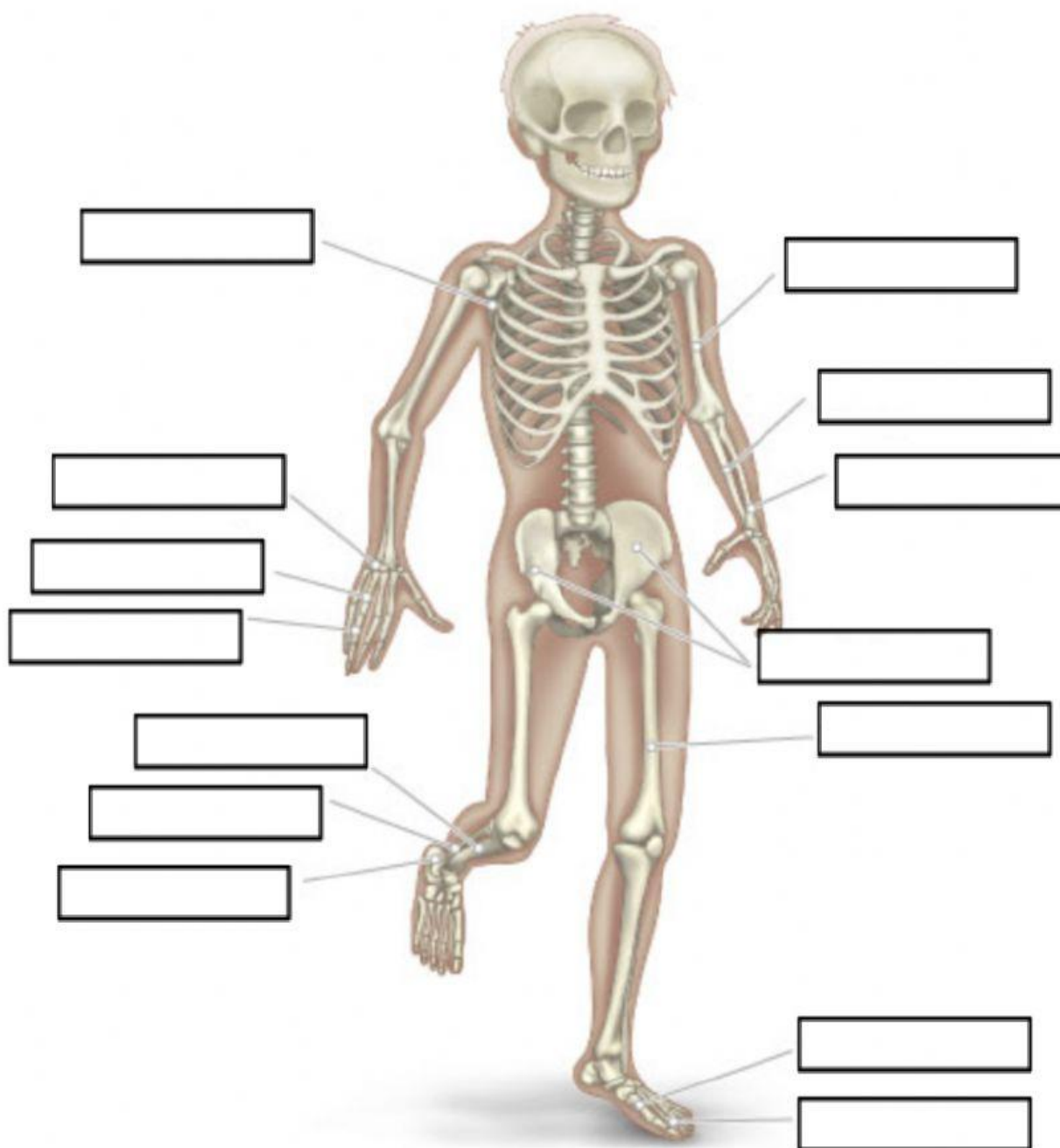

scapula	ulna	radius	humerus
carpal	metacarpal	phalanges	coaxial
femur	metatarsal	tarsal	tibia
	phalanges	fibula	