Labelling the Skeleton



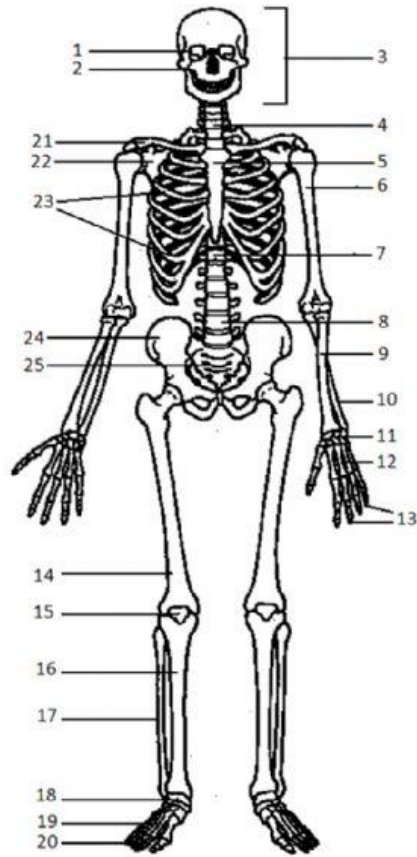

carpals (wrist)
 cervical vertebra
 clavicle
 cranium
 femur
 fibula
 humerus
 lumbar vertebra
 mandible (jawbone)
 metacarpals (hand)
 metatarsals (foot)
 orbit (eye socket)
 patella (kneecap)
 phalanges (toes)
 phalanges
 pelvis
 radius
 ribcage
 sacrum
 scapula
 sternum (chest plate)
 tarsals (ankle)
 thoracic vertebra
 tibia
 ulna

