

Caracol

Conduto
auditivo

Tímpano

Pavillón
auditivo

Trompa de
Eustaquio

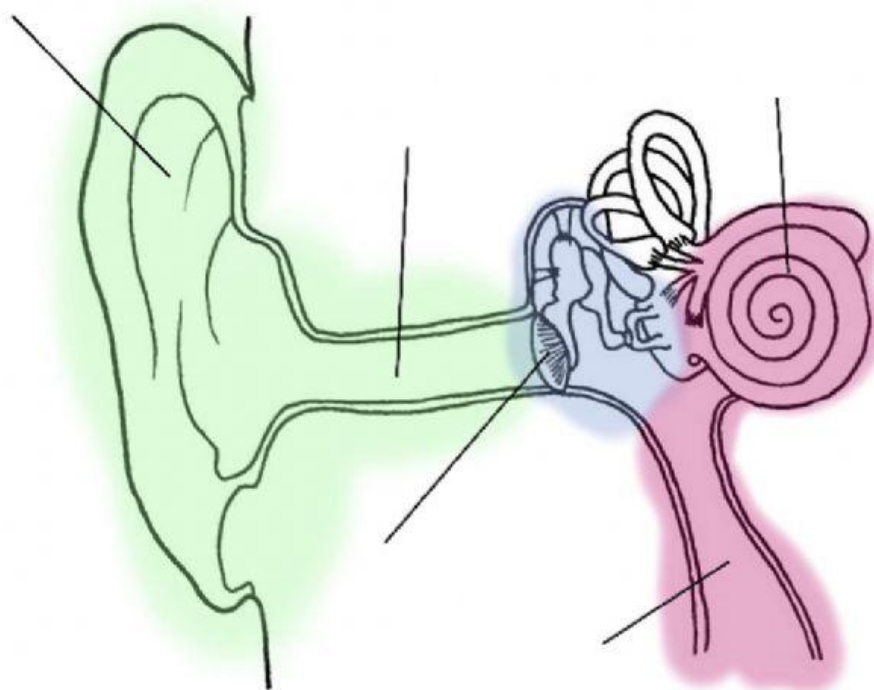

Pituitaria
amarela

Fosa
nasal

Bulbo
Olfactivo





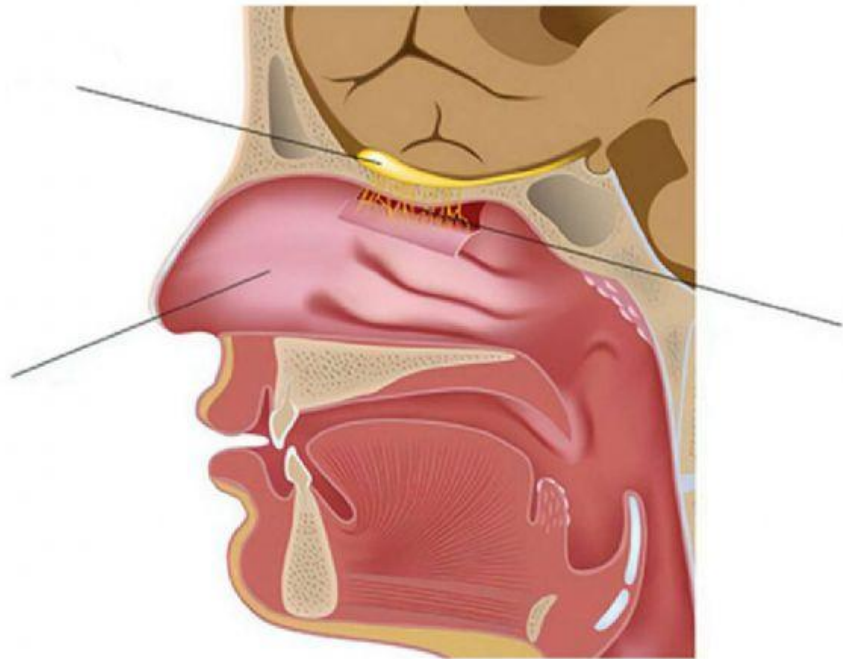

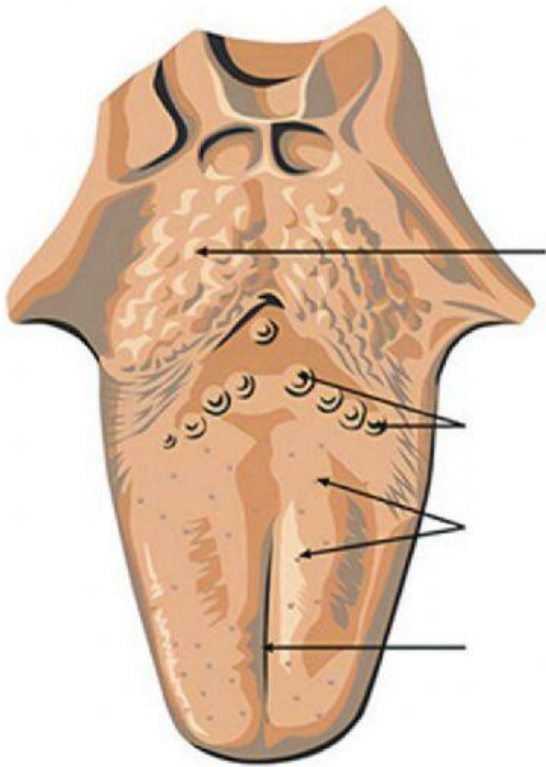

Papilas
funxiformes

Folículos
linguais

Papilas
calciformes

Suco

Cornea

Pupila

Nervio
óptico

Iris

Cristalino

Retina

Esclerótica





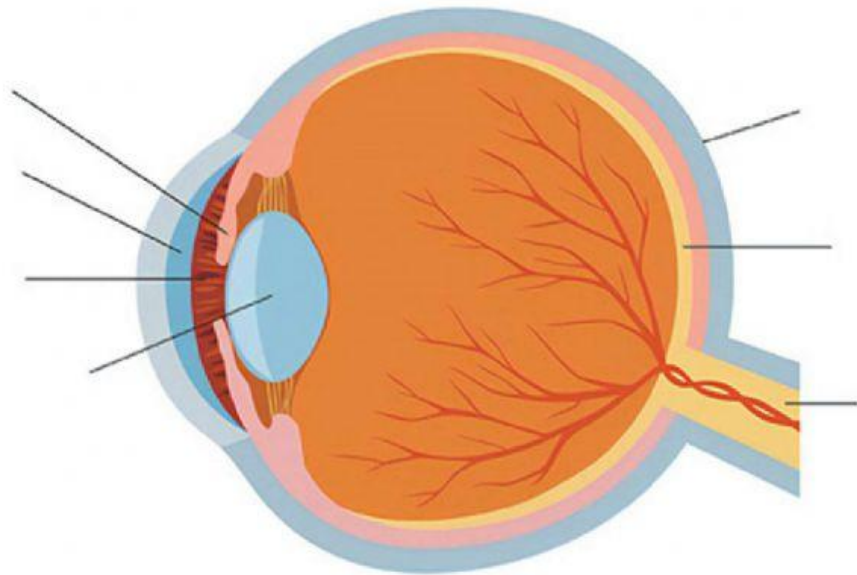

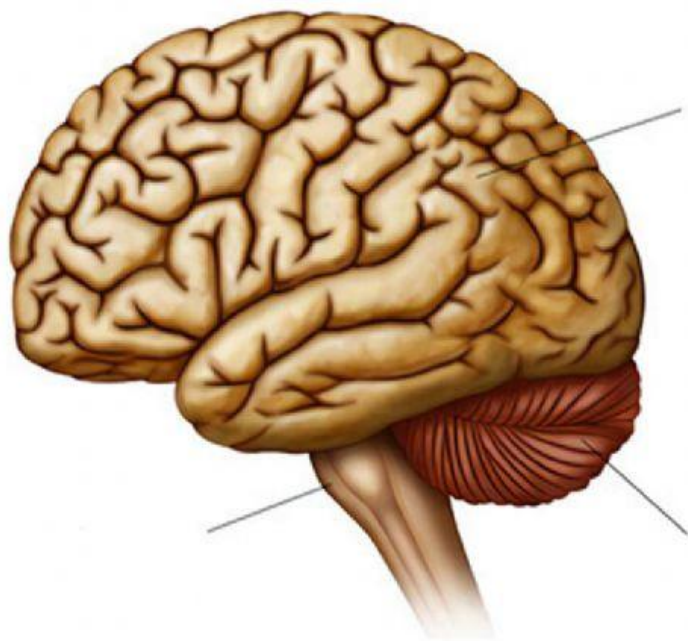

Cerebelo

Tronco
encefálico

Cerebro