El esqueleto humano



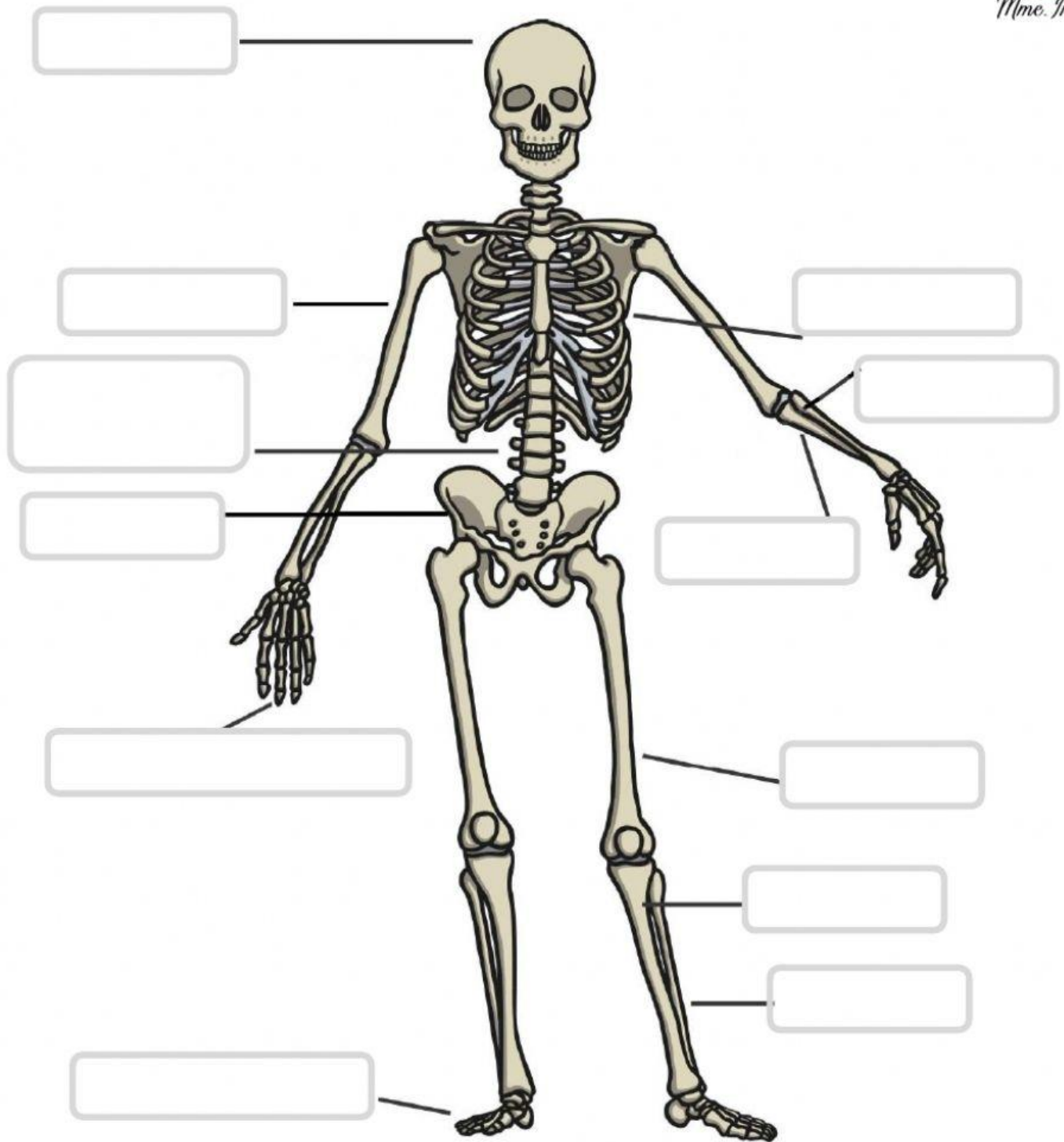

costillas

pelvis

Columna
vertebral

fémur

radio

húmero

cúbito

Columna
vertebral

tibia

peroné

cráneo

falanges mano

falanges pie

Le squelette humain



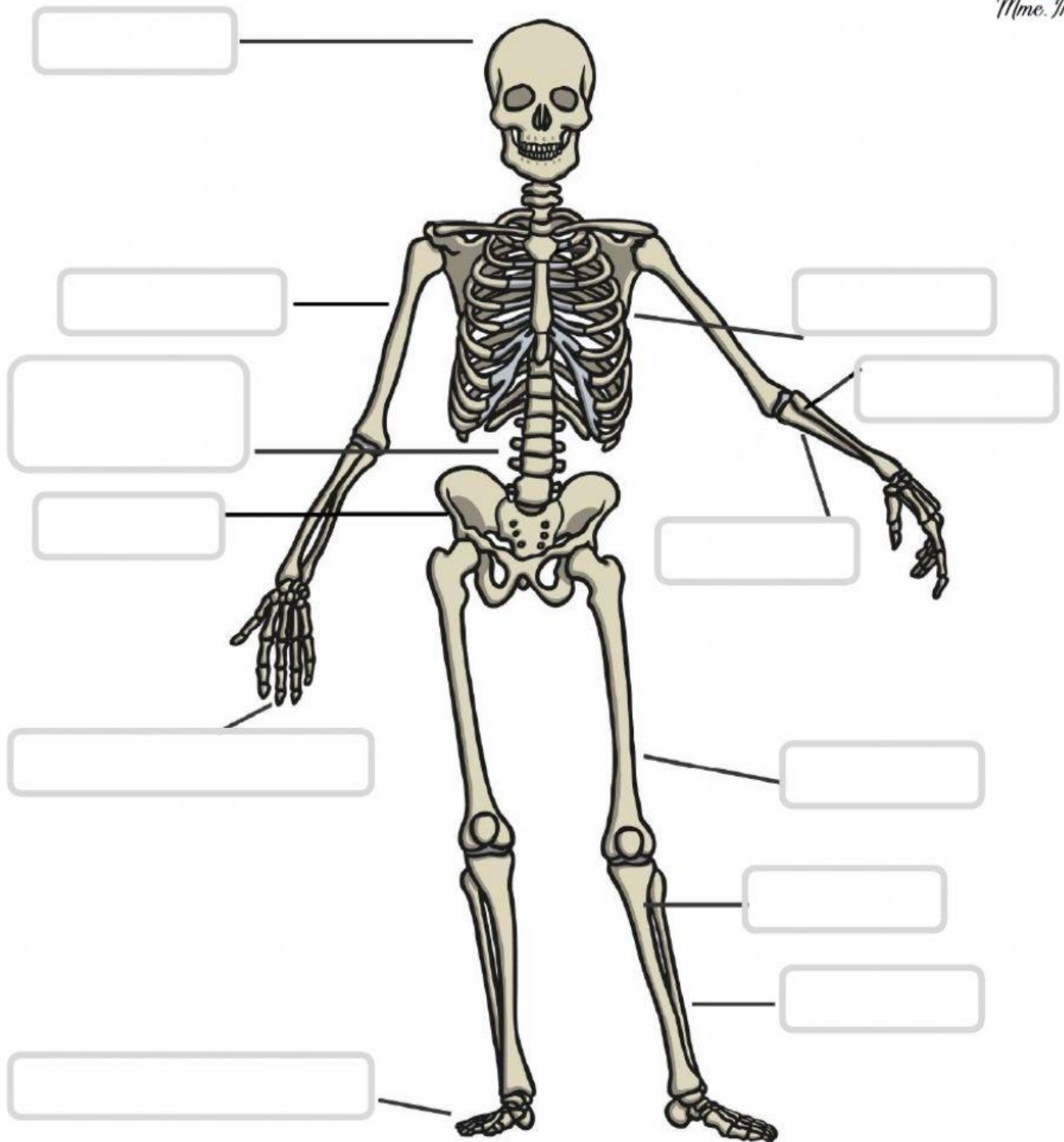

côtes

bassin

colonne

fémur

radius

humérus

cubitus

vertébrale

tibia

péroné

crâne

phalanges main

phalanges pied