

IRIS

LENS

RETINA

OPTIC
NERVE

PUPIL



 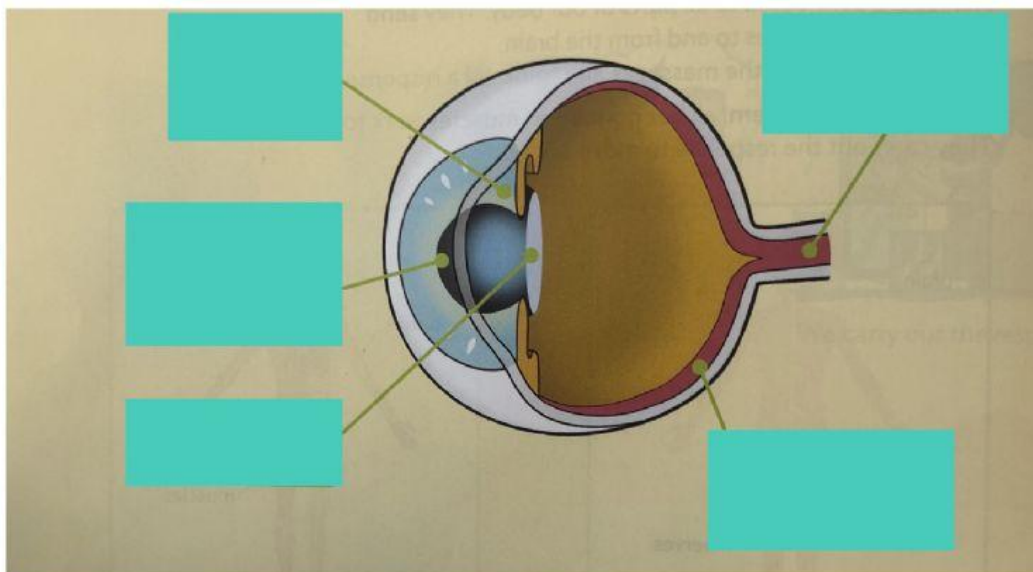  **LIVEWORKSHEETS**

PINNA

EARDRUM

COCHLEA

EAR
CANAL



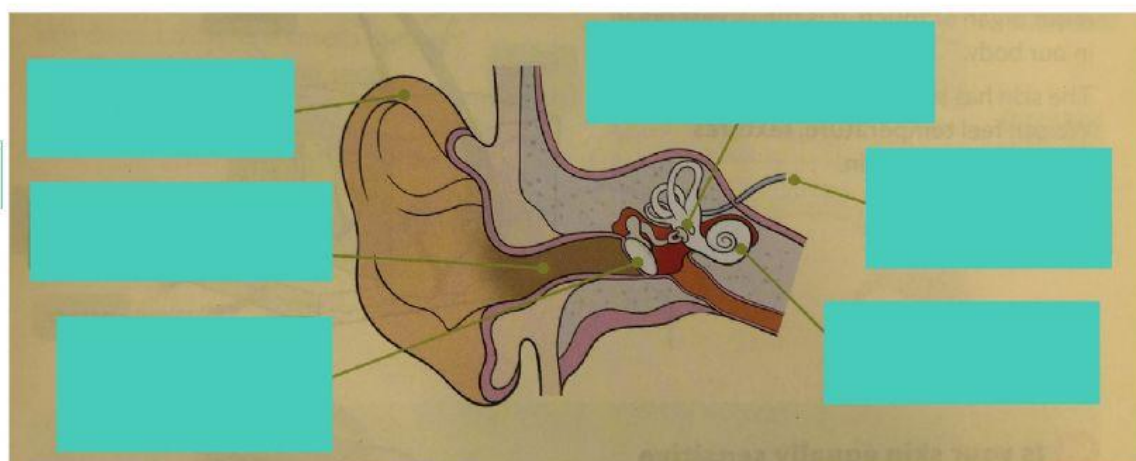

SMALL BONES

AUDITORY NERVE

  **LIVEWORKSHEETS**