Central nervous system



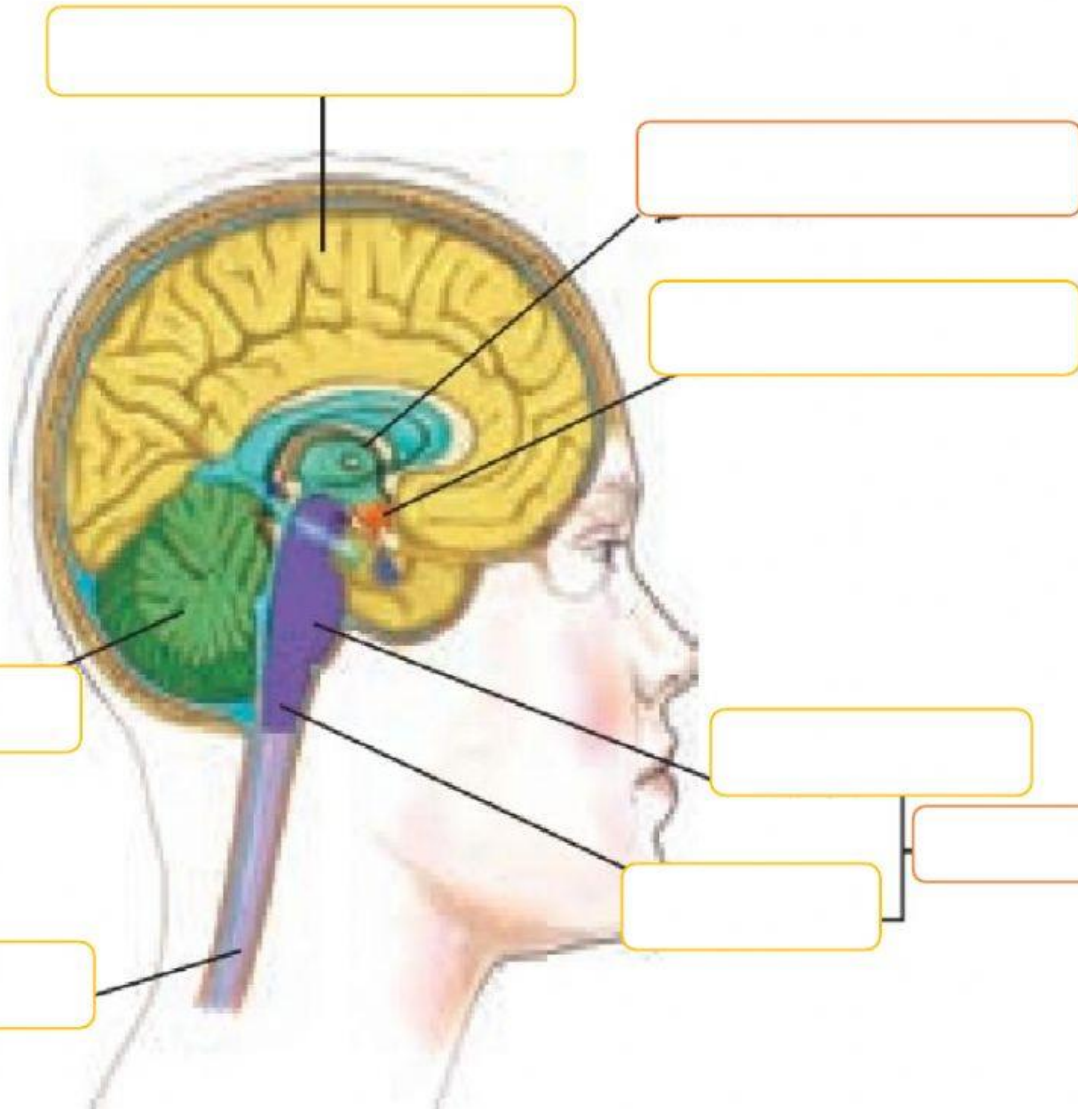

Medulla oblongata

cerebellum

cerbrum

Brain stem

thalamus

Spinal cord

hypothalamus

pons