Human Heart



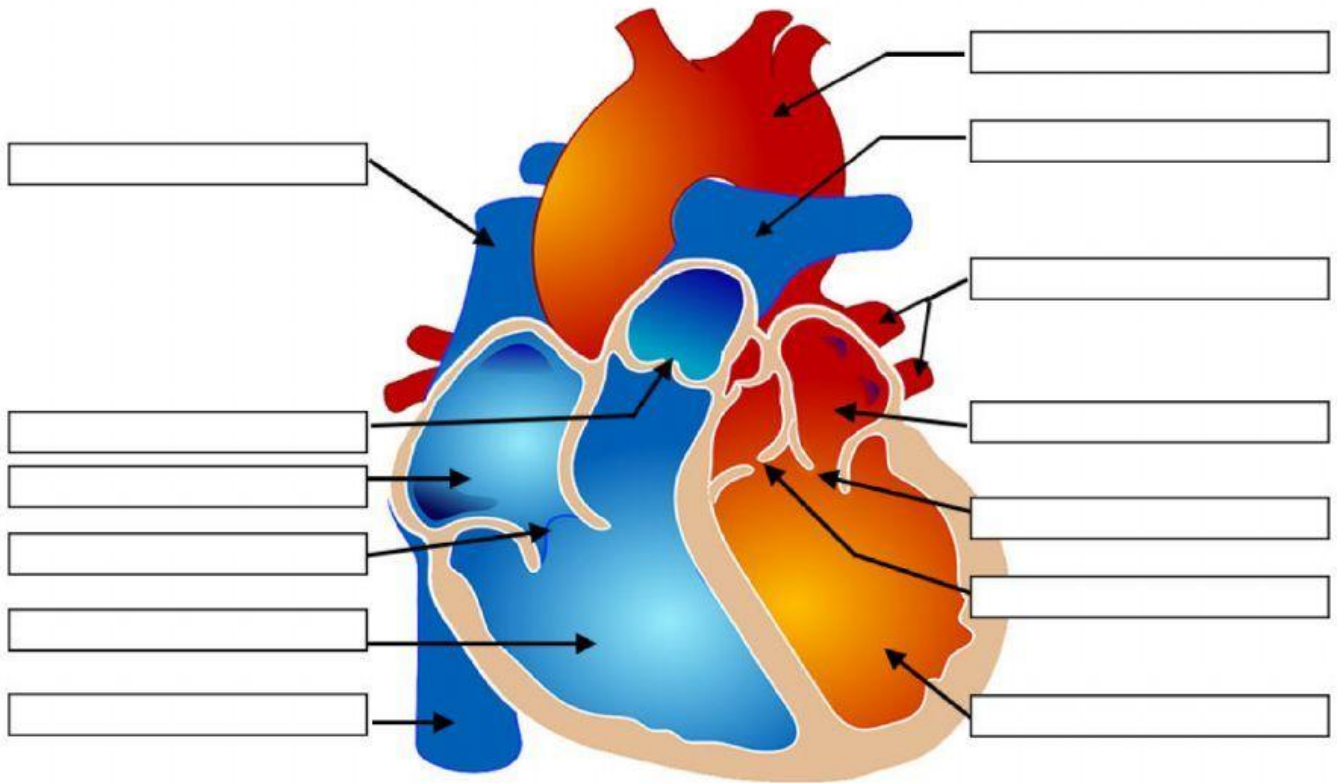

Left Atrium | Right Atrium | Left Ventricle | Right Ventricle

Aorta | Pulmonary Veins | Pulmonary Artery | Superior Vena Cava | Inferior Vena Cava

Bicuspid Valve | Tricuspid Valve | Aortic Valve | Pulmonary Valve