NASAL CAVITY



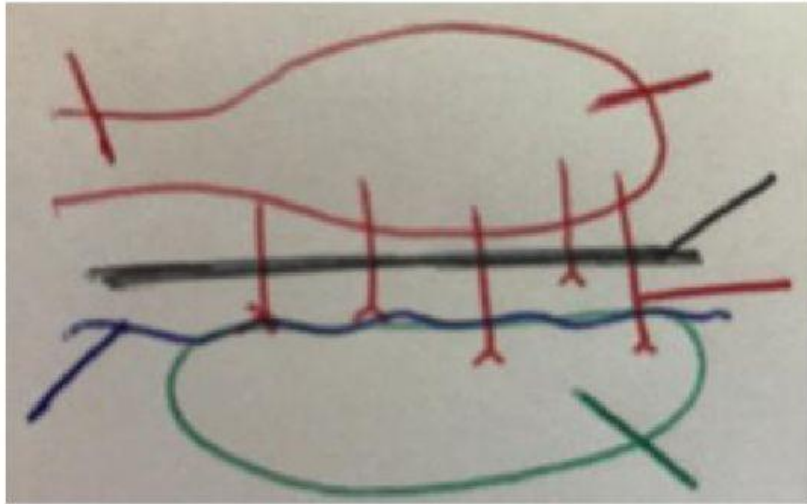

SKIN



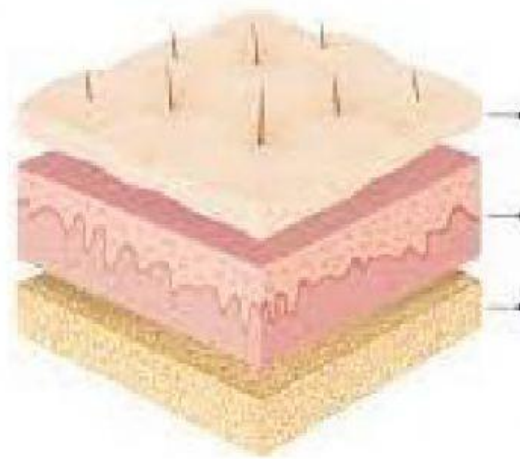

OTHER STRUCTURES OF THE SKIN



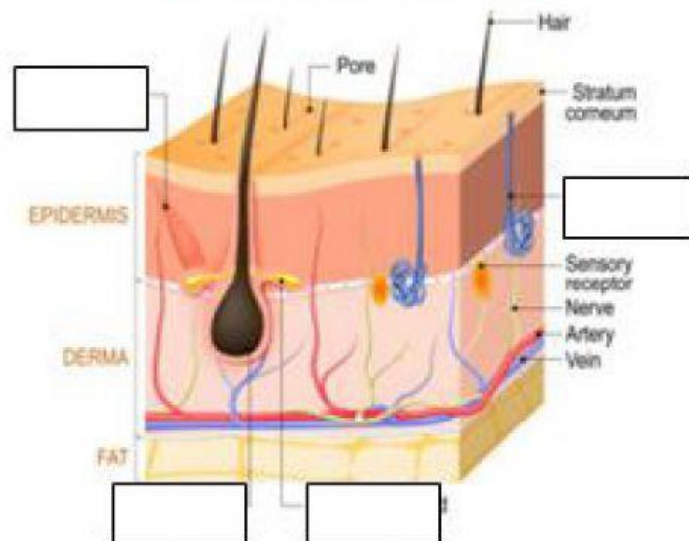

EYE



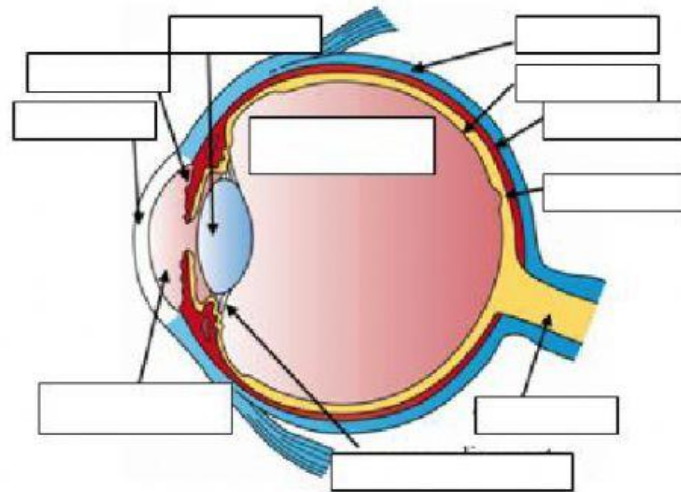

EAR



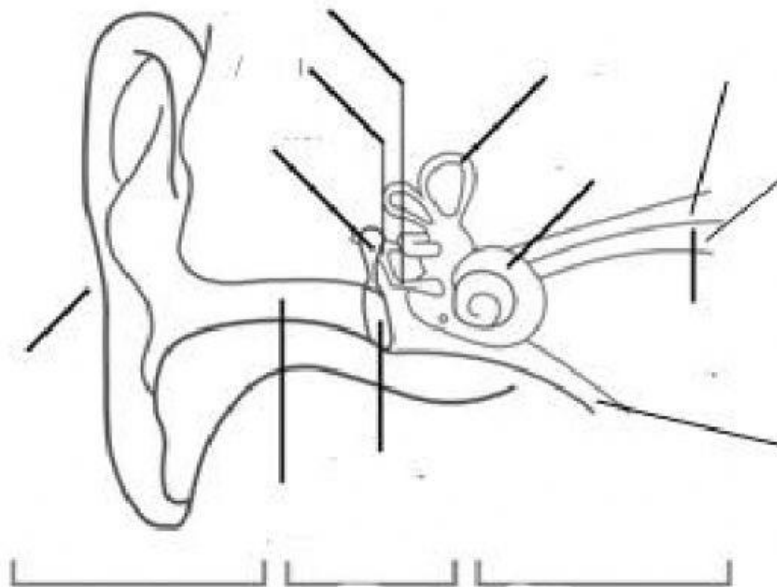

SEX CELLS



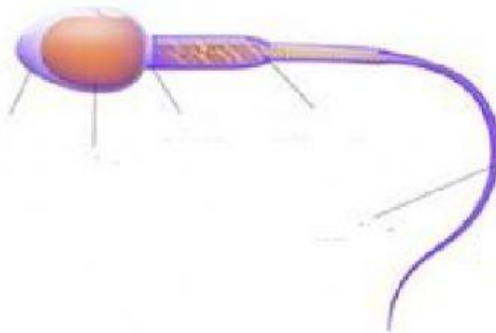

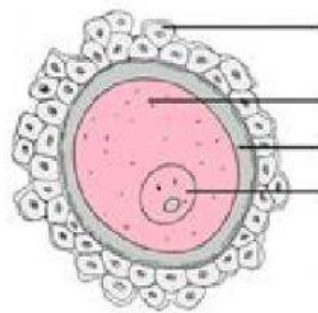

MALE SYSTEM



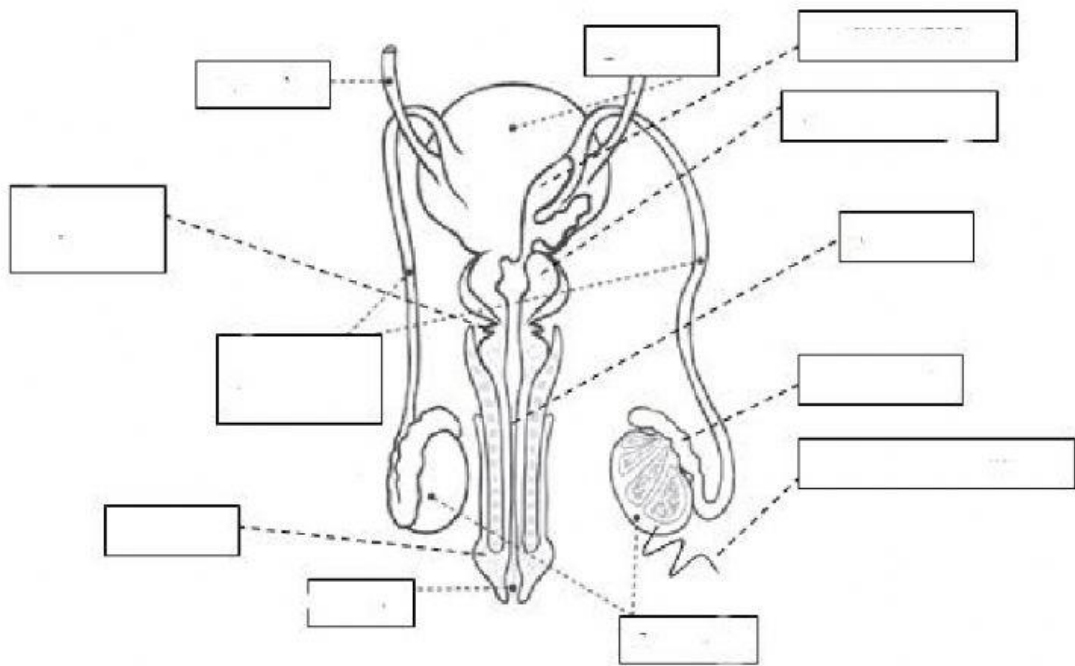

FEMALE SYSTEM



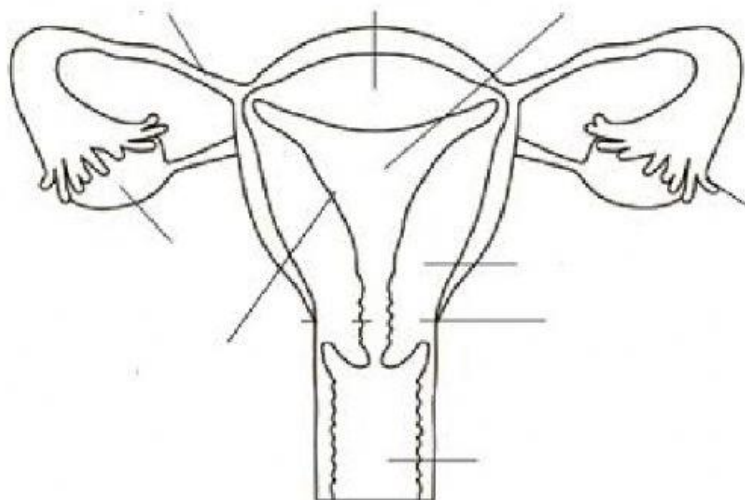

OVARY

