The respiratory system

Larinx and pharinx



Pulmonary alveoli



Bronchi and bronchioles



Left lung



Nose and mouth



Trachea



Right lung



Drag the images in the right places



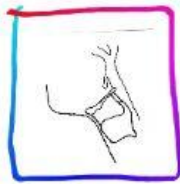

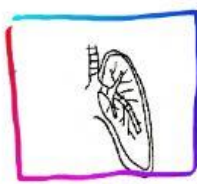

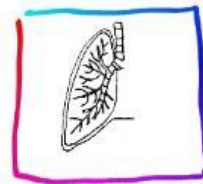

Maestra Eva