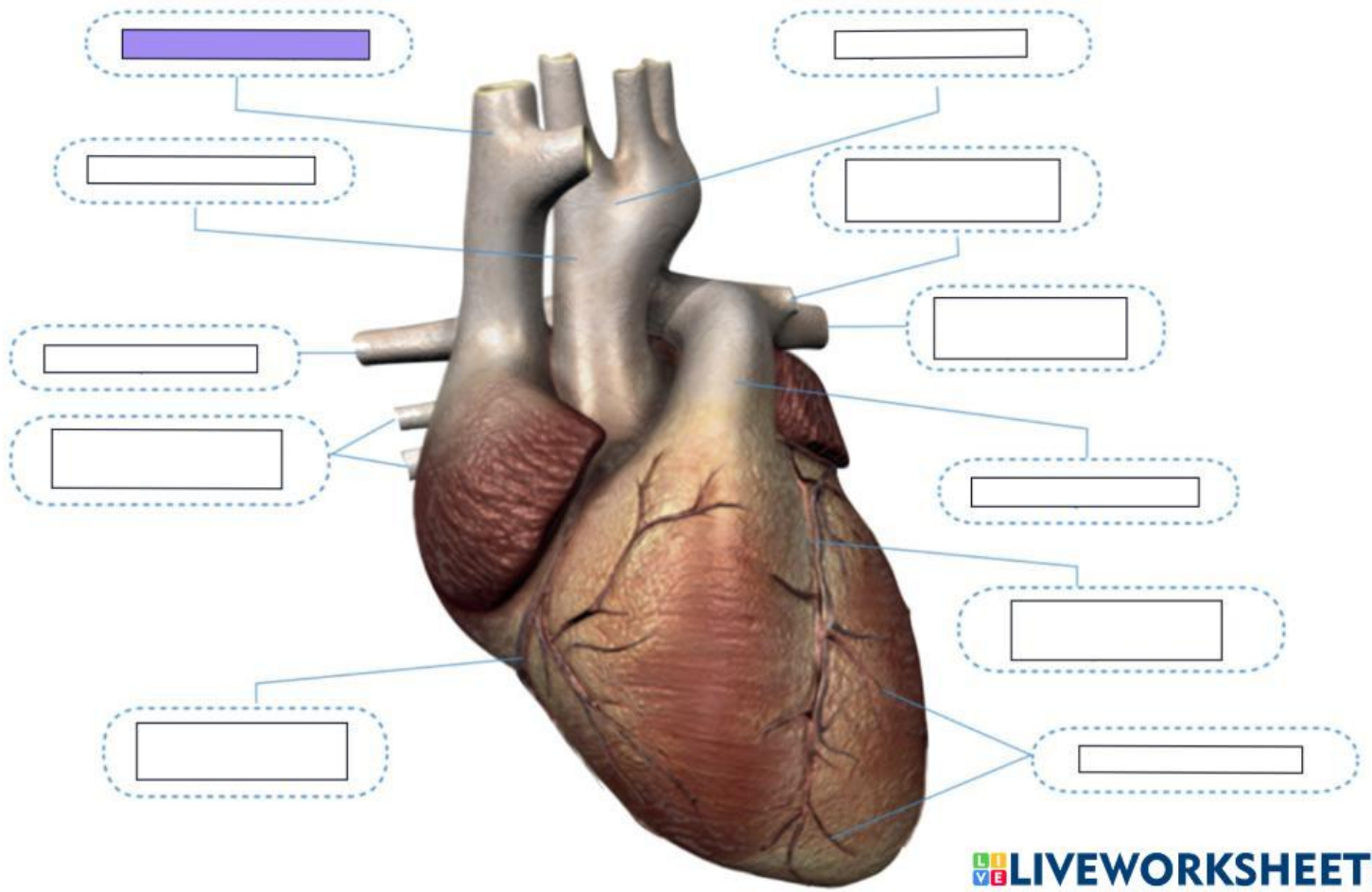
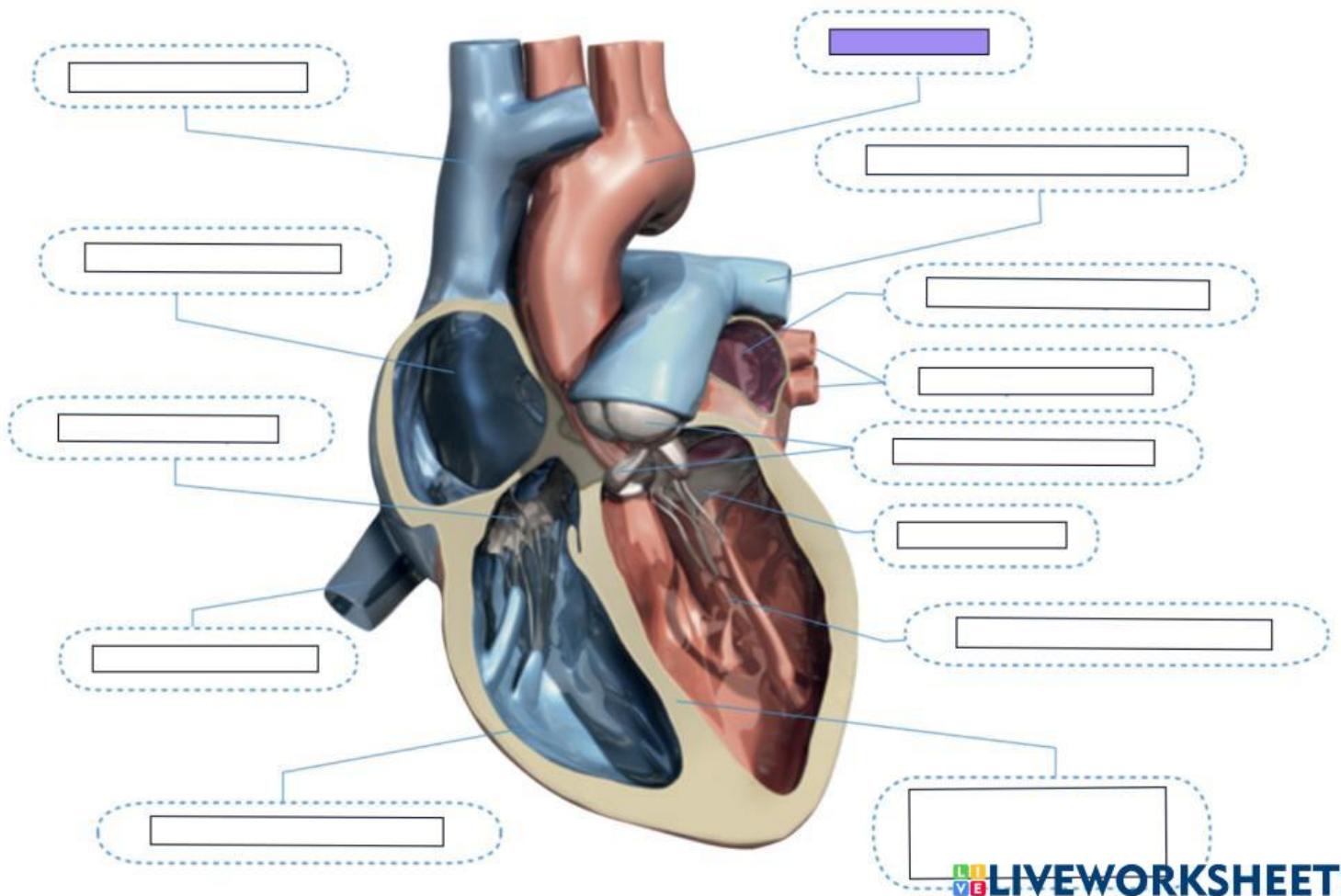
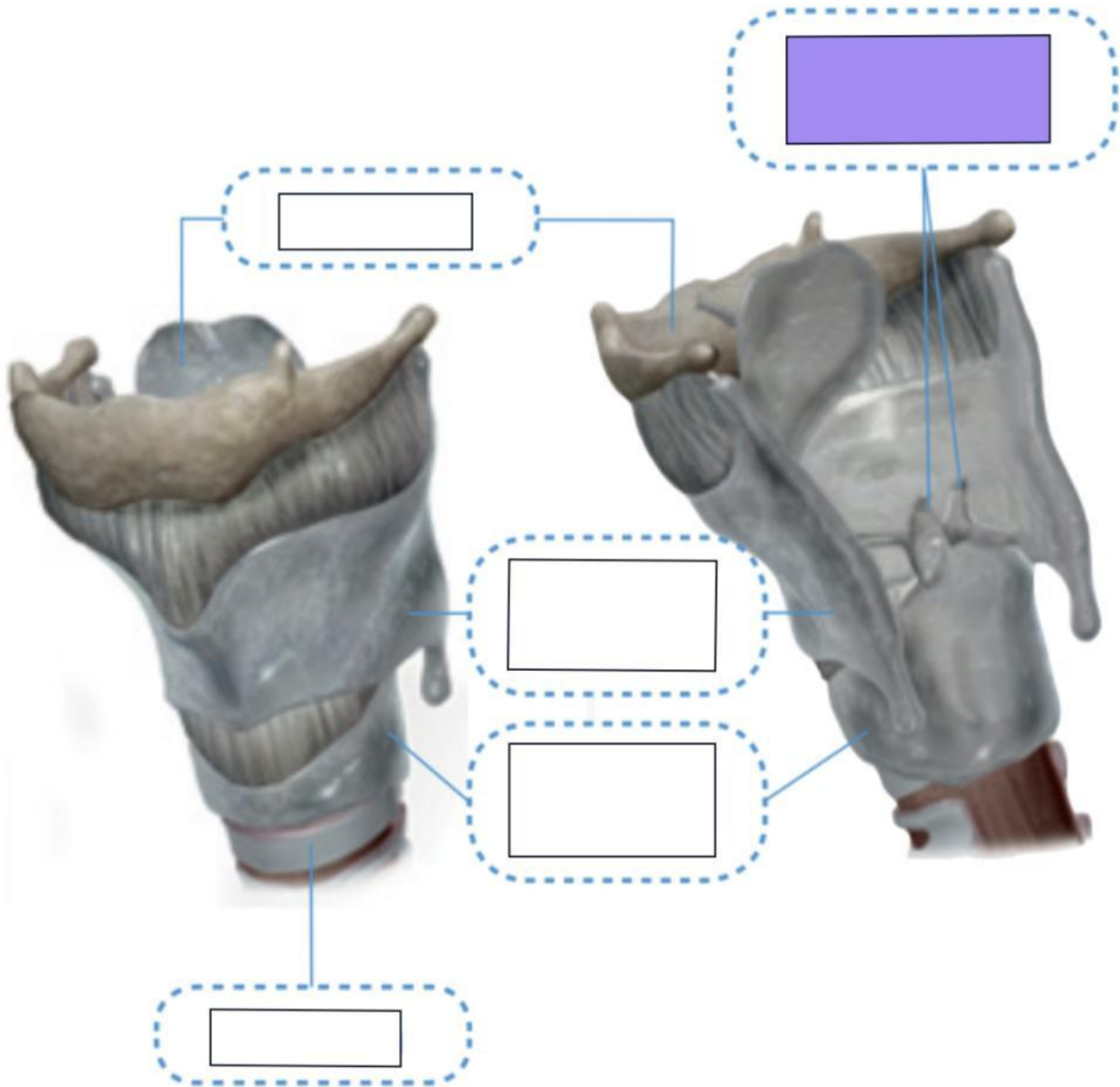
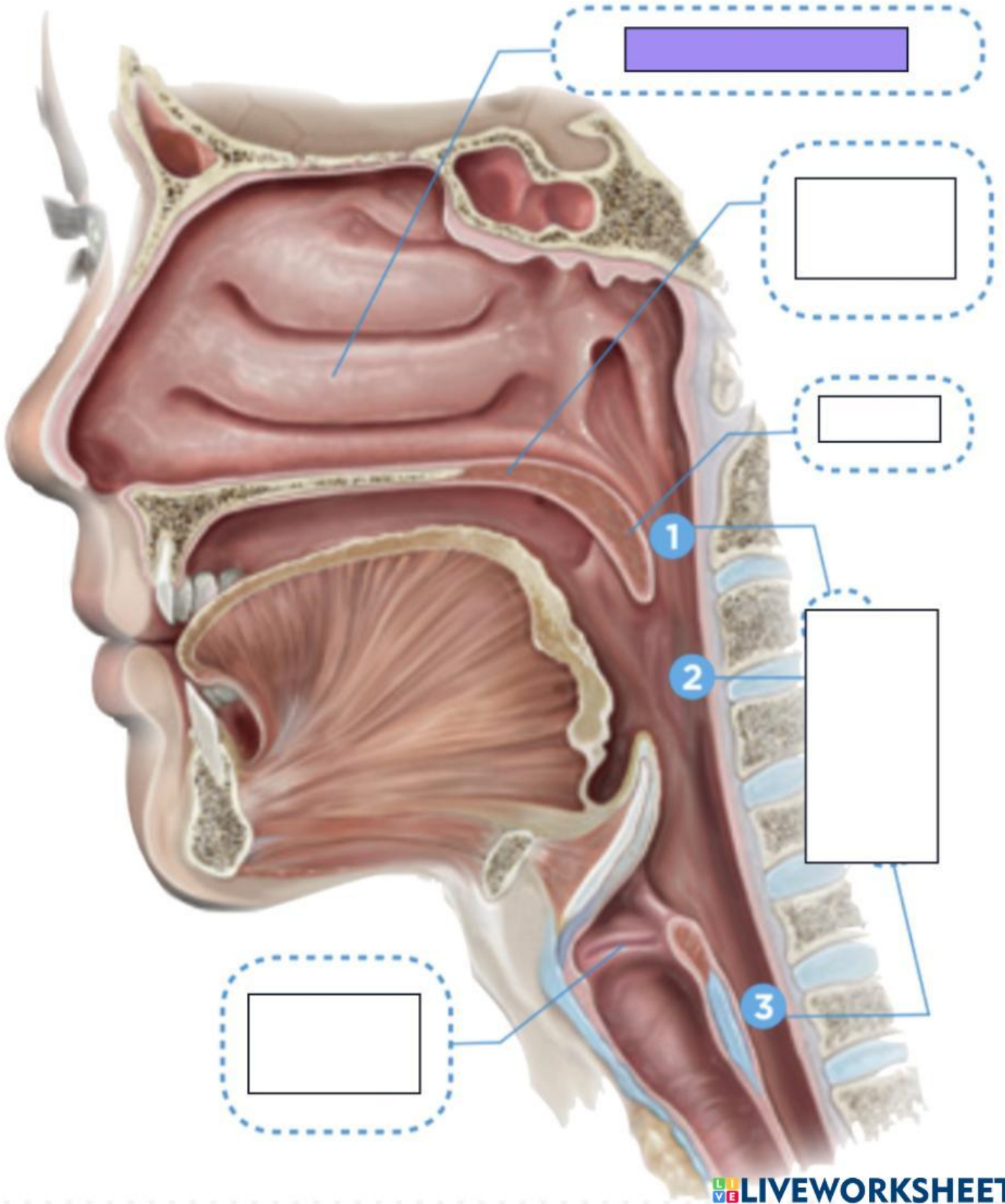
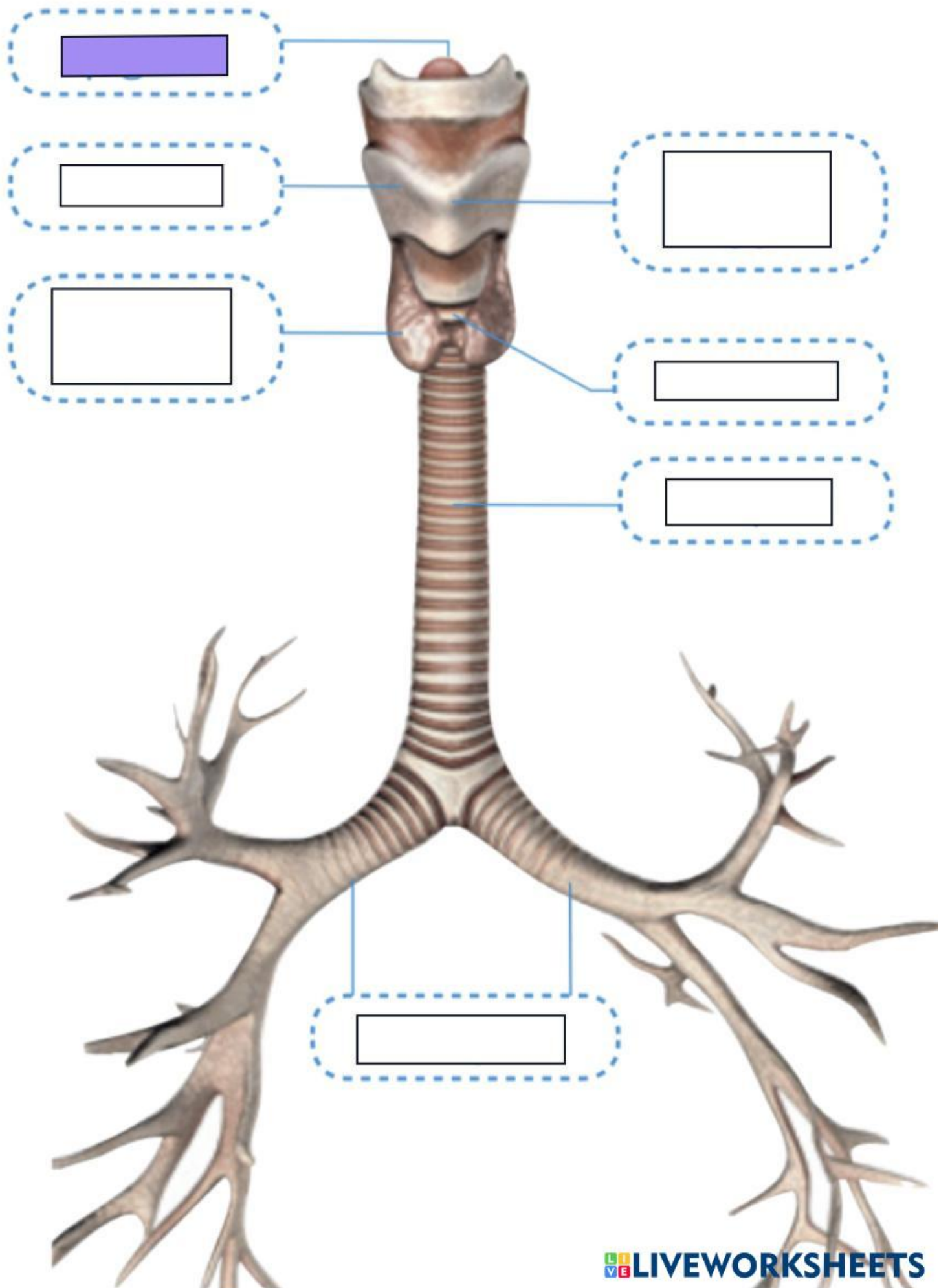












¡IMPORTANTE!

Nodo
↳ rudo

venas
cava
superior

entre
auricula
y ventrículo.

AD

AI

VD

VI

Inervación:

Los pulmones
no músculo

