Bones of the Pelvis



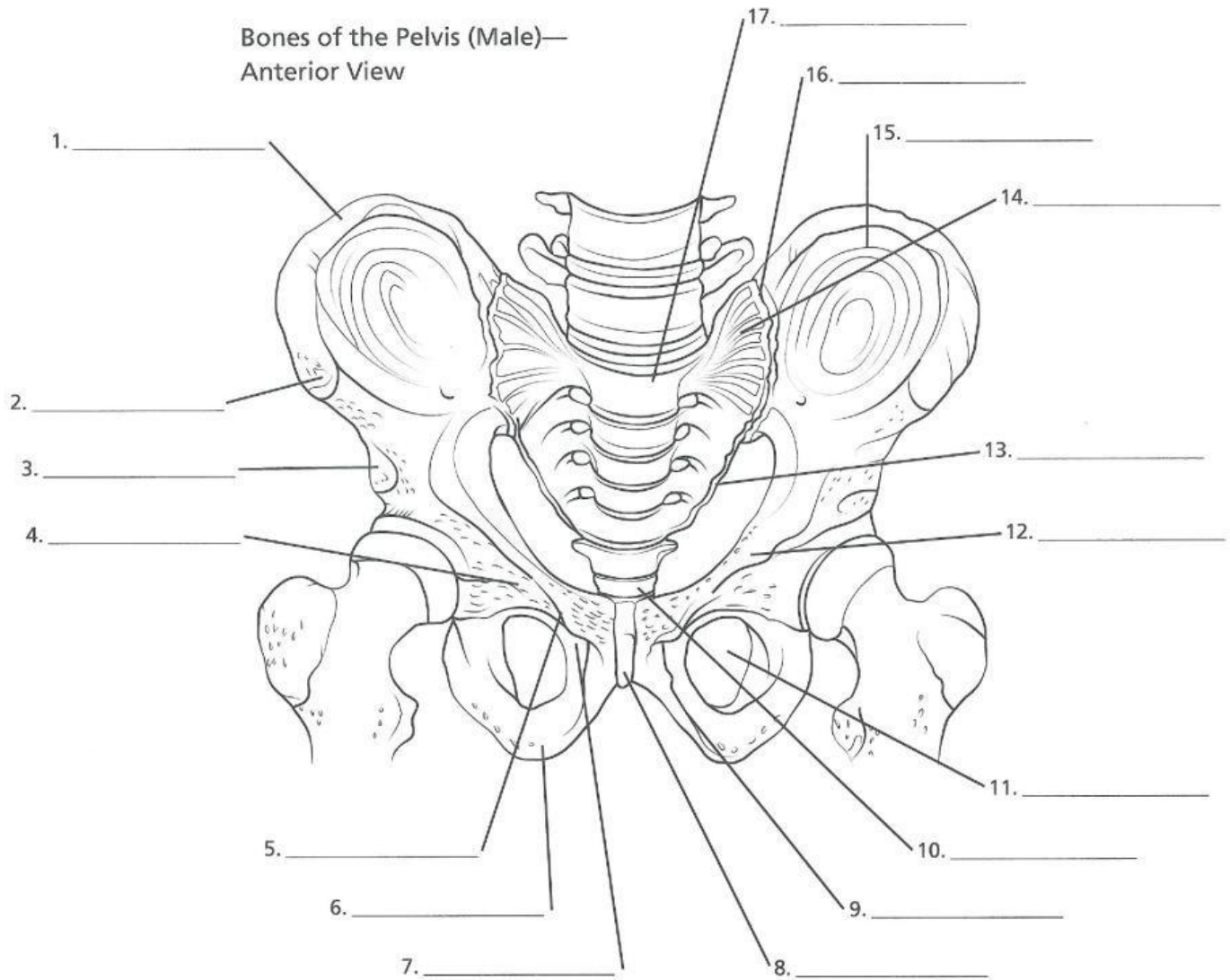

Answers

1. Iliac crest, 2. Anterior superior iliac spine, 3. Anterior inferior iliac spine, 4. Superior pubic ramus, 5. Pectineal line, 6. Pubic tubercle, 7. Pubic symphysis, 8. Inferior pubic ramus, 9. Inferior iliac ramus, 10. Coccyx, 11. Sacrum, 12. Sacral promontory, 13. Sacral foramen, 14. Sacral body, 15. Sacral canal, 16. Sacral hiatus, 17. Sacral promontory.