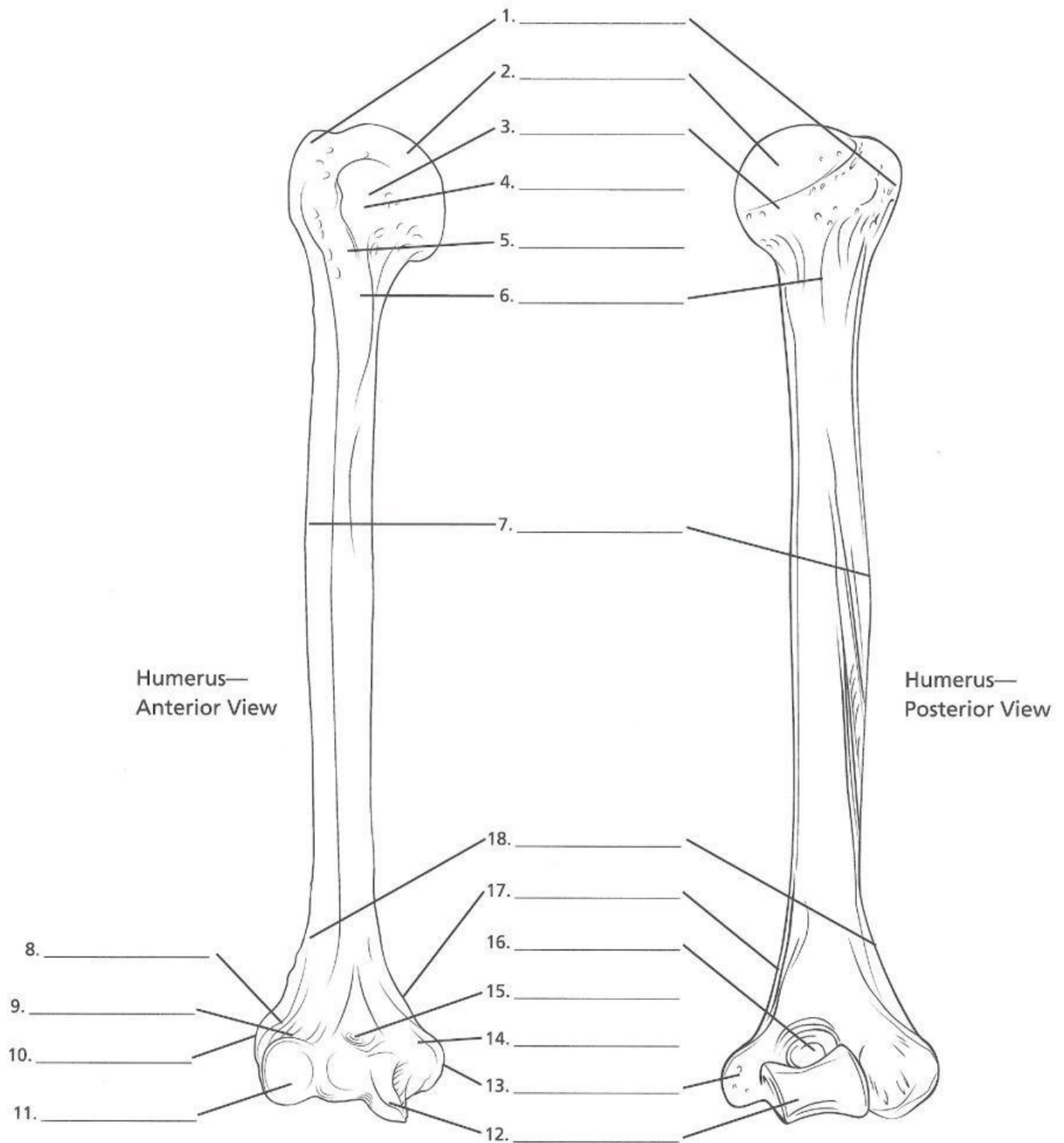




Answers

1. Greater tubercle, 2. Head of humerus, 3. Anatomical neck, 4. Lesser tubercle, 5. Intertubercular sulcus, 6. Surgical neck, 7. Deltoid tuberosity, 8. Lateral condyle of humerus, 9. Radial fossa, 10. Lateral epicondyle, 11. Capitulum, 12. Trochlea, 13. Medial epicondyle, 14. Medial condyle of humerus, 15. Coronoid fossa, 16. Olecranon fossa, 17. Medial supracondylar ridge, 18. Lateral supracondylar ridge