Bones of the Upper Limb

Shoulder Joint—Superior View



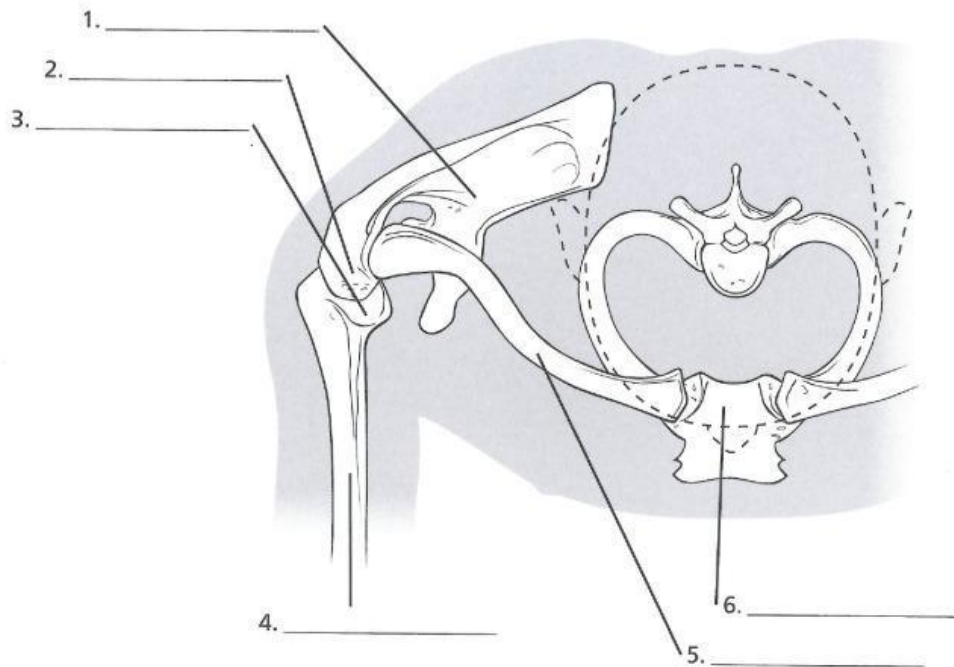

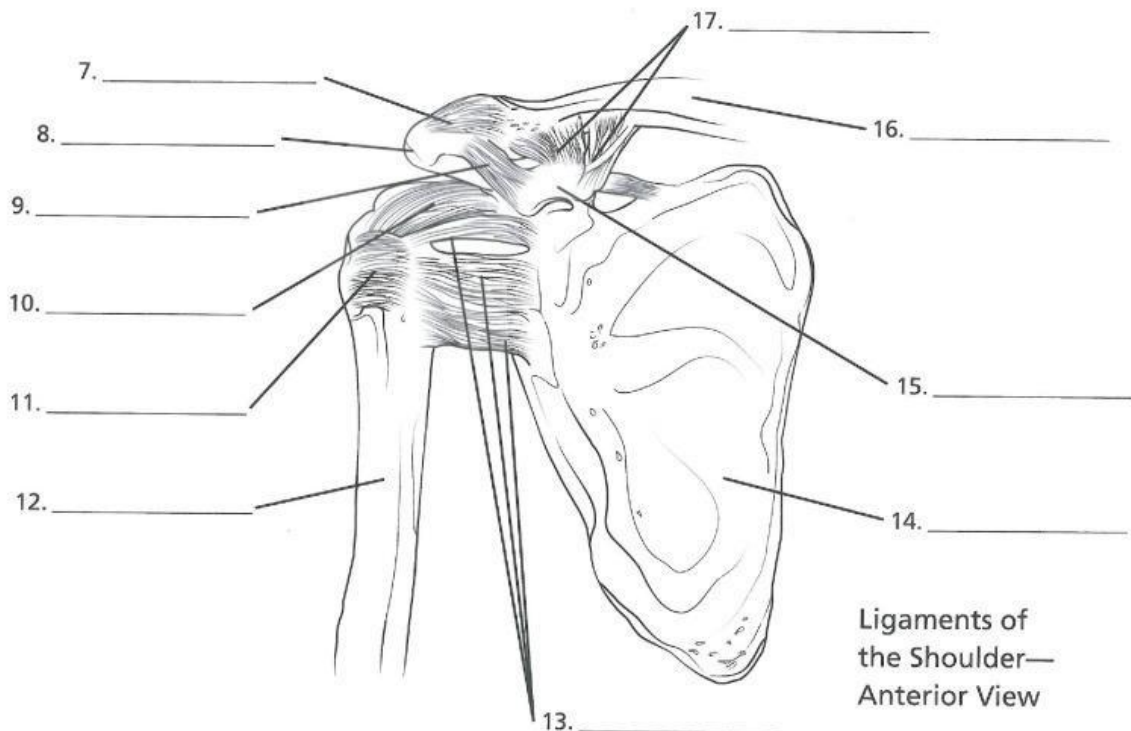

Ligaments of
the Shoulder—
Anterior View

Answers

1. Scapula, 2. Acromion, 3. Head of humerus, 4. Shaft of humerus, 5. Clavicle, 6. Manubrium of sternum, 7. Acromioclavicular ligament, 8. Coracoclavicular ligament, 9. Coracohumeral ligament, 10. Transverse humeral ligament, 11. Shaft of humerus, 12. Coracoclavicular ligament, 13. Glenohumeral ligaments, 14. Scapula, 15. Coracoid process, 16. Clavicle, 17. Acromion.