Cage

Rib Cage—Anterior View



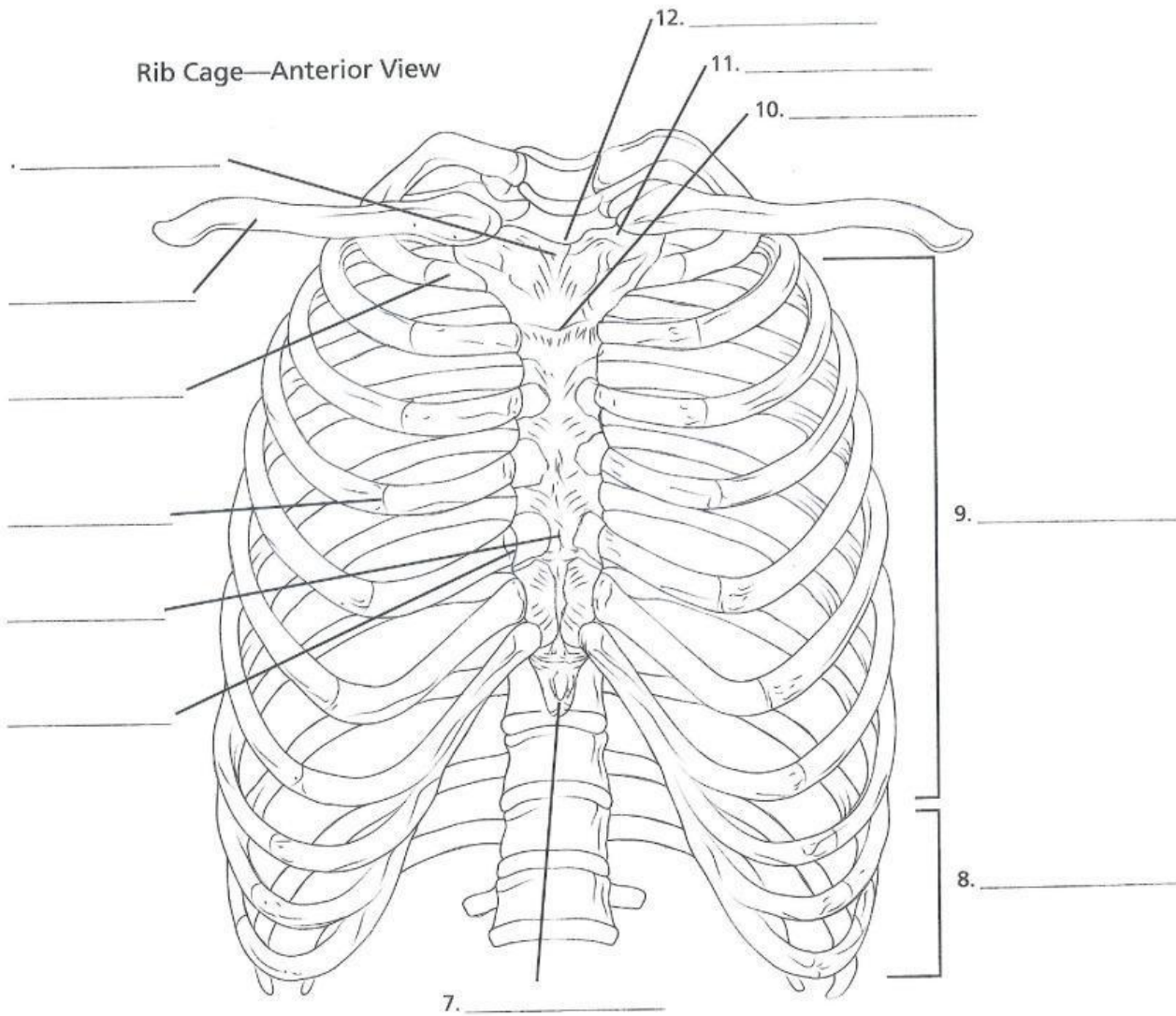

ers

1. Manubrium of sternum, 2. Clavicle, 3. Costal cartilage, 4. Costochondral joint, 5. Body of sternum, 6. Sternocostal angle, 7. Xiphoid process of sternum, 8. True ribs (pairs 8-10), 9. False ribs (pairs 1-7), 10. Sternum, 11. Sternum angle, 12. Suprasternal jugula