

尿液沈渣

1. 圖中為尿沉渣鏡檢結果

此crystal為

- (A) leucine crystal
- (B) tyrosine crystal
- (C) cysteine crystal
- (D) cholesterol crystal



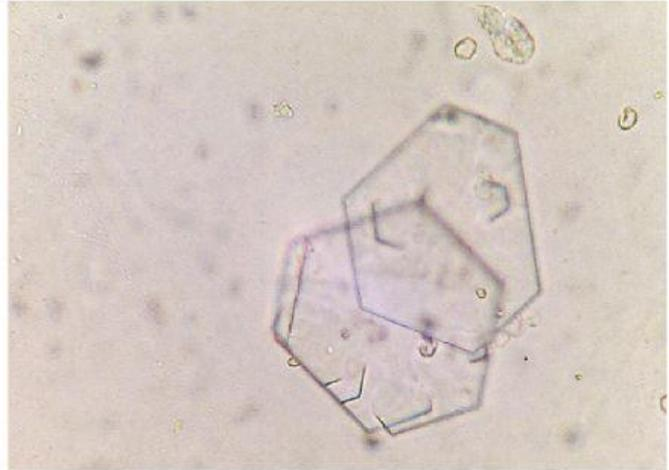

2. 圖中為尿沉渣鏡檢結果

箭頭指示為何者

- (A) leucine crystal
- (B) calcium oxalate crystal
- (C) uric acid crystal
- (D) triple phosphate crystal



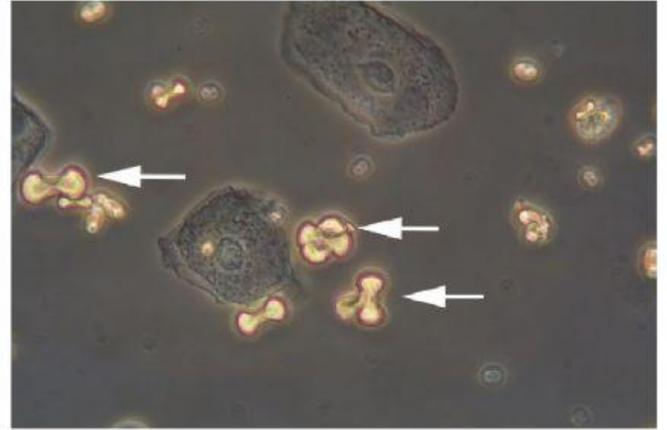

3. 圖中為尿沉渣鏡檢結果

箭頭指示為何者

- (A) leucine crystal
- (B) uric acid crystal
- (C) triple phosphate crystal
- (D) calcium oxalate crystal



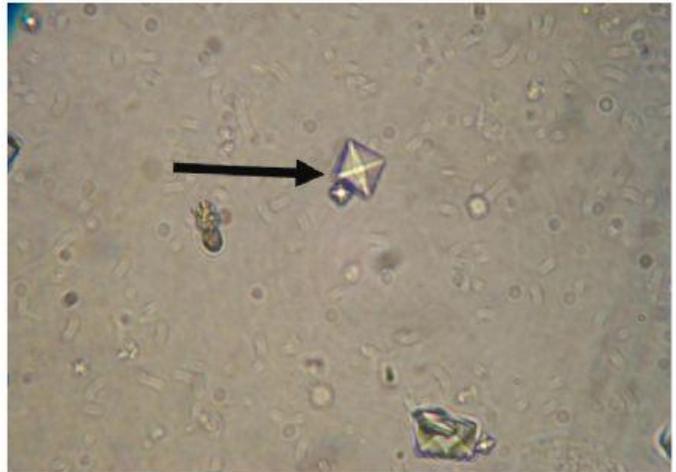

4. 圖中為尿沉渣鏡檢結果

箭頭指示為何者

- (A) air bubble
- (B) fiber
- (C) starch
- (D) WBC



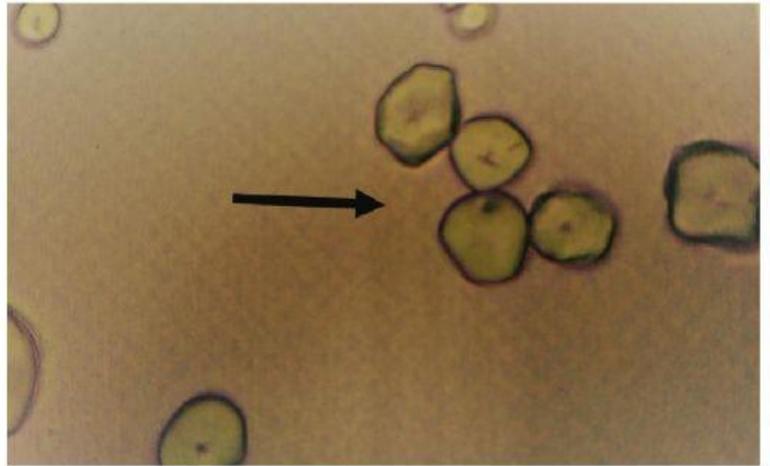

5. 圖中為尿沉渣鏡檢結果

箭頭指示為何者

- (A) ammonia biurate crystal
- (B) uric acid crystal
- (C) tyrosine crystal
- (D) triple phosphate crystal



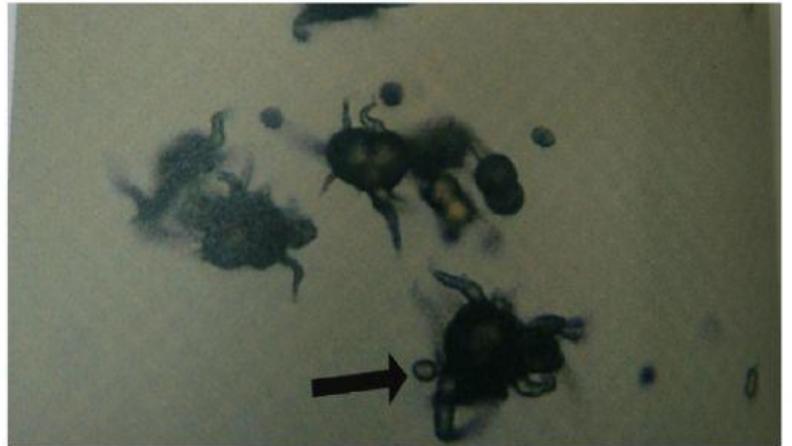

6. 圖中為尿沉渣鏡檢結果

箭頭指示為何者

- (A)renal tubule epithelial cell
- (B)transitional epithelial cell
- (C)squamous epithelial cell
- (D)Mucus



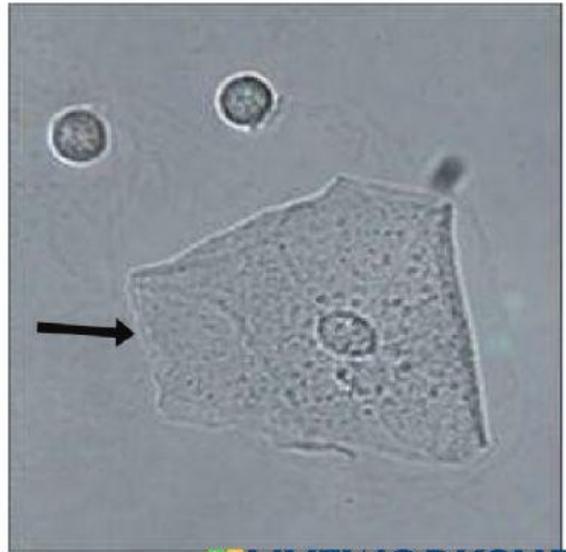

7. 圖中為尿沉渣鏡檢結果

箭頭指示為何者

- (A)renal tubule epithelial cell
- (B)transitional epithelial cell
- (C)squamous epithelial cell
- (D)Mucus



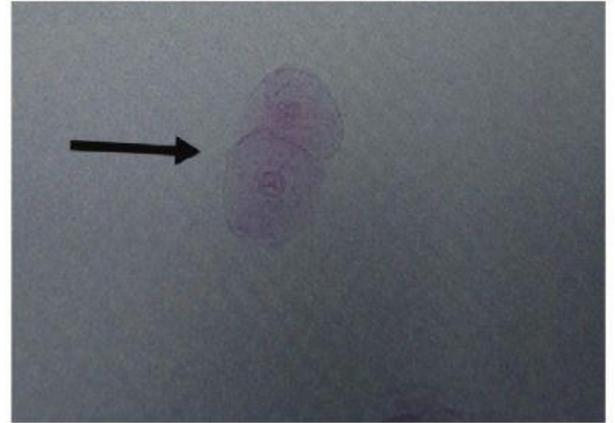

8. 圖中為尿沉渣鏡檢結果

箭頭指示為何者

- (A) hyaline cast
- (B) fiber
- (C) waxy cast
- (D) cellular cast

