SKELETON



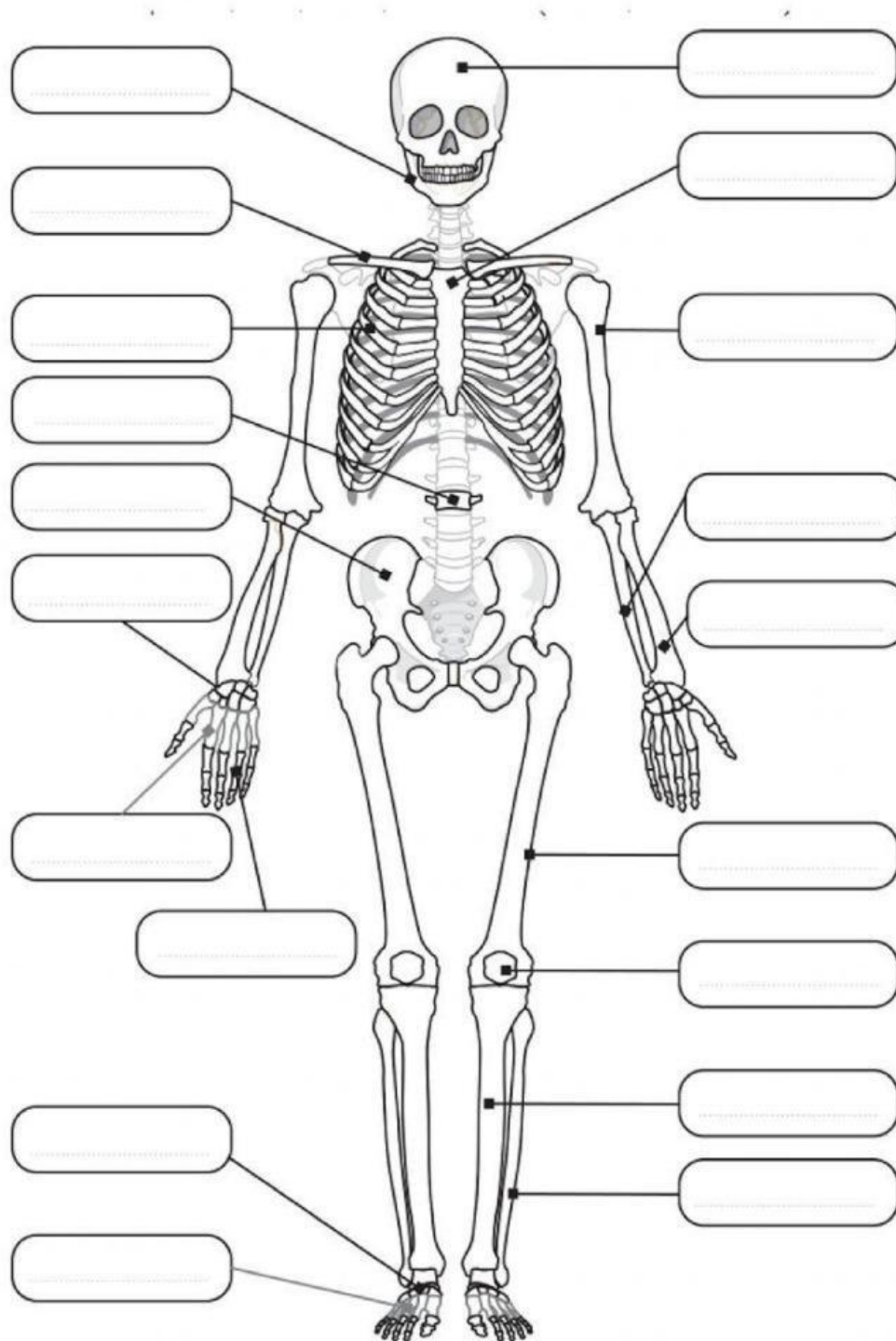

CLAVICLE
SKULL
TIBIA
UMERUS

PELVIC GIRDLE
FEMUR
RADIUS
ULNA

FIBULA
RIBS
VERTEBRAL COLUMN

