Label the diagram by drag and drop



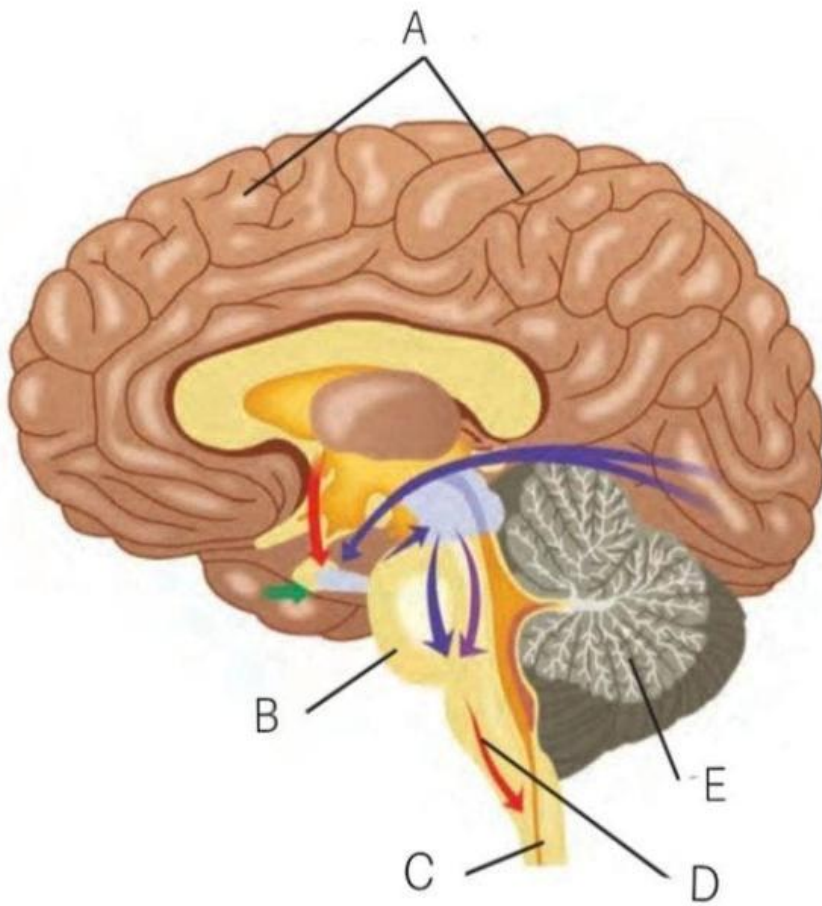

Convolutions of the Cerebrum

Pons

Medulla Oblongata

Spinal Cord

Cerebellum