Central Nervous System



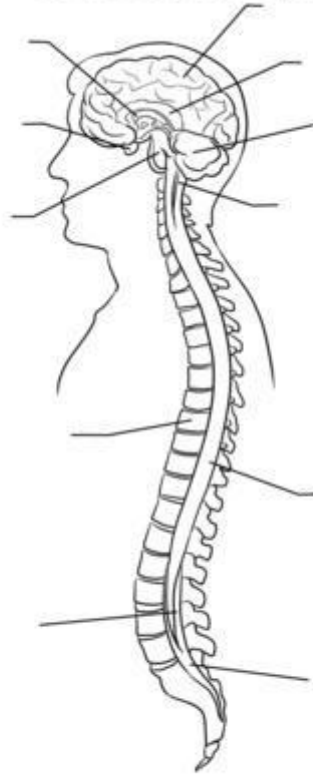

Word Bank

Body of Fornix Cerebellum Callosum Pons Varoli
Brain Stem Cerebrum Dura Mater Spinal Cord
Cauda Equina Pineal Gland Vertebral Column

LIVEWORKSHEETS