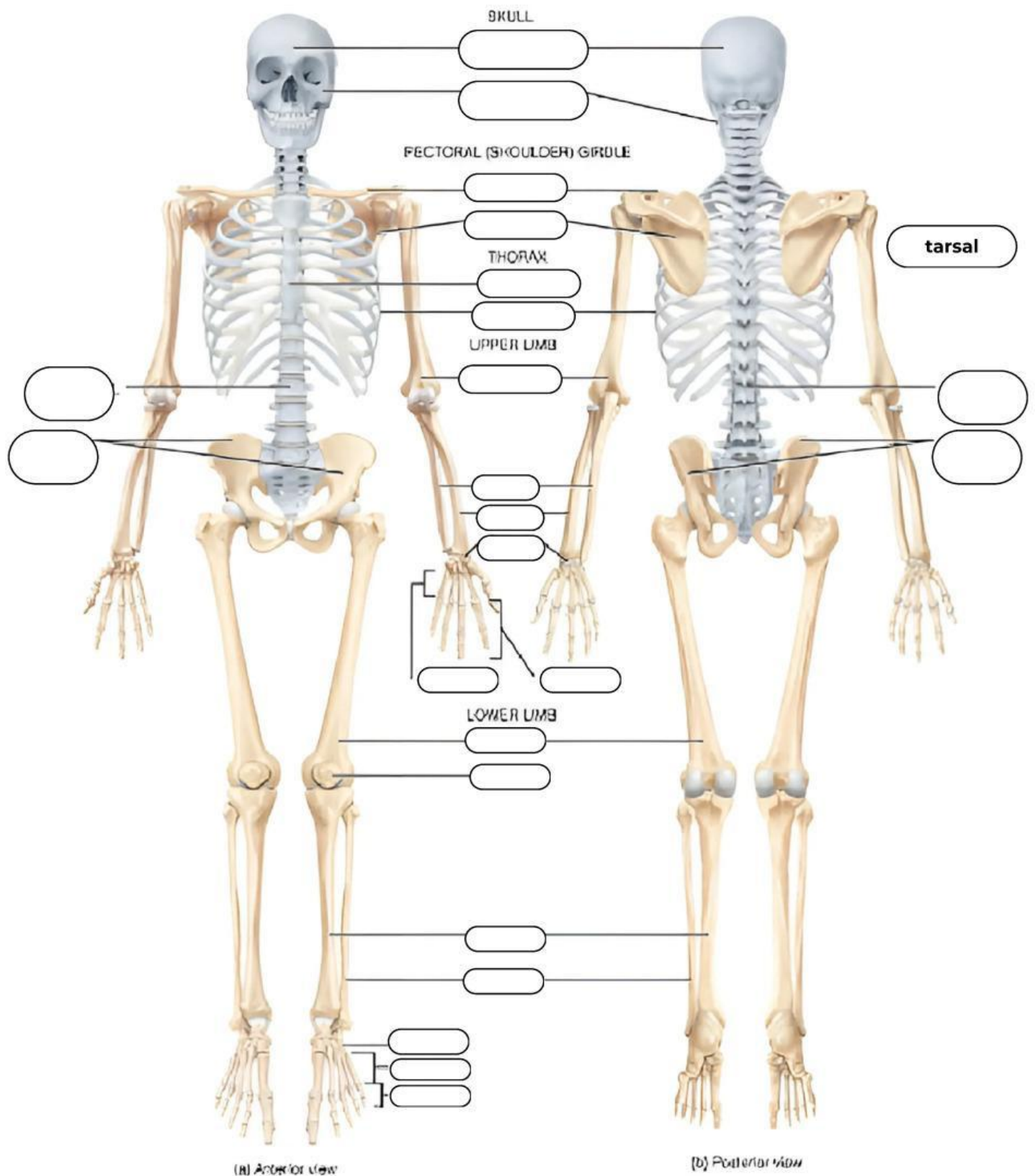




- | | | | | | | |
|------------|---------|------------|-----------|-----------|-----------|---------|
| ulna | costae | metatarsal | pelvis | phalanges | karpal | femur |
| metakarpal | sternum | fasial | humerus | tibia | vertebrae | patella |
| skapula | radius | pelvis | phalanges | fibula | vertebrae | kranial |
| klavikula | | | | | | |

sphenoid

ethmoid

maxilla

mandibula

nasal

temporal

parietal

frontal

zigomatik

oksipital

lakrimal

Lateral view

