Anatomía del Sistema Digestivo Humano



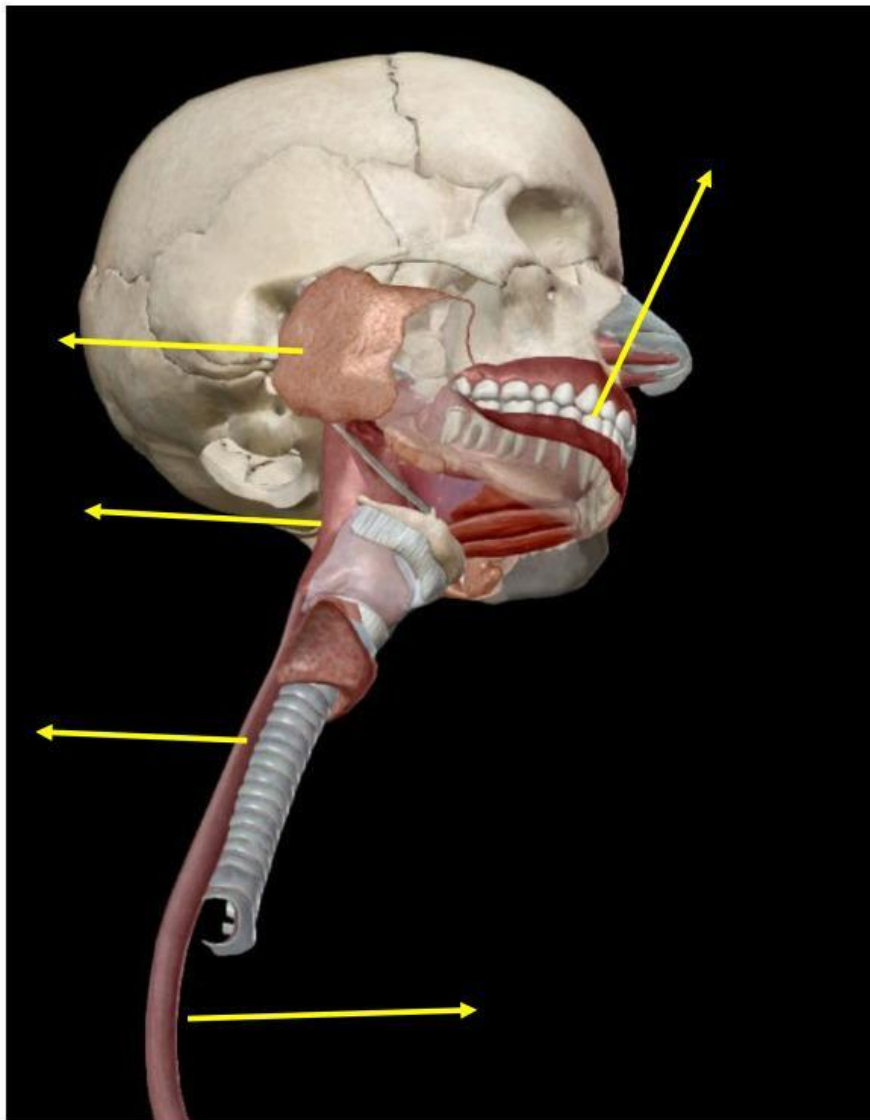

Esófago	Traque	Laringe	Glándula salival	Dentadura
---------	--------	---------	------------------	-----------



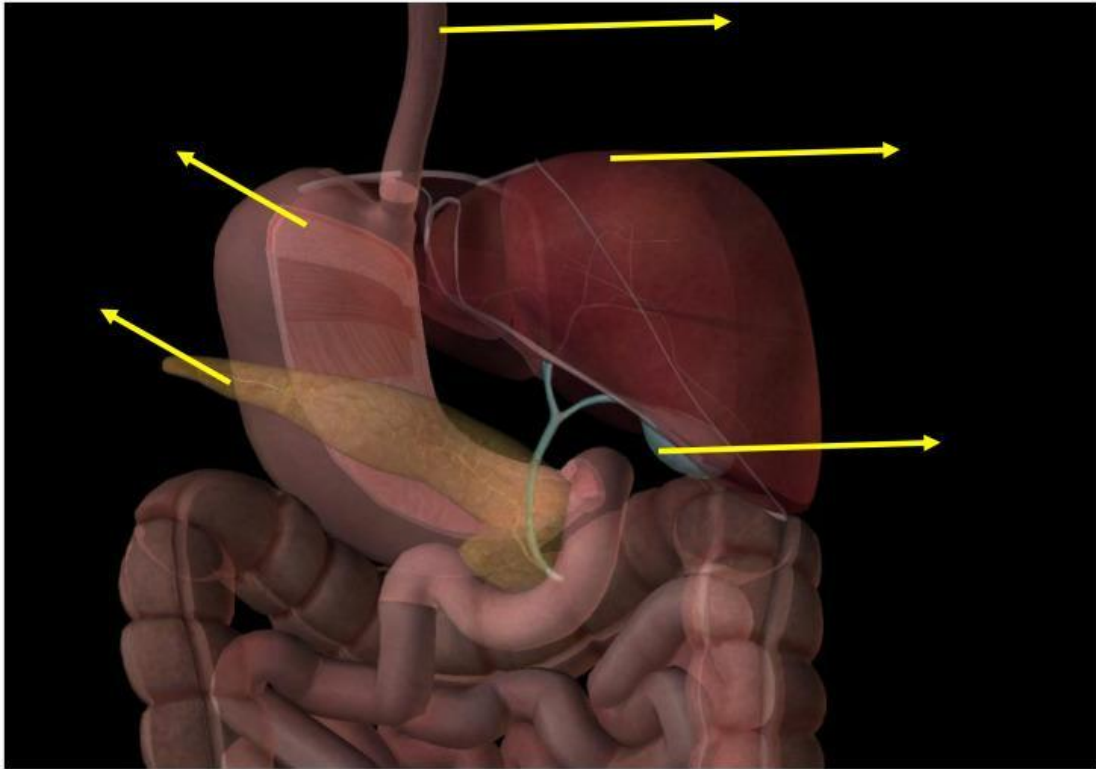

Hígado	Estómago	Páncreas	Esófago	Vesícula biliar
--------	----------	----------	---------	-----------------



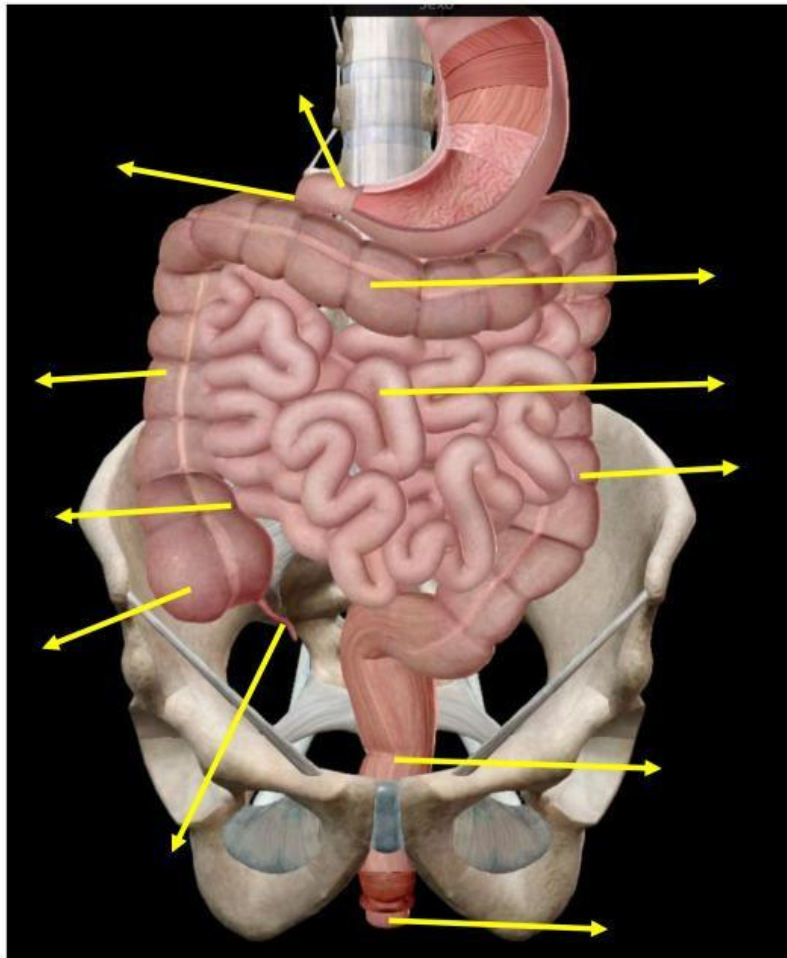

Intestino delgado	Ciego	Recto	Colon ascendente	Válvula pilórica
Apéndice	Duodeno	Colon transverso	Ano	Colon descendente
Válvula ileocecal				



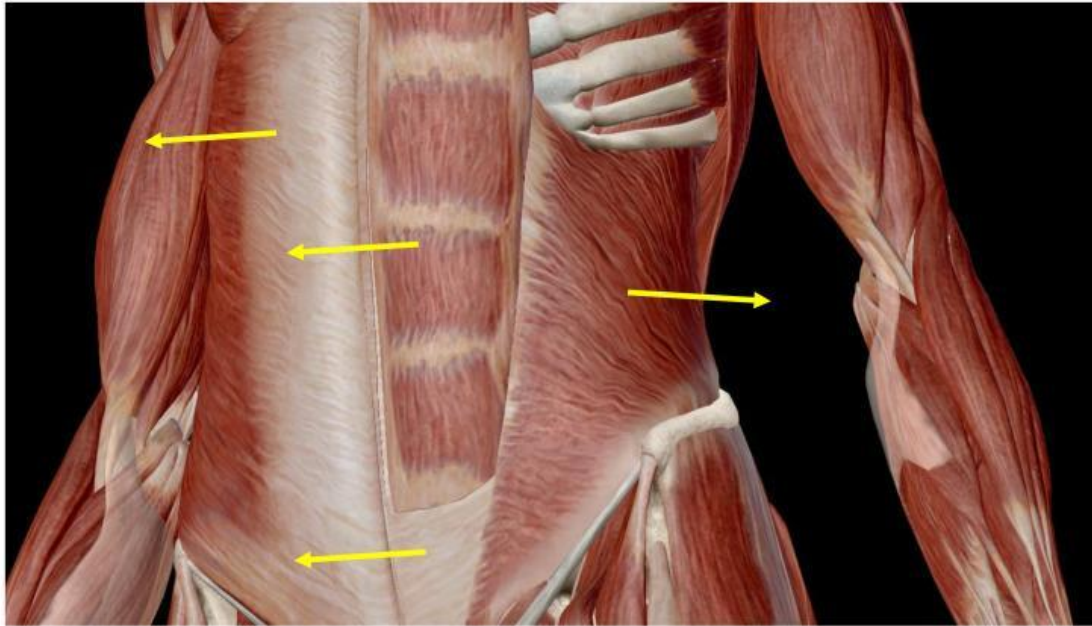

Oblicuo externo derecho	Recto del abdomen	Oblicuo interno	Transverso del abdomen	Peritoneo
Epiplón	Diafragma			

