Human Arm Anatomy



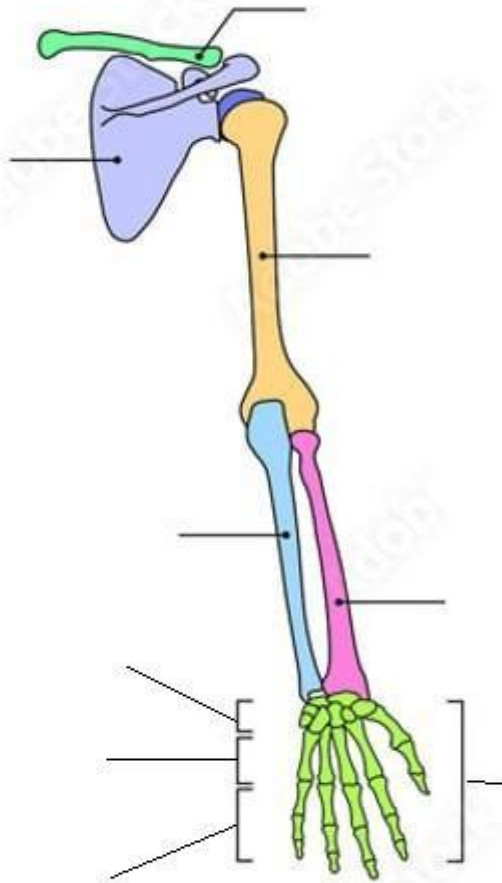

Human Leg Bones Anatomy



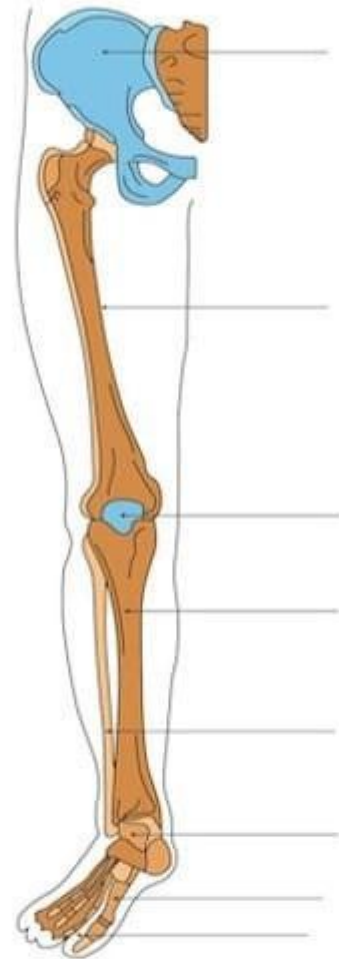

Clavicle, Scapula, Humerus, Ulna, Radius, Carpals, Metacarpals, Phalanges, Qo'l, Ilium, Femur, Patella, Tibia, Fibula, Tarsal, Metatarsal,