



INSTITUTO DE AUXILIARES PROFESIONALES

TÉCNICO RADIOLOGO

ACTIVIDAD DE REPASO

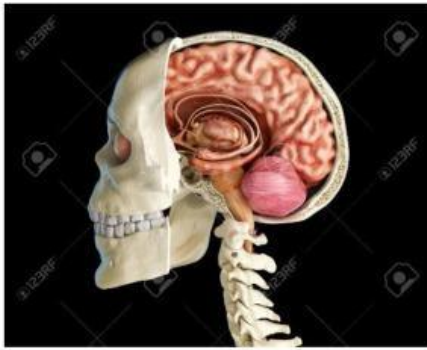

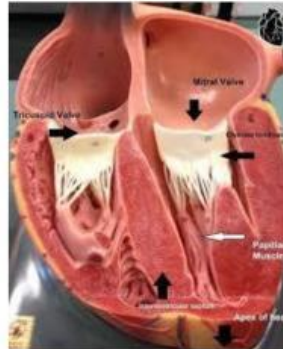

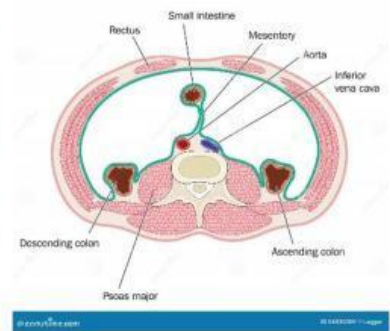

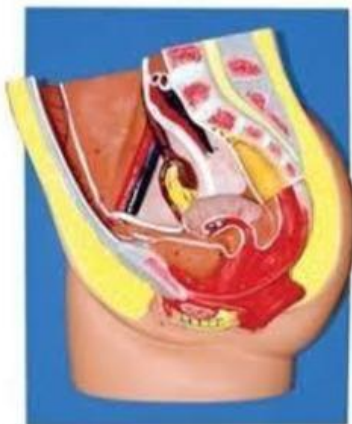

Fig. 20.7 Articulaciones talocrural y subtalar: corte sagital.
Friedman, Linda Nordal.

