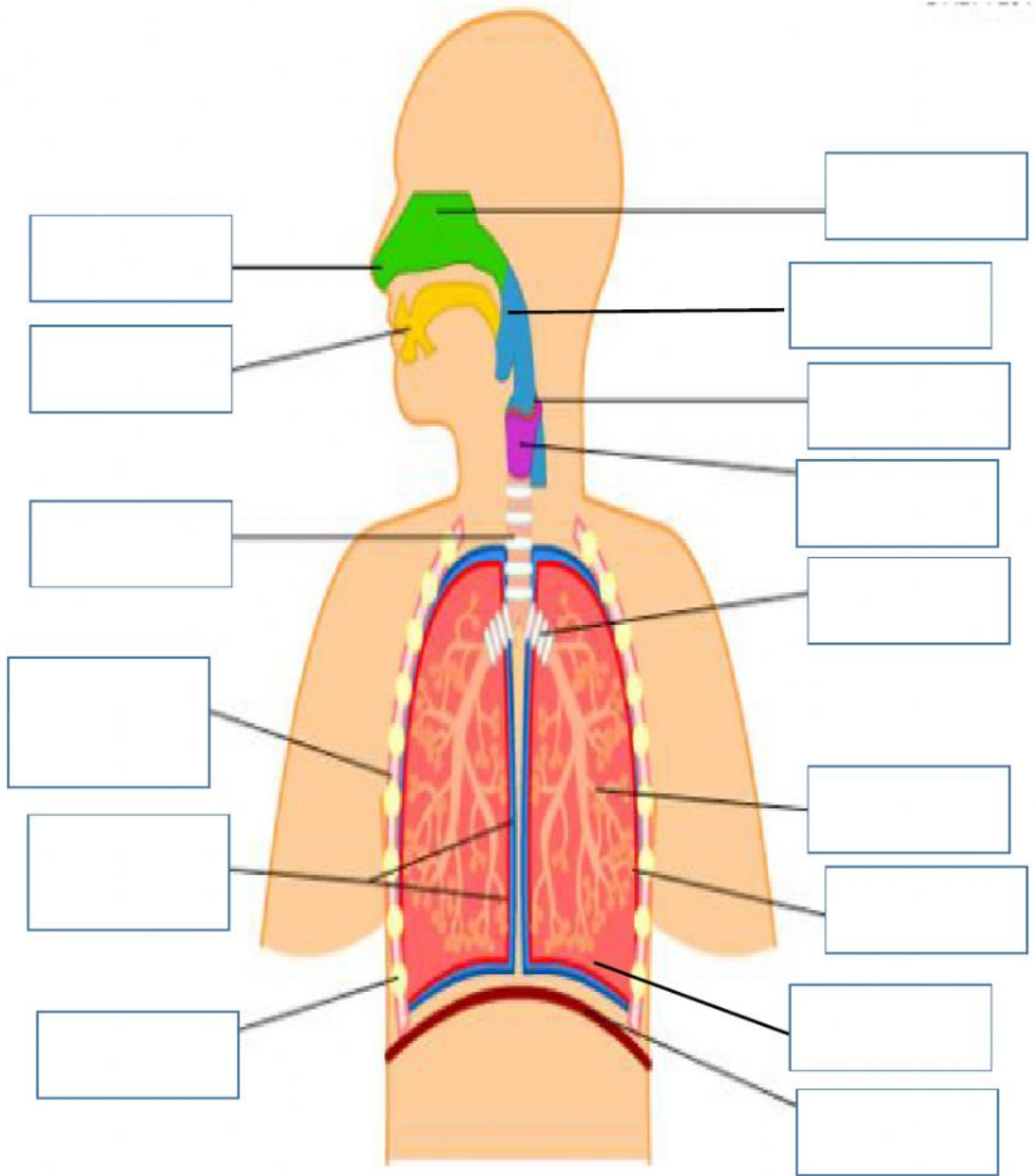




Pharynx	Ribcage	Intercostal muscle	Bronchiole	Diaphragm
Bronchus	Right lung	Epiglottis	Larynx	Left lung
Nasal cavity	Trachea	Nostril	Mouth	Alveolus