HUMAN SKELETON DIAGRAM

2pts ea



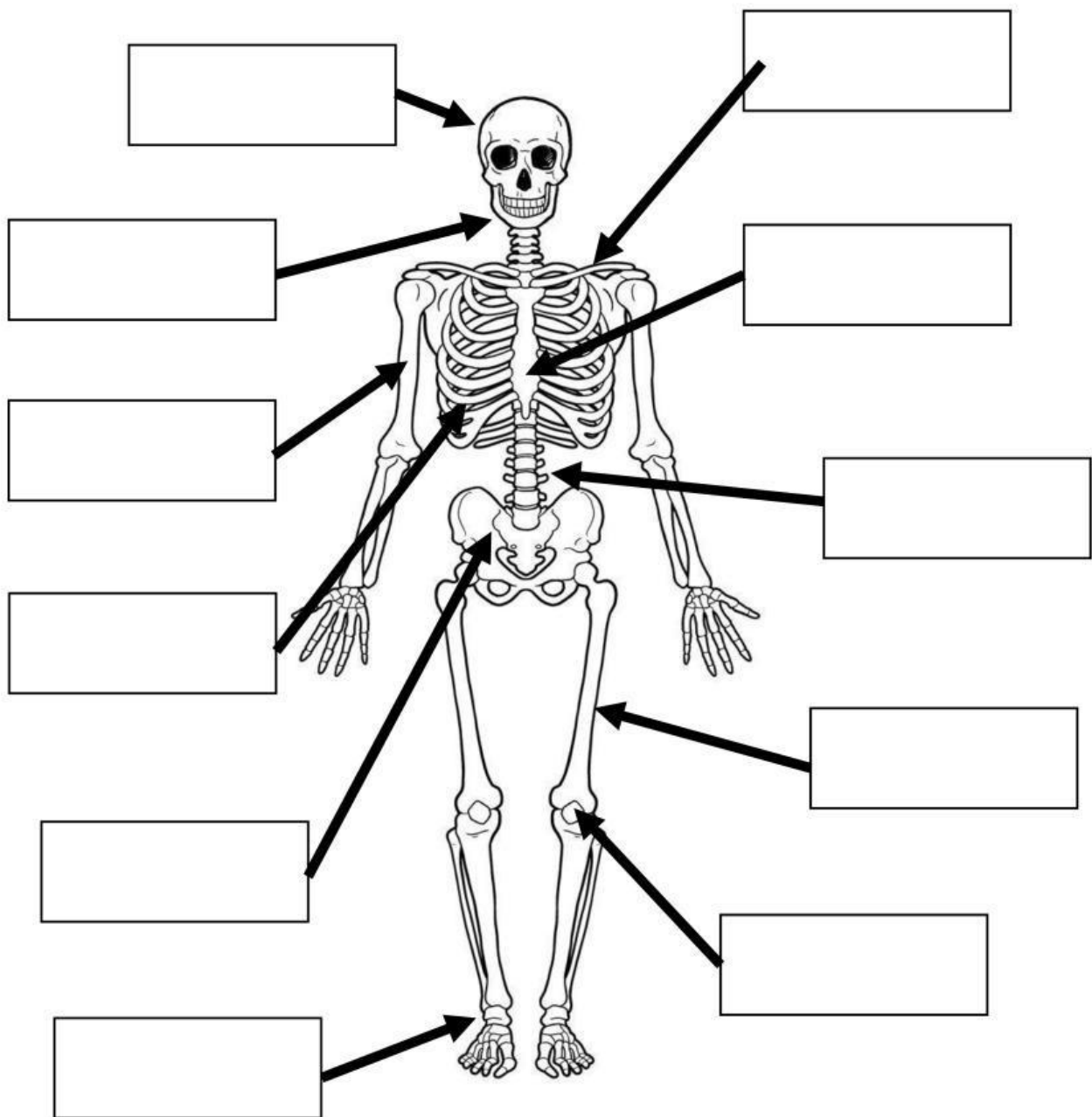

Cranium

Ribs

Sternum

Mandible

Patella

Spine

Femur

Pelvis

Clavicle

Ankle

Humerus