NAME :

## SKELETAL SYSTEM



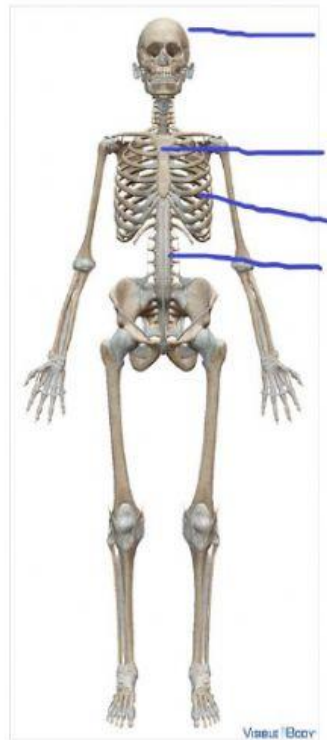

VERTEBRAL COLUMN

SKULL

STERNUM

RIBS

THIS IS THE (AXIAL / APPENDICULAR ) SYSTEM



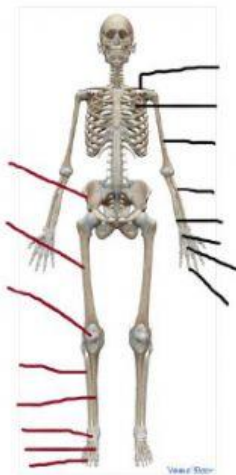

This is the (axial / appendicular ) system .