# Lower Leg and Foot



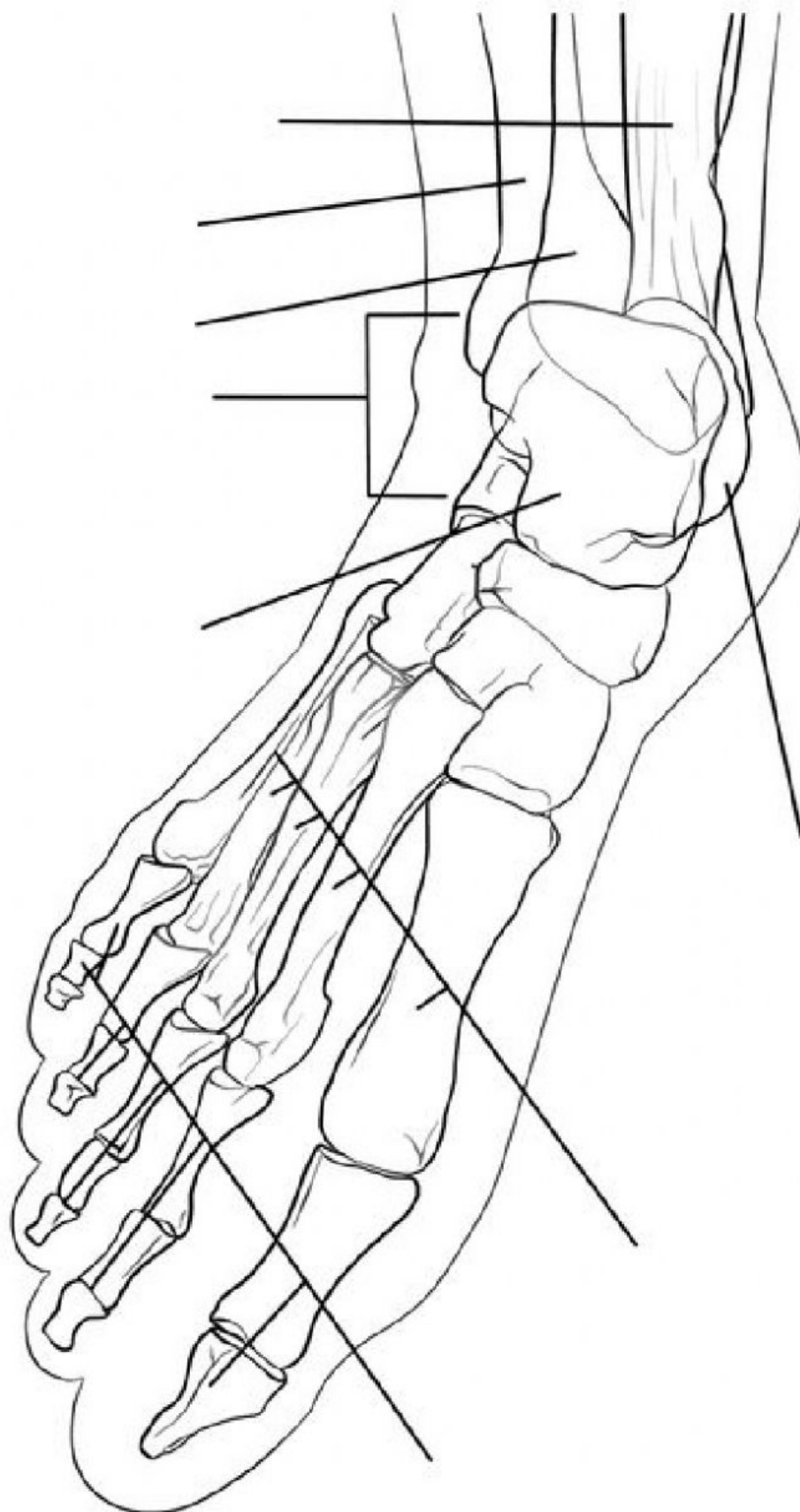

## Word Bank

Tibia  
Talus  
Phalanges

Metatarsals  
Fibula  
Calcaneus

Ankle joint  
Achilles tendon