

The Skeletal System

Tarsals -
foot bones

Patella -
Kneecap

Mandible

Clavicle

Sternum



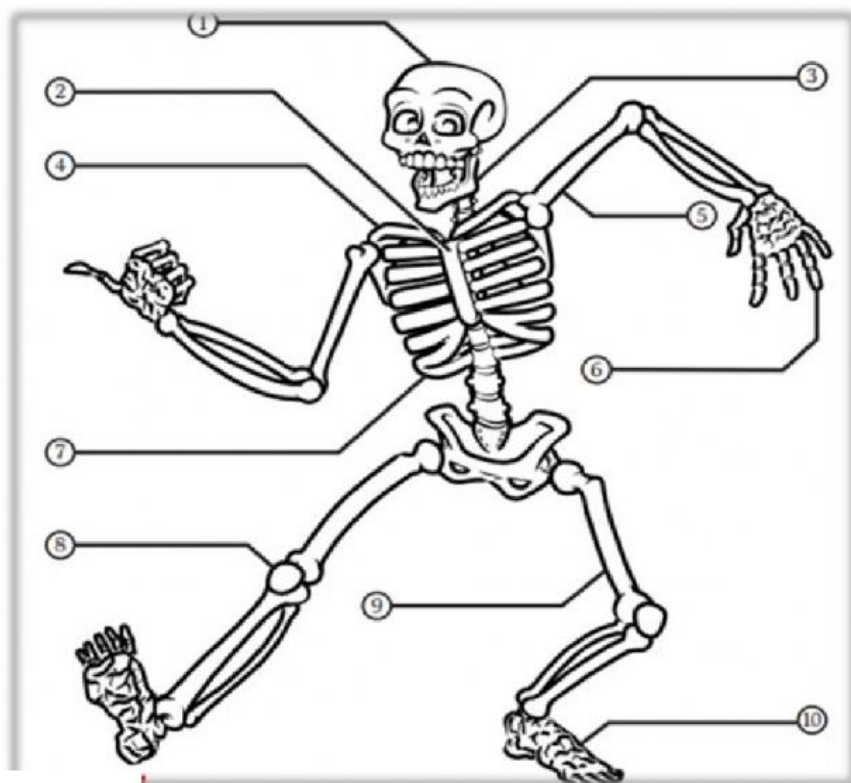

Ribs

Skull

Phalanges -
hand bones

Humerus

Femur