## O APARATO LOCOMOTOR



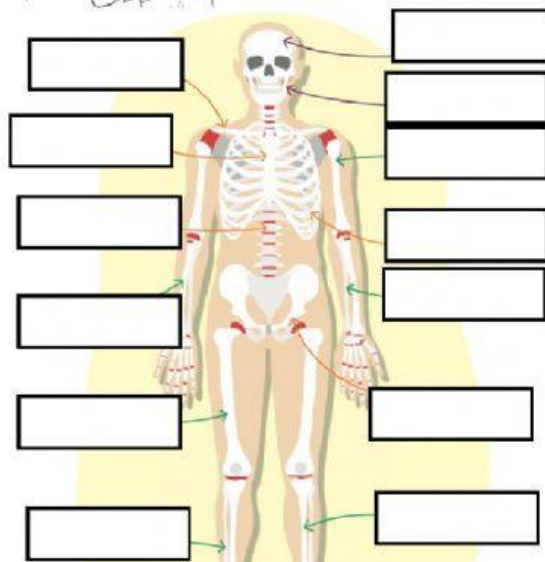

O ESQUELETO

|           |        |                   |       |
|-----------|--------|-------------------|-------|
| pelve     | crânio | columna vertebral |       |
| costelas  | peroné | esterno           |       |
| úmero     | fêmur  | clavícula         | tíbia |
| mandíbula | radio  | cúbito            |       |



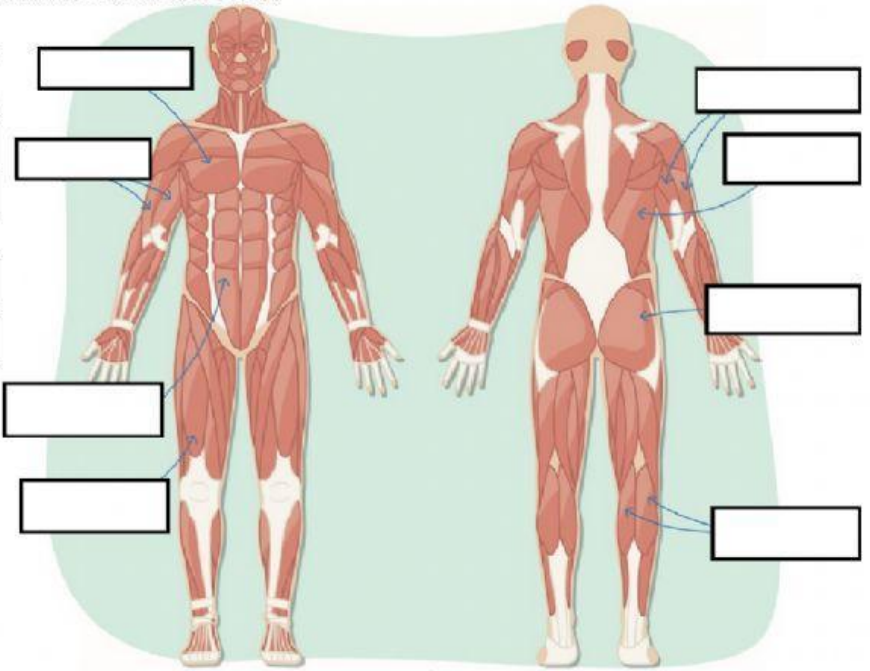

OS MÚSCULOS

|            |          |            |
|------------|----------|------------|
| pectoral   | tríceps  | glúteo     |
| bíceps     | dorsal   | abdominais |
| cuadriceps | xemelgos |            |

