Parts of the ear



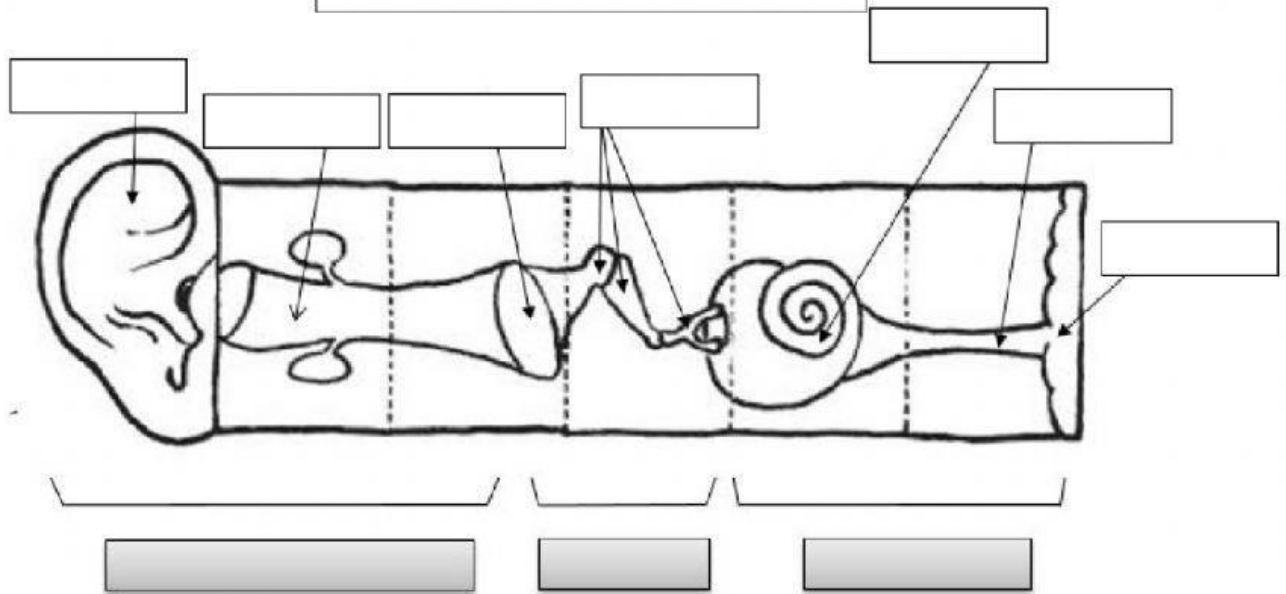

middle ear ossicles eardrum auditory nerve pinna
auditory canal inner ear brain cochlea outer ear