

THE MUSCULOSKELETAL SYSTEM

Ribs

Pelvis

Fibula

Cranium

Tibia

Radius

Sternum

Patella

Humerus

Clavicle

Ulna

Femur



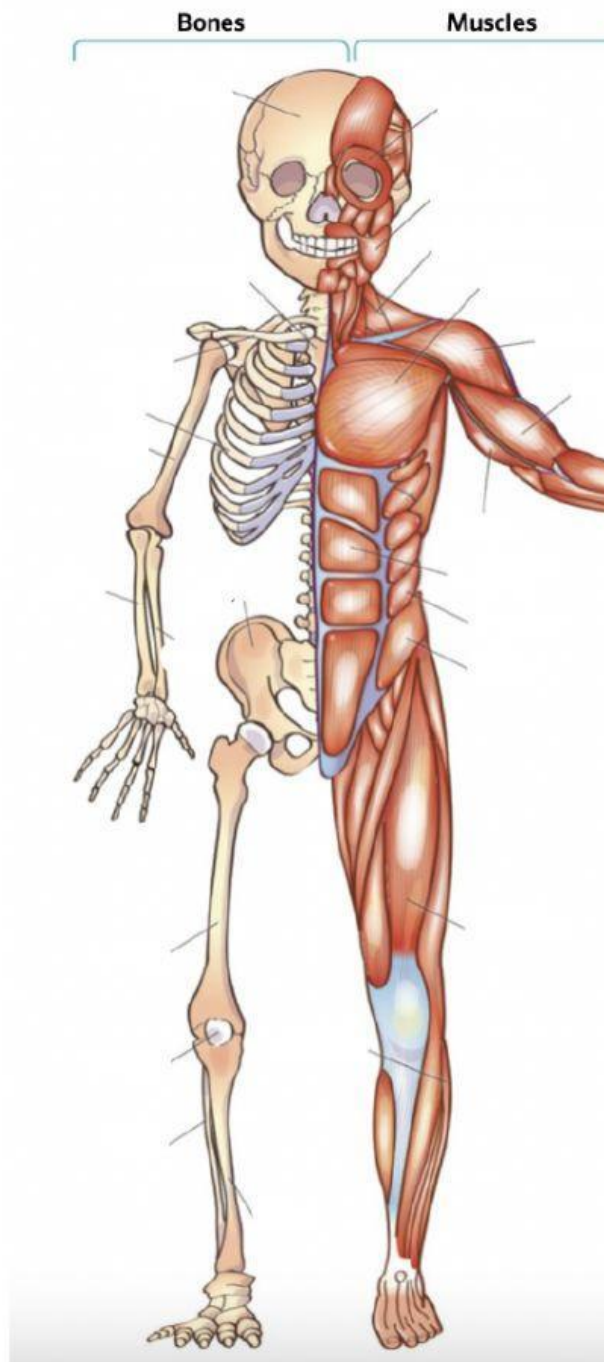

Quadriceps

Biceps

Calf muscle

Obliques

Deltoid

Pectorals

Jaw muscle

Serratus

Orbicular

Abdominals

Triceps

Sternocleidomastoid