

LOOK AT
THESE
X-RAY
SAMPLES



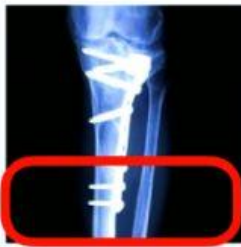

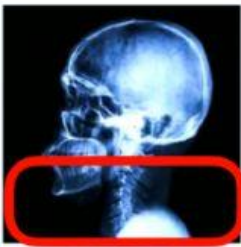

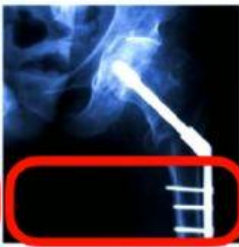

SKULL

BRAIN

RIB CAGE-
LUNGS-CLAVICLE

BACKBONE-
PELVIS-FEMURS

TIBIA-FIBULA-
PATELLA

RIBS-HUMERUS-
CLAVICLE

CARPALS-METACARPALS-
PHALANXES

TIBIA-FIBULA-
PATELLA-FEMUR

TARSALS-METATARSALS-
PHALANXES

CLAVICLE
FRACTURE

PELVIS-FEMUR

PELVIS-BACKBONE-
RIB CAGE

SKULL-RIB CAGE-
HUMERUS-BACKBONE

FIND THE
CORRECT
WORD-
BOX

DRAG &
DROP TO
THE
CORRECT X-
RAY SAMPLE



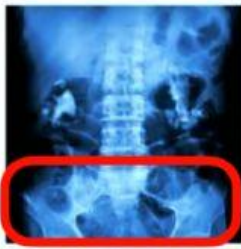

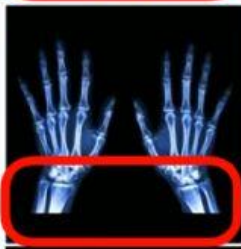

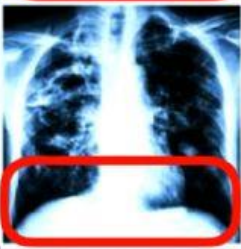

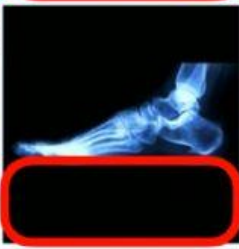

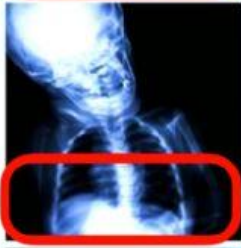

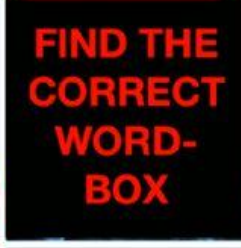

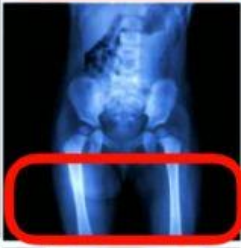

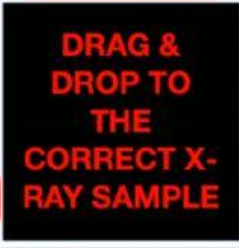

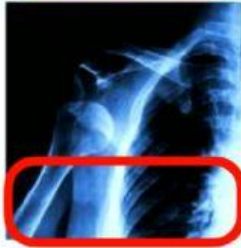

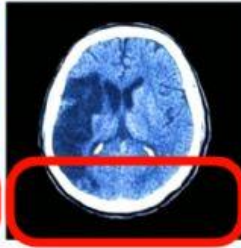

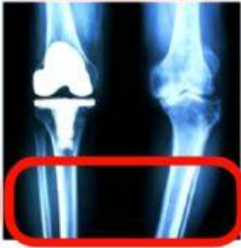

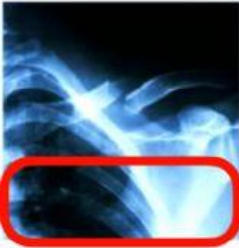

LIVEWORKSHEETS