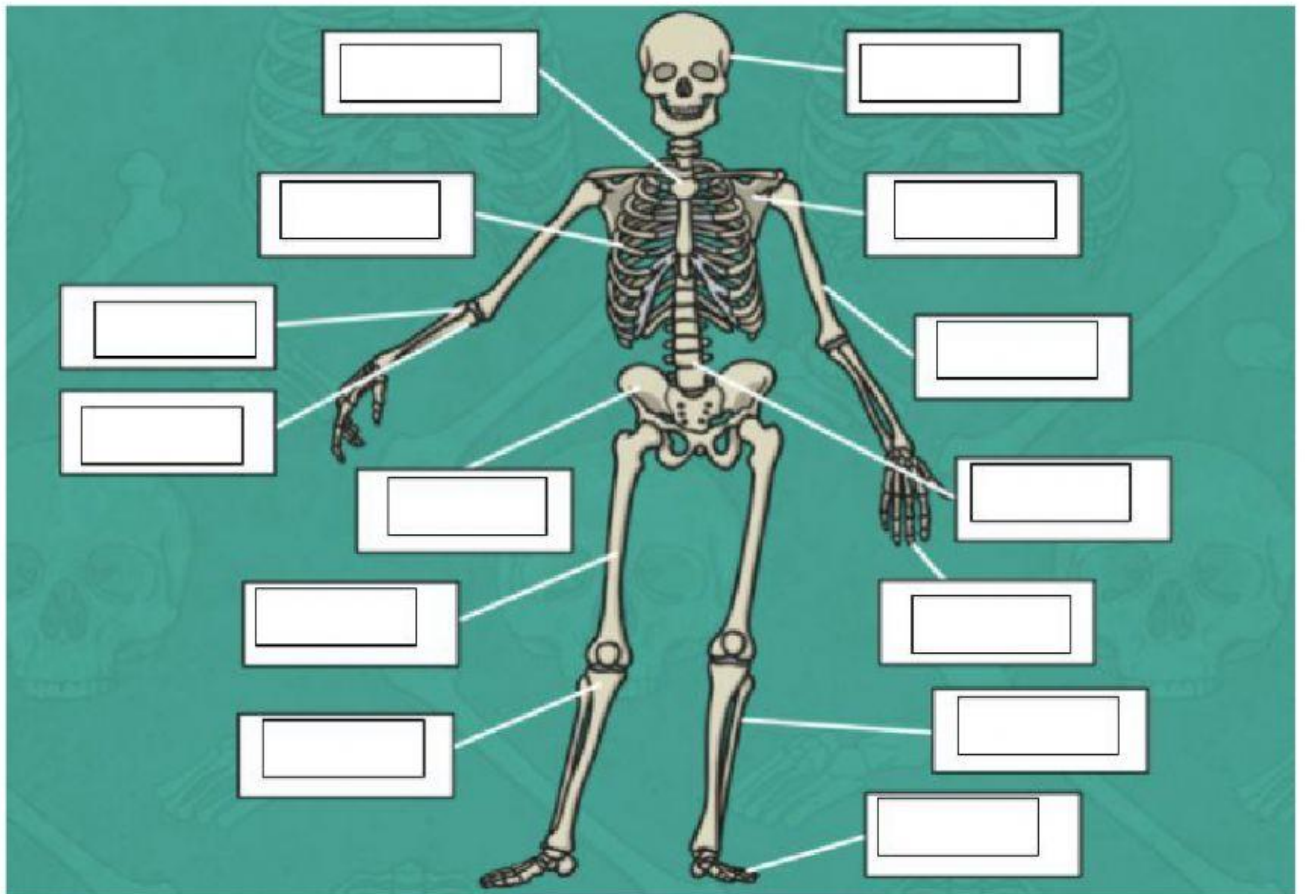




|         |        |         |         |       |       |          |
|---------|--------|---------|---------|-------|-------|----------|
| fibula  | ulna   | scapula | sternum | tibia | hands | Rib cage |
| humerus | pelvis | skull   | radius  | feet  | spine | femur    |