Labelling the Skeleton



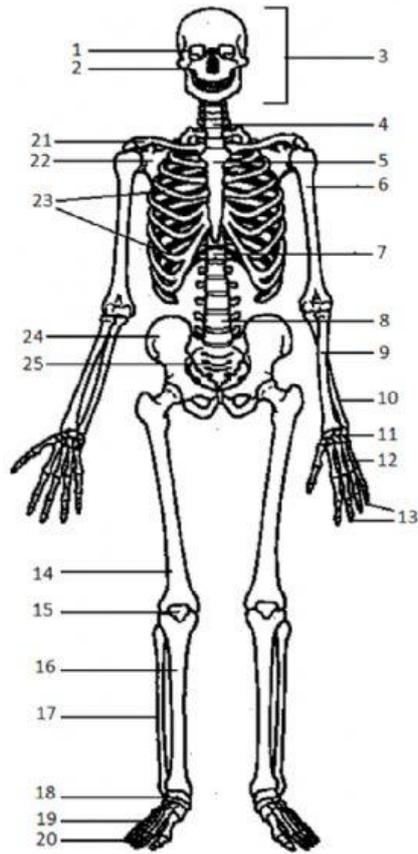

carpals (wrist)
cervical vertebra
clavicle
cranium
femur
fibula
humerus
lumbar vertebra
mandible (jawbone)
metacarpals (hand)
metatarsals (foot)
orbit (eye socket)
patella (kneecap)
phalanges (toes)
phalanges
pelvis
radius
ribcage
sacrum
scapula
sternum (chest plate)
tarsals (ankle)
thoracic vertebra
tibia
ulna

